การเปรียบเทียบความชุกและตำแหน่งของเส้นเลือดอัลวีโอลาร์แอนทรัลระหว่างขากรรไกรบนที่มีฟัน และไม่มีฟันในกลุ่มผู้ป่วยชาวไทยโดยใช้ภาพถ่ายรังสีคอมพิวเตอร์ชนิดโคนบีม

นายซี หม่อง ซาน อ่อง



CHULALONGKORN UNIVERSITY

ับทคัดย่อและแฟ้มข้อมูลฉบับเต็มของวิทยานิพนธ์ตั้งแต่ปีการศึกษา 2554 ที่ให้บริการในคลังปัญญาจุฬาฯ (CUIR)

เป็นแฟ้มข้อมูลของนิสิตเจ้าของวิทยานิพนธ์ ที่ส่งผ่านทางบัณฑิตวิทยาลัย

The abstract and full text of ที่เยงนิพนธ์นี้เป็นส่วนหนึ่งของออรศึกษาที่สุขสบุริณญบิลิทยาสถุศตระแหวนัณฑิหะpository (CUIR)

are the thesis สินขาวิชาศัลยศาสตร์ช่องปากและแม็กซิลโลเฟเซียล ภาควิชาศัลยศาสตร์

คณะทันตแพทยศาสตร์ จุฬาลงกรณ์มหาวิทยาลัย

ปีการศึกษา 2558

ลิขสิทธิ์ของจุฬาลงกรณ์มหาวิทยาลัย

## COMPARISON OF THE PREVALENCE AND POSITION OF ALVEOLAR ANTRAL ARTERY BETWEEN EDENTULOUS AND NON-EDENTULOUS MAXILLAE IN A GROUP OF THAI POPULATION BY CONE BEAM COMPUTED TOMOGRAPHY

Mr. C. Mung San Aung



A Thesis Submitted in Partial Fulfillment of the Requirements for the Degree of Master of Science Program in Oral and Maxillofacial Surgery Department of Oral and Maxillofacial Surgery Faculty of Dentistry Chulalongkorn University Academic Year 2015 Copyright of Chulalongkorn University

Thesis Title	CON	IPARISON OF	THE PREVA	LENCE ANI	D POSITION
	OF	ALVEOLAR	ANTRAL	ARTERY	BETWEEN
	EDEI	NTULOUS AN	d non-ede	ENTULOUS	MAXILLAE
	IN A	GROUP OF TH	HAI POPUL	ATION BY C	CONE BEAM
	CON	IPUTED TOM	DGRAPHY		
Ву	Mr.	C. Mung San A	Aung		
Field of Study	Oral	and Maxillof	acial Surgei	ry	
Thesis Advisor	Asso	ociate Professo	or Atiphan	Pimkhaokh	nam, D.D.S.,
	Ph.C	).			
Thesis Co-Advisor	Asso	ociate Profess	or Soontra	a Panmeki	ate, D.D.S.,
	M.D.	.Sc., Odont.Dr			

Accepted by the Faculty of Dentistry, Chulalongkorn University in Partial Fulfillment of the Requirements for the Master's Degree

\_\_\_\_\_Dean of the Faculty of Dentistry

(Assistant Professor Suchit Poolthong, D.D.S., Ph.D.)

ขูพ เถงแรนผพทารทอาดอ

**CHULALONGKORN UNIVERSITY** 

THESIS COMMITTEE



จุฬาลงกรณ์มหาวิทยาลัย Chulalongkorn University ซี หม่อง ซาน อ่อง : การเปรียบเทียบความชุกและตำแหน่งของเส้นเลือดอัลวิโอลาร์แอนทรัลระหว่างขากรรไกร บนที่มีฟันและไม่มีฟันในกลุ่มผู้ป่วยชาวไทยโดยใช้ภาพถ่ายรังสีคอมพิวเตอร์ชนิดโคนบีม (COMPARISON OF THE PREVALENCE AND POSITION OF ALVEOLAR ANTRAL ARTERY BETWEEN EDENTULOUS AND NON-EDENTULOUS MAXILLAE IN A GROUP OF THAI POPULATION BY CONE BEAM COMPUTED TOMOGRAPHY) อ.ที่ปรึกษาวิทยานิพนธ์หลัก: รศ. ทพ. ดร.อาทิพันธุ์ พิมพ์ขาวขำ, อ.ที่ปรึกษาวิทยานิพนธ์ร่วม: รศ. ทพ. ดร.สุนทรา พันธ์มีเกียรติ, 104 หน้า.

วัตถุประสงค์ เพื่อเปรียบเทียบความชุก ตำแหน่งและขนาดเส้นผ่านศูนย์กลางของเส้นเลือดอัลวิโอล่าแอนทรัลที่ ตำแหน่งฟันหลังบนทั้งสี่ชี่ระหว่างขากรรไกรบนที่มีฟันและขากรรไกรบนที่ไม่มีฟัน

วัสดุและวิธีการศึกษา ภาพรังสีโคนบีมคอมพิวเตอร์ขากรราไกรบนจำนวน 184 ภาพ (ตำแหน่งฟันหลังบน 671 ซึ่) นำมาใช้ในการศึกษา โดยศึกษาความชุก ตำแหน่ง (วัดระยะจากเส้นเลือดอัลวีโอล่าแอนทรัลไปยังสันกระดูกและระยะจาก เส้นเลือดอัลวีโอล่าแอนทรัลไปยังพื้นไซนัสขากรรไกรบน) และศึกษาขนาดเส้นผ่านศูนย์กลางของเส้นเลือดอัลวีโอล่าแอนทรัล จากภาพรังสีตัดขวางบริเวณทั้งสี่ตำแหน่งซี่ฟันหลังบน

ผลการศึกษา ความชุกของเส้นเลือดอัลวีโอล่าแอนทรัลที่ตำแหน่งฟันกรามน้อยซี่แรก ฟันกรามน้อยซี่สอง ฟัน กรามซี่แรก และฟันกรามซี่ที่สอง เท่ากับร้อยละ 17.7, 33.3, 30.2 และ 39.0 ตามลำดับ เมื่อเปรียบเทียบความชุกของเส้น เลือดอัลวีโอล่าแอนทรัลระหว่างขากรรไกรบนที่มีฟัน (ร้อยละ 59.3) และขากรรไกรบนที่ไม่มีฟัน (ร้อยละ 59.3) พบว่าไม่มี ้ความแตกต่างทางสถิติ (P=0.213, เพียร์สันไคสแควร์) ระยะเฉลี่ยจากเส้นเลือดอัลวีโอล่าแอนทรัลไปยังสันกระดูกที่ตำแหน่ง ฟันกรามน้อยซี่แรก ฟันกรามน้อยซี่สอง ฟันกรามซี่แรก และฟันกรามซี่ที่สอง เท่ากับ 24.62 ± 3.55 มม, 20.35 ± 4.74 มม, 15.82 ± 4.09 มม and 15.93 ± 3.57 มม. เมื่อเปรียบเทียบระยะเฉลี่ยจากเส้นเลือดอัลวีโอล่าแอนทรัลไปยังสันกระดูก ระหว่างขากรรไกรบนที่มีฟัน (18.32 ± 5.06 มม) และขากรรไกรบนที่ไม่มีฟัน (17.25 ± 4.94 มม) พบว่าไม่มีความแตกต่าง ทางสถิติ (P=0.236, อินดิเพ็นเด้นท์ทีเทส) ระยะเฉลี่ยจากเส้นเลือดอัลวีโอล่าแอนทรัลไปยังพื้นไซนัสขากรรไกรบนที่ตำแหน่ง ฟันกรามน้อยซี่แรก ฟันกรามน้อยซี่สอง ฟันกรามซี่แรก และฟันกรามซี่ที่สอง เท่ากับ 11.08 ± 4.49 mm, 8.01 ± 4.01 mm, 8.22 ± 4.43 mm, 7.39 ± 3.42 mm มม. เมื่อเปรียบเทียบระยะเฉลี่ยจากเส้นเลือดอัลวีโอล่าแอนทรัลไปยังสันกระดูก ระหว่างขากรรไกรบนที่มีฟัน (8.00 ± 4.05มม) และขากรรไกรบนที่ไม่มีฟัน (9.02 ± 4.32 มม) พบว่าไม่มีความแตกต่างทาง สถิติ (P=0.163, อินดิเพ็นเด้นท์ทีเทส) ค่าเฉลี่ยของเส้นผ่านศูนย์กลางของเส้นเลือดอัลวีโอล่าแอนทรัลที่ตำแหน่งฟันกรามน้อย ซี่แรก ฟันกรามน้อยซี่สอง ฟันกรามซี่แรก และฟันกรามซี่ที่สอง เท่ากับ 1.15 ± 0.51 มม, 1.07 ± 0.36 มม, 1.27 ± 0.41 ้มม และ 1.11 ± 0.40 มม ตามลำดับ เมื่อเปรียบเทียบค่าเฉลี่ยของเส้นผ่านศูนย์กลางของเส้นเลือดอัลวีโอล่าแอนทรัลของ ้กระดูกระหว่างขากรรไกรบนที่มีฟัน (1.14 ± 0.42 มม) และขากรรไกรบนที่ไม่มีฟัน (1.15 ± 0.37 มม) พบว่าไม่มีความ แตกต่างทางสถิติ (P=0.969, อินดิเพ็นเด้นท์ทีเทส)

สรุป การศึกษานี้ไม่พบความแตกต่างอย่างมีนัยสำคัญทั้งความชุก ตำแหน่ง (วัดระยะจากเส้นเลือดอัลวีโอล่าแอ นทรัลไปยังสันกระดูกและระยะจากเส้นเลือดอัลวีโอล่าแอนทรัลไปยังพื้นไซนัสขากรรไกรบน) และศึกษาขนาดเส้นผ่าน ศูนย์กลางของเส้นเลือดอัลวีโอล่าแอนทรัลทั้งสี่ตำแหน่งซี่ฟันหลังบนระหว่างขากรรไกรบนที่มีฟันและขากรรไกรบนที่ไม่มีฟัน

ภาควิชา	ศัลยศาสตร์	ลายมือชื่อนิสิต
สาขาวิชา	ศัลยศาสตร์ช่องปากและแม็กซิลโลเฟเชียล	ลายมือชื่อ อ.ที่ปรึกษาหลัก
ปีการศึกษา	2558	ลายมือชื่อ อ.ที่ปรึกษาร่วม

#### # # 5675833832 : MAJOR ORAL AND MAXILLOFACIAL SURGERY

KEYWORDS: ALVEOLAR ANTRAL ARTERY / DENTATE MAXILLA / EDENTULOUS MAXILLA / MAXILLARY SINUS / CONE BEAM COMPUTED TOMOGRAPHY

C. MUNG SAN AUNG: COMPARISON OF THE PREVALENCE AND POSITION OF ALVEOLAR ANTRAL ARTERY BETWEEN EDENTULOUS AND NON-EDENTULOUS MAXILLAE IN A GROUP OF THAI POPULATION BY CONE BEAM COMPUTED TOMOGRAPHY. ADVISOR: ASSOC. PROF. ATIPHAN PIMKHAOKHAM, D.D.S., Ph.D., CO-ADVISOR: ASSOC. PROF. SOONTRA PANMEKIATE, D.D.S., M.D.Sc., Odont.Dr., 104 pp.

Objectives: Comparison of the prevalence, location and diameter of alveolar antral artery of four posterior maxillary teeth areas between dentate and edentulous maxilla.

Materials and methods: 184 maxillary sinuses (671 posterior maxillary teeth areas) cone beam computed tomographic images were retrospectively selected. The prevalence, location (artery to alveolar crest and artery to maxillary sinus floor) and diameter of alveolar antral artery were investigated in coronal view at four posterior maxillary teeth areas.

Results: Prevalence of alveolar antral artery canal at first premolar, second premolar, first molar and second molar areas was 17.7%, 33.3%, 30.2% and 39.0% respectively. Comparison of the prevalence of alveolar antral artery between dentate (59.3%) and edentulous (61.3%) was not statistically significant difference.(P=0.213, Pearson chi-square test) Mean distance of alveolar antral artery from alveolar crest was 24.62  $\pm$  3.55 mm, 20.35  $\pm$  4.74 mm, 15.82  $\pm$  4.09 mm and 15.93  $\pm$  3.57 mm at first premolar, second premolar, first molar and second molar appropriately. Comparison of distance of alveolar antral artery from alveolar antral artery from alveolar crest between dentate (18.32  $\pm$  5.06 mm) and edentulous (17.25  $\pm$  4.94 mm) is not significant difference. (P=0.236, Independent t test) Mean distance of alveolar antral artery from maxillary sinus floor was 11.08  $\pm$  4.49 mm, 8.01  $\pm$  4.01 mm, 8.22  $\pm$  4.43 mm, 7.39  $\pm$  3.42 mm at first premolar, second premolar, first molar and second molar appropriately. Comparison of distance of alveolar antral artery from maxillary sinus floor between dentate (8.00  $\pm$  4.05 mm) and edentulous (9.02  $\pm$  4.32 mm) is not significant difference. (P=0.163, Independent t test) Mean diameter of alveolar antral artery canal was 1.15  $\pm$  0.51 mm, 1.07  $\pm$  0.36 mm, 1.27  $\pm$  0.41 mm and 1.11  $\pm$  0.40 mm at first premolar, second premolar, first molar and second molar respectively. Comparison of diameter of alveolar antral artery between dentate (1.14  $\pm$  0.42 mm) and edentulous (1.15  $\pm$  0.37 mm) is not significant difference. (P=0.9069, Independent t test)

Conclusion: There was no significant difference of the prevalence, location (artery to alveolar crest and artery to maxillary sinus floor) and diameter of alveolar antral artery of four posterior maxillary teeth areas between dentate and edentulous maxilla.

Department:	Oral and Maxillofacial Surgery	Student's Signature
Field of Study:	Oral and Maxillofacial Surgery	Advisor's Signature
,	5,7	5
Academic Year:	2015	Co-Advisor's Signature

#### ACKNOWLEDGEMENTS

I would like to express my deepest gratitude to my advisor, Assoc. Prof. Atiphan Pimkhaokham for not only the opportunity to carry out this research topic but also his encouragement, supervision, guidance, understanding and patience throughout my study period. I consider myself extremely fortunate to be a student of him.

I wish to express my thanks to the members of examination committee; Assoc. Prof. Somchai Sessirisombat, Assoc. Prof. Soontra Panmekiate, Assist. Prof. Sirichai Kiattavorncharoen and Assist. Prof. Keskanya Subbalekha for their great advice on my research.

I also would like to express my sincere appreciation to the Chairman and staffs of department of radiology for providing computed tomographic sample images for my research.

Special thanks to the Chairman, faculty members, nurses and staffs of department of oral and maxillofacial surgery for allowing me to participate in clinical training as well as for their love and care during my time in Bangkok, Thailand.

My appreciation is extended to Chulalongkorn University for ASEAN scholarship award. Without this grant, it is impossible to study here in Chulalongkorn University.

Finally, I would like to express my love and gratitude to my parents, brother and sister for their limitless support and encouragement through the years of my study, which have helped me to overcome all the difficult times.

## CONTENTS

	Pa	age
Tł	HAI ABSTRACTiv	
E١	NGLISH ABSTRACTv	
A	CKNOWLEDGEMENTS	
C	ONTENTS	
LI	ST OF TABLES	
LI	ST OF FIGURES13	
1.	INTRODUCTION	
	1.1 Background and rationale	
	1.2 Research Questions	
	1.3 Research Objectives	
	1.4 Research Hypothesis	
	1.5 Benefits of our study21	
	1.6 Limitation of our study	
	1.7 Conceptual framework	
2.	LITERATURE REVIEWS1	
	2.1 General anatomy of maxillary sinus1	
	2.2 Artery related to maxillary floor elevation	
	2.3 Cone beam computed tomography (CBCT) and maxillary sinus floor elevation	
	2.4 Quality and quantity of the bone in edentulous posterior maxilla11	
	2.5 Surgical technique of maxillary sinus floor elevation	
	2.6 Similar previous studies20	
3.	MATERIAL AND METHODS25	

## Page

	3.1	Research methodology framework	.25
	3.2	Study Design	.26
	3.3	Ethical Consideration	.26
	3.4	Materials	.26
		3.4(a) Subjects	.26
		3.4(b) Inclusion Criteria	.27
		3.4(c) Exclusion Criteria	
		3.4(d) Data sampling method	.28
	3.5	Methods	.29
		3.5(a) Calibration	.29
		3.5(b) Image setting before measurement	.30
		3.5(c) Measurement of alveolar antral artery	
	3.6	Statistical analysis	.38
4.		RESULTS	.39
	4.1	Demographic data	.39
		4.1(a) Maxillary sinuses	.39
		4.1(b) Four posterior maxillary teeth areas	.40
	4.2	Parameters	.41
		4.2(a) Prevalence of alveolar antral artery canal of maxillary sinus	.41
		4.2(b) Prevalence of alveolar antral artery canal of four posterior maxillar teeth areas	
		4.2(c) The distance of alveolar antral artery canal from alveolar crest of	
		four posterior maxillary teeth areas	.44

viii

ix

4.2(d) The distance of alveolar antral artery canal from maxillary sinus floor
of four maxillary teeth areas46
4.2(e) Diameter of alveolar antral artery canal of four posterior maxillary
teeth areas48
4.2(f) Classification of alveolar antral artery canal according to the
position51
4.2(g) Classification of alveolar antral artery canal according to the
diameter
5. DISSCUSSION AND CONCLUSSION
5.1 Discussion
5.1 (a) Prevalence of alveolar antral artery canal of maxillary sinus53
5.1 (b) Prevalence of alveolar antral artery canal of four posterior maxillary
teeth areas
5.1 (c) The distance of alveolar antral artery canal from alveolar crest of
four posterior maxillary teeth areas57
5.1 (d) The distance of alveolar antral artery canal from maxillary sinus
floor of four posterior maxillary teeth areas
5.1 (e) Diameter of alveolar antral artery canal of four posterior maxillary
teeth areas61
5.1 (f) Classification of alveolar antral artery canal according to the
position
5.1 (g) Classification of alveolar antral artery canal according to the
diameter64
5.2 Conclusion
5.3 Further study65

REFERENCES	67
Record of Measurements	73
Statistic Output	75
VITA	



จุฬาลงกรณ์มหาวิทยาลัย Chulalongkorn University

# Page

## LIST OF TABLES

Table 1. Dentate and edentulous maxillary sinuses	39
Table 2. Male and female maxillary sinuses	39
Table 3. Dentate and edentulous posterior maxillary teeth areas	40
Table 4. Male and female posterior maxillary teeth areas	40
Table 5. Prevalence of alveolar antral artery between dentate and edentulous maxilla	41
Table 6. Prevalence of alveolar antral artery between male and female	41
Table 7. Prevalence of alveolar antral canal at four posterior maxillary teeth areas	42
Table 8. Prevalence of alveolar antral artery between dentate and edentulous maxilla	43
Table 9. Prevalence of alveolar antral artery between male and female	44
Table 10. Distance of alveolar antral artery from alveolar crest at four posterior maxillary teeth areas	
Table 11. Distance of alveolar antral artery from alveolar crest between dentat	
Table 12. Distance of artery from maxillary sinus floor at four maxillary teeth areas	47
Table 13. Distance of artery from maxillary sinus floor between dentate and edentulous	48
Table 14. Diameter of alveolar antral artery at four posterior maxillary teeth areas	49
Table 15. Diameter of alveolar antral artery between dentate and edentulous maxilla	50

Table 16. Diameter of alveolar antral arter	y between male and female50
Table 17. Classification of artery according	to position51
Table 18. Classification of artery canal acc	ording the diameter52



จุฬาลงกรณ์มหาวิทยาลัย Chulalongkorn University

12

## LIST OF FIGURES

Figure 1. Blood supply of the lateral wall of maxillary sinus
Figure 2. Lekholm's classification of bone quality
Figure 3. Classification of jaw atrophy in posterior maxilla15
Figure 4. Lateral window approach sinus floor elevation (a) Lateral window and
(b) bone graft
Figure 5. Abnormal position of left maxillary second premolar in axial view
Figure 6. Reference point of right maxillary second premolar
Figure 7. Setting the reference point in edentulous area
Figure 8. Real artery canal (a) axial view, (b) coronal view and (c) sagittal view34
Figure 9. Measurement of alveolar antral artery
Figure 10. Classification of alveolar antral artery according to position
Figure 11. Distance of alveolar antral artery to alveolar crest along the lateral
border of alveolar bone

จุฬาลงกรณมหาวทยาลย Chulalongkorn University

## 1. INTRODUCTION

#### 1.1 Background and rationale

Placing dental implants comes to be a viable treatment option when the remaining bone is sufficiently in good quality and quantity. However, placement of dental implant could fail and endanger the implantation process without bone augmentation in deficient alveolar ridge especially in posterior maxilla (1, 2).

In order to do reconstruction on insufficient remaining bone at posterior

maxilla, short implant can been used under the strict clinical protocol, but it is likely

to fail due to the poor quality of the bone (3). Even though implant-supported distal

cantilever can also be utilized, it can have a higher failure rate with longer distal

extension area (4). The placement of implant in maxillary tuberosity can also be an

alternative approach, but it can damage the maxillary artery. Although zygomatic

implant placement can be considered, this approach is not ready for every case

because of complexity of the surgical procedure needing surgical skill of surgeon, special instruments and sometimes-general anesthesia prior to do surgical procedure (5).

Placing implant combined with maxillary sinus floor elevation and bone graft is a predictable method with high rate of success, and it is also effective and useful to overcome the limitation of restoring the insufficient posterior maxillary alveolar bone (1). Therefore, maxillary sinus floor elevation with bone graft became popular and the choice of technique for augmentation of remaining insufficient alveolar bone prior to placing implant (2, 6).

Maxillary sinus floor elevation can be done by two techniques; lateral window

approach and transalveolar approach (7, 8). Transalveolar approach by osteotomes

has been increasingly applied with the development of equipment, but it is difficult

to secure a clear view, and the survival rate is low if the amount of residual bone is

insufficient (9). Therefore, the lateral approach has been widely considered as a stable

and predictable maxillary sinus bone graft.

While bone grafting via maxillary sinus floor elevation, detailed knowledge of anatomy of the maxillary sinus is mandatory. Maxillary sinus is a pyramidal shaped air spaced cavity that has an internal base and an apex extending to the zygomatic process of maxilla. Sometime septa may divide the sinus into two or more cavities. The Schneiderian membrane is attached to the bordering bone of the maxillary sinus. There are several vessels that supply the maxillary sinus, such as the posterior superior alveolar artery, the anterior superior alveolar artery, and the infraorbital artery. Posterior superior alveolar artery enters the posterior superior alveolar foramen on the maxillary tuberosity and gives off extraosseous and intraosseous branches anastomosing with infraorbital artery.

#### Chulalongkorn University

sinus bone graft using lateral window approach include maxillary sinus septum, maxillary sinus diseases, and artery embedded in the lateral wall of the maxillary sinus (10). Maxillary sinus lesions and maxillary septa may cause Sheneiderian membrane perforation during surgery. The intraosseous branch of posterior superior alveolar antral

Anatomy and variation of the maxillary sinus that can interfere with maxillary

artery (alveolar antral artery) running along the lateral wall of the maxillary sinus and anastomosing with the infraorbital artery can be damaged while removing the lateral bone of maxillary sinus. These vessels have to be taken into consideration during a sinus augmentation because of the potential risk of bleeding during the procedure (11).

Although bleeding is not life threatening, it could impair visualization and complicate augmentation procedure including elevation of the maxillary sinus membrane (10). Moreover, postoperative bleeding and hematoma formation may be occurred (12). Therefore, understanding of the prevalence, location and diameter of this artery is an important factor for increasing the success rate of maxillary sinus bone

graft via lateral window approach.

#### Chulalongkorn University

In previous researches, the alveolar antral artery was studied with cadaver or computed tomography (CT) scan. Although the prevalence of artery was 100% in cadaver study (13, 14), 47 to 89% of artery were investigated in CT study (15, 16). Most of the former studies revealed the prevalence of the alveolar antral artery of the maxillary sinus, the diameter of alveolar antral artery and the location of alveolar antral artery calibrated from the alveolar crest and maxillary sinus floor at selected posterior maxillary teeth areas. There was no foregoing paper about comparison of the prevalence, location and diameter of alveolar antral artery of four posterior maxillary teeth areas between dentate and edentulous maxillae. Meanwhile, studying this artery on Thai people has not been found yet. Before performing sinus floor elevation via lateral window approach, concerning the prevalence, location and diameter of alveolar antral artery of every posterior maxillary teeth area is compulsory. Once the prevalence, location and diameter of alveolar antral artery is realized, the osteotomy

can be accurately designed to prevent the vessel damage (12, 17).

Therefore, our objectives of this study were to perceive the prevalence,

location and diameter of alveolar antral artery at four posterior maxillary teeth areas

and compare those between dentate and edentulous maxillae by using cone beam

computed tomography (CBCT).

## 1.2 Research Questions

1. Is the distance of alveolar antral artery from alveolar crest shorter in

edentulous posterior maxilla than in dentate posterior maxilla?

2. Is the distance of alveolar antral artery from maxillary sinus floor longer in

edentulous posterior maxilla than in dentate posterior maxilla?

3. Is the prevalence of alveolar antral artery more investigated in dentate

posterior maxilla than in edentulous posterior maxilla?

## 1.3 Research Objectives

จุหาลงกรณ์มหาวิทยาลัย

Compare the prevalence, location and diameter of alveolar antral artery

between dentate and edentulous maxilla.

## 1.4 Research Hypothesis

1. The distance of alveolar antral atery from alveolar crest is shorter in edentulous

posterior maxilla than in dentate posterior maxilla.

2. The distance of alveolar antral atery from maxillary sinus floor is longer in

edentulous posterior maxilla than in dentate posterior maxilla.

3. The prevalence of alveolar antral artery is more investigated in dentate

posterior maxilla than in edentulous posterior maxilla.

## 1.5 Benefits of our study

This is the first study of alveolar antral artery that is related to lateral approach of maxillary sinus floor elevation by using CBCT especially in a group of Thai population. Our average results will provide predicting the diameter, distance from alveolar crest and distance from sinus floor of alveolar antral artery that may help in preoperative planning of lateral approach of sinus lift surgery in order to reduce bleeding complication.

## 1.6 Limitation of our study

# We did not know not only when and why the tooth was lost but also previous

maxillary sinus problem that affected on bone loss.

2. Limitation of time due to data loss (before 2013, January) caused by server

error.

## 1.7 Conceptual framework

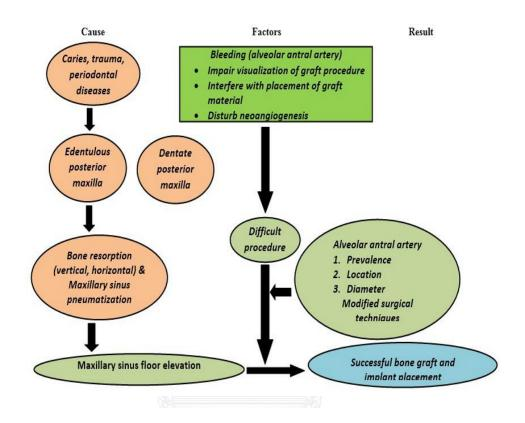

Chulalongkorn University

## 2. LITERATURE REVIEWS

#### 2.1 General anatomy of maxillary sinus

The maxillary sinus is the largest, the most constant of the paranasal sinuses and the first sinus to develop in utero. After birth, it grows rapidly in two periods, between birth and 3 years of life and between ages 7 and 18 years.

The maxillary sinus has a pyramidal shape with an anterior wall representing the facial surface of the maxilla. Its posterior bony wall separates it from the pterygomaxillary fossa medially and from the infratemporal fossa laterally. Its medial

wall separates it from the nasal cavity. It does not contain any bone and it is formed

by the middle meatus mucosa, a layer of connective tissue and the sinus mucosa.

The floor of the maxillary sinus is formed by the alveolar process of the

maxillary bone and the hard palate. In children, it is situated at the nasal floor level

and 5 to 10 mm below the nasal floor in mature age (18). The roof of the maxillary

sinus corresponds to the floor of the orbit, and frequently shows a posteroanterior

bony canal for the distal part of the second branch of the trigeminal nerve.

The Schneiderian (mucous) membrane is situated the inner walls of the sinus and in turn is covered by pseudo-stratified columnar ciliated epithelium. Serummucosa glands are located in the lamina directly underneath, especially next to the ostium opening. The thickness of the membrane ranges from 0.13mm to 0.5mm in general (19). However, inflammation or allergic phenomena may thicken it generally or locally.

Sometimes maxillary septum (Underwood septum) divide maxillary sinus into two or more cavities and separate maxillary sinus either totally or partially (20).

#### Chulalongkorn University

Abnormally thin or thick sinus membrane and presenting maxillary septum can provide

membrane perforation while performing sinus lift surgery (10).

### 2.2 Artery related to maxillary floor elevation

Three branches of maxillary artery; infraorbital artery, posterior lateral nasal

artery, and posterior superior alveolar artery supply nutrient to the maxillary sinus (11).

Posterior superior alveolar artery anastomoses intraosseously with infraorbital

artery. The intraosseous artery may be investigated at distance of 19mm from the sinus

floor on computed tomography (19). Vascularization of the grafting material placed in

sinus floor elevation procedure occurs via three routes (Figure 1).

Extraosseous anastomosis (EA): terminal branch of posterior superior alveolar

artery anastomosis with infraorbital artery (IOA) extraosseously. It can be found at a

#### หาลงกรณมหาวิทยาลัย

mean height of 23 to 26 mm from the alveolar crest. This branch may provide

hemorrhage while performing mucoperiosteal incisions (21).

Introsseous anastomosis (IA) or alveolar antral artery: a second branch of

posterior superior alveolar artery anastomose with infraorbital artery intraosseously.

This branch can be probed at a distance of 18.9 to 19.6 mm from the alveolar margin.

Accidently cutting this artery can be faced during drilling the maxillary sinus lateral bone (21).

The middle portion of the maxillary sinus membrane is supplied by the sphenopalatine artery, the terminal branch of maxillary artery.

The presence of this anastomosis must be investigated to avoid hemorrhage during operation, which may occur if extra osseous artery is cut during flap preparation and periosteum releasing incision and if intraosseous artery is perforated drilling the lateral maxillary sinus bone.

During the sinus elevation procedure, surgeon who has little knowledge about

anatomy of maxillary sinus blood supply can do injure these vessels accidently (10).

Though bleeding caused by damaged artery is not life-threatening because only small

blood vessel is involved, it may interfere with the elevation of the maxillary sinus

membrane and fixation of bone graft material by obstructing the visual field during

surgery. Although many papers reveal that only small vessel can be seen during lateral

window approach, Testori et al, 2010 (12) reported that nearly 3 mm in diameter

intraosseous artery was seen at that time of their operation and that vessel was ligated

and cut for prevention of visual impairment of surgical field. The distance of the alveolar artery from the alveolar crest is closely related to the alveolar bone resorption and sinus pneumatization. The more the bone resorption and sinus pneumatization, the closer the artery to the alveolar crest. So, this closer distance of artery can cause vessel laceration during drilling the maxillary sinus lateral bone. The higher the distance of alveolar antral artery from the alveolar crest, the safer the procedure avoiding from vessel cut (22). Therefore, understanding of the artery's course and position is important prior to do the maxillary sinus floor elevation procedure for increasing the success rate of maxillary sinus bone graft (10).

จุฬาลงกรณ์มหาวิทยาลัย Chulalongkorn University

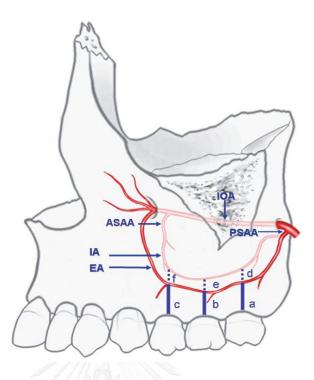

Figure 1. Blood supply of the lateral wall of maxillary sinus IOA: infraorbital artery ASAA: anterior superior alveolar artery PSSA: posterior superior alveolar artery IA: intraosseous anastomosis EA: extraosseous anastomosis

**CHULALONGKORN UNIVERSITY** 

# 2.3 Cone beam computed tomography (CBCT) and maxillary sinus floor elevation

The maxillary sinus is the paranasal sinus that impacts most on work of the oral and maxillofacial surgeons when treatment requires bone grafting in this area. Posterior maxillary bone augmentation via sinus lift is considered a conventional procedure for placing dental implant (1, 23). Cone beam computerized tomography (CBCT) is a gold standard for diagnosis and planning of sinus surgery (24). Understanding of the anatomic and functional relationships between the maxillary sinus and maxillary posterior teeth is important when dealing with maxillary sinus surgery planning. A significant difference in the bone height of the sinus floor exists between dentulous and edentulous individuals. Maxillary sinus expansion occurs with alveolar bone

atrophy after the tooth loss (25).

The placement of the dental implants in patients with the above condition requires preprosthetic surgical procedures such as alveolar bone grafting and sinus floor elevation. Providing sinus lift with bone grafting to patients who have lost maxillary posterior teeth and surrounding bone requires radiological assessment. The opening of the maxillary sinus osteomeatal complex (OMC) is located high in the medial sinus wall. Compromised maxillary sinus drainage system is associated with a higher risk of postoperative sinusitis, and is a significant area in examining patient with sinus complaints, there may be a justification to extend the field of view (FOV) to include the whole of the maxillary sinus including the OMC. This information permits assessing the risk of surgical planning (26). Infection and edema due to allergy, trauma, and tumor can obstruct maxillary sinus (27). Reaction of dental surgery, sinus lift procedure and periodontal problem may thicken the mucosa in the maxillary sinus floor (28). Perforation of the sinus membrane during sinus floor elevation is the most common complication, with the incidence rate of approximately 30% (29). Maxillary sinus diseases and septum may cause membrane perforation during surgery (10). The

intraosseous branch of posterior superior alveolar antral artery (alveolar antral artery)

running along the lateral wall of the maxillary sinus and anastomosing with the

infraorbital artery can be damaged while removing the lateral bone of maxillary sinus

(5). Therefore anatomy and variations of the sinus; artery, septa and mucosal thickening

can increase the risk of the sinus membrane perforation during implant surgery (30).

To obtain the above information and make a surgical planning prior to do sinus lift surgery, CBCT is mandatory.

Compared with medical CT scanners, CBCT devices offer a multimodal modality, giving comparable images of bone at sub millimeter resolution with inferior cost, both in financial and a substantially reduced footprint (31). Unlike CT, CBCT software is specific for maxillofacial applications. For many clinical dental situations, CBCT images are preferable to those from CBCT, particularly those requiring highly detailed sectional images of the osseous structures and teeth with generally low radiation dose burden.

Therefore, CBCT images also provide the information of the location of

anatomic structures, bone dimensions and morphology (32). CBCT can accurately

capture, display and provide 3-dimensional visualization of maxillofacial anatomy and

pathology. In maxillary sinus floor elevation procedure, it is important to be acquainted

with different anatomic and pathologic findings in sinus, to minimize the risk of

postoperative complications.

Regarding the above, anatomic variations and lesions of the maxillary sinus are common findings in CBCT of the maxillofacial region in dental patients referred to preimplant and sinus lift surgery. From the perspective of a dentist and maxillofacial surgeon, the evaluation of the maxillary sinus in CBCT appears to be relevant, additionally proprietary software has become available that will allow clinicians to manipulate digital images on a personal computer. Prospective investigations would further minimize risks and identify treatment requirements as part of interdisciplinary collaboration for the well-being of the patients. Today CBCT is an integrated diagnostic method to properly assess the risk and prognosis of treatment. It is advisable to develop clinical guidelines for a complete maxillary sinus examination so that nothing

is overlooked and to provide successful oral rehabilitation and improving quality of life

in dental patients.

### 2.4 Quality and quantity of the bone in edentulous posterior maxilla

After the tooth loss, alveolar bone resorption is occurred due to the periodontal diseases, caries and trauma, and this process makes difficult in implant placement (1). Frequently, molar teeth furcation leads to alveolar bone resorption because of inaccessibility to clean that area. It is also convenient to remove calculus because of narrow space. As a consequence, periodontal diseases and loss of bone height leads to loss of tooth.

Generally, posterior maxilla consists of a thin facial plate and the underlying trabecular bone has a low mineral content. Loss of posterior maxillary teeth can make

reduced bone not only horizontally but also vertically at the expense of the labial

plate. Because of this problem, the horizontal bone loss can be found more rapidly in

posterior maxilla than other regions of the jaw (33).

This process of resorption is promoted by very low vascularization of the

alveolar and trabecular bones. Even if it reduces by 60%, however, the remaining ridge

is wide enough in the posterior maxilla for placing implant fixtures. Continuous bone

resorption moves the crest of alveolar bone towards the palate at the expense of the bone width (34). Then, posterior maxilla leads to become atrophy until the overall alveolus is ablated to basal bone.

While the teeth are in function, maxillary sinus keeps its size but after the posterior teeth loss, it widens and this process leads to maxillary sinus pneumatization (33). The maxillary antrum expansion can be seen both posteriorly and anteriorly, probably occupying the canine region. After the teeth loss, the posterior maxillary bone amount is notably decreased, maxillary sinus expansion and pneumatization can be found. This occurrence is probably the consequence of atrophy due to decreased

bone strain from the function of occlusion.

#### Chulalongkorn University

notably lower comparing with the implant success rate in the mandible (35). The causes of higher implant failure rates in the maxilla are due to poor bone quality and quantity (36). Bone density of maxilla is more inferior than that of mandibular and this cause unfavorable in osseointegration process (35). Moreover, the morphology and

The osseointegrated implant success rate in posterior maxillary region is

configuration of edentulous maxilla has revealed poor survival rates in conventional implant placement (37).

Maxillary bone consists of cortical (outer) and cancellous (inner) bone layers. Cortical bone has a higher modulus of elasticity and better osseointegration process to occur in a higher bone density comparing with cancellous bone (38). This is probably due to increased bone implant contact that creates a better strength of anchorage promoting implant stability (39). Regarding Leckholm and Zarb, the quality of jaw bones can be categorized into four groups (38) *(Figure 2)*.

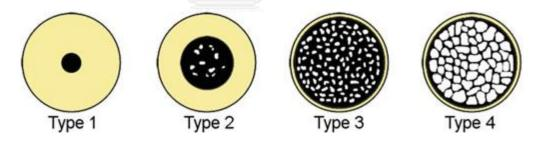

Figure 2. Lekholm's classification of bone quality

Type 1 bone consists of homogenous compact bone. Type 2 bone contains a

dense cancellous bone core surrounded by cortical bone in 2 mm thickness. Type 3 bone has a core of dense cancellous bone surrounded by a thin layer of cortical bone

and Type 4 bone consists of a thin layer of cortical bone surrounding a core of low

density cancellous bone of poor strength. Normally, the anterior maxillary region can be classified as Type 3 whilst the posterior region or specifically the molar region is classified as Type 4. Mandible is basically more densely corticated than maxillae. It is noted that there is a high correlation between poor bone density and implant failure.

In dentistry, treatment plan depends on edentulous jaw type classification. Atrophic jaw bone involves vertical and horizontal alveolar bone loss as well as bone remodelling process that affects the external shape and the internal structure (40). This can be seen as chronic and irreversible fashion because of tooth extraction, trauma, infection, maxillary sinus pneumatization and ablative tumor surgery (41). The type of alveolar bone atrophy in maxilla and mandible is different that maxilla shows centripetal resorption but mandible reveals centrifugal resorption (42). Higher tendency of bone resorption is seen at the edge of alveolar bone rather than at the bottom part of the socket after the removal of tooth from the socket. According to Tallgren's classic study, more than 2 mm vertical bone loss was investigated in the anterior jawbone

between the first year after teeth extraction and insertion of complete dentures.

Anyhow, the resorption rate of alveolar edge reduced to 0.05 mm/year in maxilla and

0.20 mm/year in mandible after the tooth loss (43).

The maxillary bone resorption will move the remaining alveolar bone superiorly and medially. In posterior maxillary region, critical bone atrophy can cause in Class VI thin bone layer with a characteristics of reduced cortical bone thickness, or in a more severe cases a total loss of bone as illustrated in *(Figure 3)* (35).

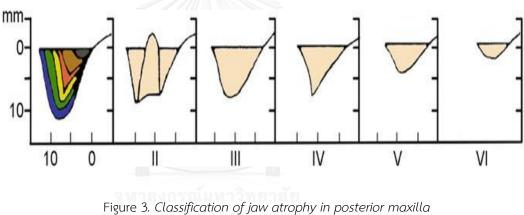

Figure 3. Classification of jaw atrophy in posterior maxille

This is due to critical process of remodelling which happens within the

cancellous bone itself after tooth extraction. The thin cortical bone layer reduced the implant anchorage power, causing loss of osseointegration. The insufficient bone quantity can be overcomed via various types of bone augmentation procedures for placing dental implant in the posterior maxillary region. In order to do reconstruction on insufficient remaining bone at posterior maxilla, short implant can been used under the strict clinical protocol, but it is likely to fail due to the poor quality of the bone (3). Even though implant-supported distal cantilever can also be utilized, it can have a higher failure rate with longer distal extension area (4). The placement of implant in maxillary tuberosity can also be an alternative approach, but it can damage the maxillary artery. Although zygomatic implant placement can be considered, this approach is not ready for every case because of complexity of the surgical procedure needing surgical skill of surgeon, special instruments and sometimes-general anesthesia prior to do surgical procedure

(5).

placing implant (2, 6).

## CHULALONGKORN UNIVERSITY

is a predictable method with high rate of success, and it is also effective and useful to overcome the limitation of restoring the insufficient posterior maxillary alveolar bone (1). Therefore, maxillary sinus floor elevation with bone graft became popular and the choice of technique for augmentation of remaining insufficient alveolar bone prior to

Placing implant combined with maxillary sinus floor elevation and bone graft

#### 2.5 Surgical technique of maxillary sinus floor elevation

Originally, maxillary sinus floor elevation was reported by Tatum in 1976 and afterward published by Boyne in 1980 (7, 8). This is the most common augmentation procedure in posterior maxillary area where maxillary sinus pneumatization and/or vertical bone loss has happened.

Recently, two approaches of the maxillary sinus floor elevation can be seen in the literature. The first approach (lateral window approach) is the classic and the more frequently performed technique by Tatum (7). More currently, Summers recommended a second approach (the crestal approach) using osteotomes (8).

#### หาลงกรณ์มหาวิทยาลัย

In lateral window approach, crestal incision is started on the alveolar ridge.

Occasionally, the incision line is made slightly palatal to the alveolar crest to preserve

keratinized attached gingiva for solid wound closure and to prevent wound dehiscence.

A full-thickness flap is then raised to allow access to the lateral antral wall. Lateral

window is accomplished with a round bur to create a trapdoor on the lateral wall,

once the flap has been raised. The height of trapdoor should not be beyond the width of the sinus to allow for a final horizontal position of the new floor.

The sinus membrane is then gently lifted from the floor of the sinus with an antral curette. It is necessary to free up the sinus membrane in three directions not only anteriorly and posteriorly but also medially before seeking the medial trapdoor. A space is created after the sinus membrane elevation. This space is grafted with different materials to obtain platform for placing implant. Autogenous bone such as iliac crest, chin, anterior ramus, and tuberosity plays as a gold standard in grafting. Hydroxyapatite alone or mixed with autogenous bone can been utilized alternatively (1). To prevent membrane necrosis, overfilling of grafted bone should be avoided.

Implants can be placed both simultaneously (1-stage approach) and after up

to 12 months of grafting to allow graft maturation (2-stage approach). If the thickness

of bone is 4 mm or less, simultaneous implant would be jeopardized in stability. So,

2-stage approach should be needed. Although 1-stage procedure is less time-

consuming, it is more technically sensitive and its success rate depends on the amount

of remaining bone (1) (Figure 4).

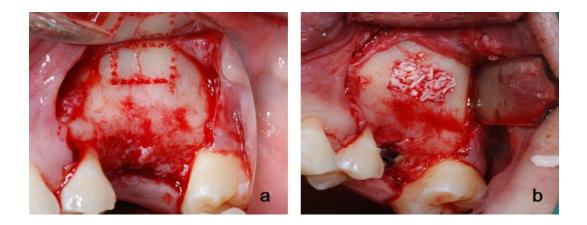

Figure 4. Lateral window approach sinus floor elevation (a) Lateral window and (b) bone graft

Crestal approach starts with a crestal incision. A full-thickness flap is then raised

to make alveolar ridge exposure. The smallest size of osteotome is tapped by a mallet

into the bone. The depth of osteotome extension depends on estimating preoperative

bone height underneath the maxillary sinus.

#### เหาลงกรณ์มหาวิทยาลัย

Increased sizes of osteotome are introduced sequentially to provide alveolar

bone expansion. After using the largest osteotome, grafted bone is put to the

osteotomy hole. Choosing diameter of implant fixture should be a little bit larger than

the osteotomy hole. It turns into the final osteotome, tenting the elevated sinus

membrane (1).

Crestal approach by osteotomes has been increasingly applied with the development of equipment, but it is difficult to secure a clear view and the survival rate is low if the amount of residual bone is insufficient (9). Therefore, the lateral approach has been widely considered as a stable and predictable maxillary sinus bone graft.

#### 2.6 Similar previous studies

According to Rosano et al. 2011 (22) in Italy, they studied 30 maxillary sinuses

in cadaver and 200 maxillary sinuses by CBCT for investigation of the prevalence and

#### หาลงกรณ์มหาวิทยาลัย

position of alveolar antral artery. In cadaver study, they did injecting liquid latex mixed

with green India ink through the external carotid artery and artery was investigated in

100% of cases. In CBCT study, artery was seen in only 47% of the cases and the position

of artery was  $11.25 \pm 2.9$  mm from the alveolar crest at first molar region.

Regarding Guncu et al. 2011 (44) from Turkey, 242 maxillary sinuses were

studied for investigation of the prevalence and location of alveolar antral artery using

CBCT. Prevalence was 64% and location was 18  $\pm$  4.9 mm from the alveolar crest.

Kqiku et al, 2013 (14) (Austria) proved that artery was seen in 100% of the

subjects and location of the artery was 14.7mm at second premolar, 14.5mm at first

molar and 17.7mm at second molar regions from the alveolar crest in their cadaver

study.

To regard with our literature review of 10 previous CT studies on 2100 maxillary

sinuses, the prevalences of alveolar antral artery of maxillary sinus are the followings.

จุฬาลงกรณ์มหาวิทยาลัย Chulalongkorn University

No.	Papers	Country	No. of sample	Detection rate
1.	Elian et al. 2005 (45)	France	50	52.9%
2.	Mardinger et al. 2007 (46)	Israel	208	55%
3.	Rosano et al. 2011 (22)	Italy	200	47%
4.	Guncu et al. 2011 (44)	Turkey	242	64.5%
5.	Park et al. 2012 (47)	Korea	93	54.8%
6.	Kang et al. 2013 (20)	Korea	150	64.3%
7.	Ilguy et al. 2013 (48)	Turkey	270	89.3%
8.	Kurt et al. 2014 (49)	Turkey	292	78%
9.	Apostolakis et al. 2014 (16)	Greece	312	82%
10.	Yang & Kye. 2014 (50)	Korea	283	32.5%
11.	Average of review		2100	62.03%

According to the Park et al, 2012 (47) (Korea), 93 maxillary sinuses were studied

for the prevalence and location of the alveolar antral artery using CBCT. The results

were the followings.

Distance of artery from alveolar crest				
Tooth area Dentate Eden		Edentulous		
Premolar	20.62 ± 3.05 mm	18.83 ± 2.79 mm		
Molar 17.50 ± 2.84 mm 15.50 ± 1.64 mm		15.50 ± 1.64 mm		
	Distance of artery from sinus floor			
Tooth area	Tooth area Dentate Edentulous			
Premolar	Premolar         8.21 ± 2.79 mm         7.75 ± 3.31 mm			
Molar	Molar 7.53 ± 2.15 mm 7.97 ± 2.31 mm			
Total prevalence of artery - 66.7 % (51/93)				

#### จุฬาลงกรณ์มหาวิทยาลัย

In this cases, the distance of alveolar antral from the alveolar crest was longer

in dentate group than in edentulous group. The distance of the artery from maxillary

sinus floor at molar area in dentate group was shorter than in edentulous group, but

the distance of the artery from maxillary sinus floor at premolar area in dentate group

was longer than in edentulous group and the measurement result was reverse. The

prevalence was 66.7%.

Regarding the above papers, detection rate and location of the artery are different from country to country and some results are reverse. Today, the study of this artery in Thai people has not been seen in the literature yet. Therefore, we would like to know and investigate the prevalence, location (alveolar antral artery to alveolar crest and maxillary sinus floor) and diameter of alveolar antral artery in a group of Thai population between dentate and edentulous maxillae using CBCT.



จุฬาลงกรณ์มหาวิทยาลัย Chulalongkorn University

#### 3. MATERIAL AND METHODS

#### 3.1 Research methodology framework

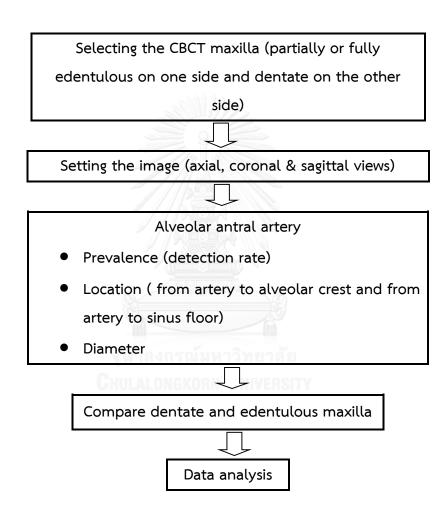

#### 3.2 Study Design

This is retrospective study using the CBCT images of maxillary sinus.

#### 3.3 Ethical Consideration

Our research was approved by Human Ethical Committee of Faculty of

Dentistry, Chulalongkorn University on July 8, 2014. (Letter No. 050/2014)

#### 3.4 Materials

3.4(a) Subjects

Maxillary CBCT images from patients undergoing CBCT imaging for

implant therapy at the Department of radiology, Faculty of Dentistry,

Chulalongkorn University, Bangkok, Thailand from 2013, January to 2015, May

were retrospectively selected.

#### 3.4(b) Inclusion Criteria

1. Image of CBCT maxilla was fully or partially edentulous on one side and

dentate on the other side.

2. CBCT volumes that cover all maxillary teeth and maxillary sinus were

included.

#### 3.4(c) Exclusion Criteria

- 1. Pathology that could affect the calibration were excluded.
- 2. Poor quality of CBCT volume such as scattering and inferior level of window

exposure were excluded.

3. Teeth with abnormal position in axial view that can provide wrong value of

diameter while calibrating the diameter in tooth axis bucco-palatally were

excluded for individual measurement of four posterior maxillary areas

(Figure 5).

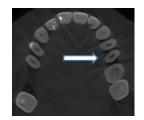

Figure 5. Abnormal position of left maxillary second premolar in axial view.

#### 3.4(d) Data sampling method

According to the inclusive and exclusive criteria, records of CBCT maxilla

were shortlisted. Sample size was calculated by the following formula (51).

Sampling was done by simple random sampling method.

n = 
$$Z_{\alpha/2}^2 p q$$
  
 $d^2$ 

Where  $\alpha$  = probability of type I error

= 0.05 (2-sided), 
$$Z_{0.05/2} = Z_{0.025}$$
 = 1.96

(Margin of error)

 $n = (1.96)^2 (0.62) (0.38) = 184.71$ 

 $(0.07)^2$ 

3.5 Methods

#### 3.5(a) Calibration

Calibration was done by a master student who is doing recent thesis

under the close supervision of an experienced oral and maxillofacial radiologist

and surgeon. Intra examiner variance was measured during the study on CBCT

scans by reading twice of 20% of total cases by the reviewer. The two readings

were separated by at least one month and the CBCT scans were selected

randomly.

#### 3.5(b) Image setting before measurement

All CBCT images were performed using 3D Accuitomo 170 (J Morita MFG.

CORP., Kyoto, Japan) with 90 kVp, 5 mA, 17.5 seconds exposure time and field

of view in 10 x 10cm. Images were reconstructed with 0.25 mm voxel size.

All the reconstructions and measurements were accomplished with the

use of One Volume Viewer software (J Morita MFG. CORP., Kyoto, Japan).

Appropriate background lighting and a Samsung computer (Intel(R) Core(TM) i3-

3120M CPU @ 2.50GHz) (Samsung Electronics Co. Ltd, Korea) screen were

applied for the analysis of the images.

3.5(c) Measurement of alveolar antral artery

The measurement reference points was the center of the first premolar,

second premolars, first molar and second molar mesiodistally and

bucolingually according to the tooth axis in axial view and at the level of bucal

alveolar crest in coronal view (Figure 6).

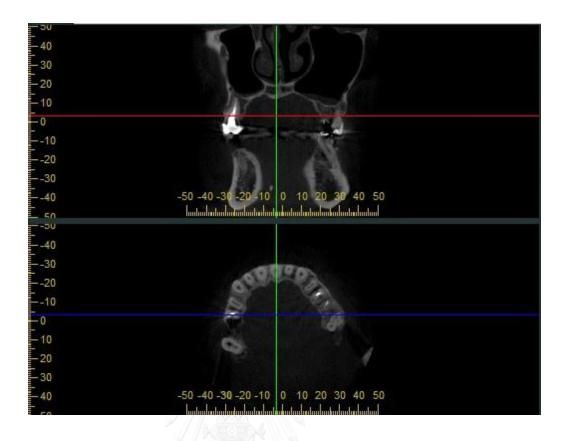

Figure 6. *Reference point of right maxillary second premolar* (center of the tooth mesiodistally and bucolingually according to the tooth axis in axial view and at the level of buccal alveolar crest in coronal view)

จุหาลงกรณ์มหาวิทยาลัย

To locate the measurement standard point in edentulous maxilla,

equal distance from the adjacent tooth of dentate side was applied (47). To

make the reference point at edentulous maxillary left second molar area, the

measurement from the center of maxillary right first molar to the center of

maxillary right second molar was done (Figure 7-a). Horizontal 180 degree plane

was drawn from the center of maxillary right second molar and the line

regarding the buccopalatal tooth axis of maxillary right second molar was also drawn. Then the angle between horizontal 180 degree plane and the line regarding tooth axis was measured (*Figure 7-b*). These two measurements were applied to make reference point in edentulous area. The measurement was done from the center of maxillary left first molar to obtain the value from the right dentate side and the tip of the measurement have to be the center of alveolar crest buccopalatally (*Figure 7-c*). The horizontal 180 degree plane was drawn from the tip of that measurement line and angulation was measured from that horizontal line until getting the same value from right dentate side.

Then the line was drawn regarding to that angle and this line will be the

reference line of edentulous maxillary second molar (Figure 7-d). All the

reference points for edentulous areas were set like this.

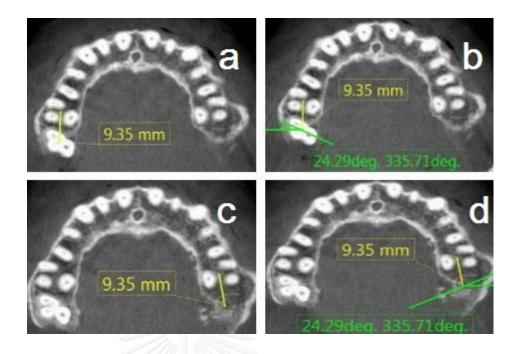

Figure 7. Setting the reference point in edentulous area

Then, in coronal view, the radiolucent structure artery canal that runs

by being fully or partially embedded in the lateral wall of maxillary sinus at

four areas of posterior maxilla (first premolar, second premolar, first molar and

second molar) in both dentate and edentulous maxilla was examined. To

distinguish the real artery canal and artificial defect generated while

reconstructing CT images, axial, sagittal and coronal images will be contrasted

to reconfirm that the regions contain artery (Figure 8).

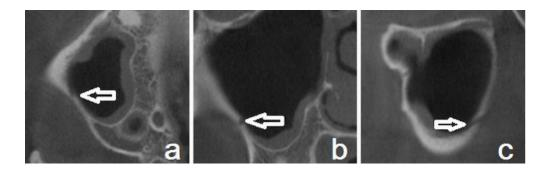

Figure 8. Real artery canal (a) axial view, (b) coronal view and (c) sagittal view

If there is an artery, the diameter of artery was recorded as the greatest

distance between the inner sides of the cortical bone in coronal view (16)

(Figure 9). The distance from lower border of artery to the lowest point of the

buccal alveolar ridges at the center of first, second premolars and first, second

molars was measured vertically (44) (Figure 9). The distance from lower border

of the artery to the lowest point of the maxillary sinus floor was also measured

vertically (44) (Figure 9).

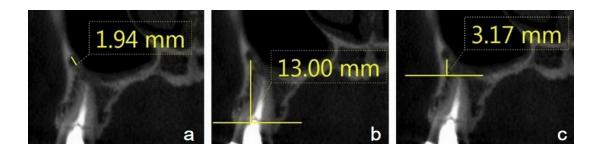

Figure 9. Measurement of alveolar antral artery (a) Diameter (b) Distance of artery from alveolar crest (c) Distance of artery from maxillary sinus floor

### 11111100 C

Then the following parameters were evaluated.

(a) Prevalence of alveolar antral artery of maxillary sinus

According to Apostolakis & Bissoon. 2014 (16), artery canal investigated

at least one of four posterior maxillary teeth areas represents the prevalence

of artery canal of maxillary sinus.

(b) Prevalence of alveolar antral artery of four posterior maxillary teeth areas

(c) The distance of alveolar antral artery from alveolar crest of four posterior

maxillary teeth areas

(d) The distance of alveolar antral artery from maxillary sinus floor of four

posterior maxillary teeth areas

(e) Diameter of alveolar antral artery of four posterior maxillary teeth areas of

four posterior maxillary teeth areas

(f) Classification of alveolar antral artery according to the position

Position of alveolar antral artery canal was divided into three types modified from Guncu et al. 2011 (44): (a) intraosseous - tunnel shape (b) intraosseous - circular shape (c) below the maxillary sinus membrane (*Figure* 

10).

(g) Classification of alveolar antral artery according to diameter

Diameter of the artery canal was classified into three groups according

to Mardinger et al. 2007 (46): (a) diameter < 1 mm, (b) diameter 1 - 2 mm, and

(c) diameter > 2 mm.

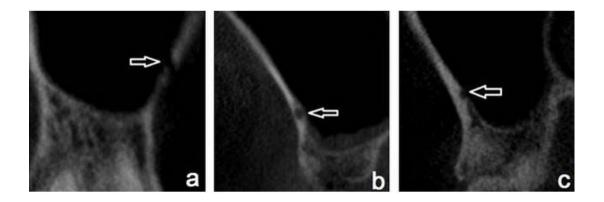

#### Figure 10. Classification of alveolar antral artery according to position

(a) Artery canal is situated intraosseously as a tunnel shape in the lateral wall of maxillary sinus in coronal view of CBCT image. (intraosseous - tunnel shape) (b) Artery canal is situated intraosseously as a circular shape in the lateral wall of maxillary sinus in coronal view of CBCT image. (intraosseous - circular shape) (c) Artery canal is situated below the membrane of maxillary sinus in coronal view of CBCT image. (below the maxillary sinus membrane)



#### 3.6 Statistical analysis

All data were analyzed using the statistical software SPSS 22.0 (IBM, NY,

USA). The prevalence of alveolar antral artery canal of maxillary sinus and four posterior maxillary teeth areas was compared according to gender and type of jaw using Pearson chi-square test. A significant correlation among the mean value and standard deviation of the distance of artery to alveolar crest, the distance of artery to sinus floor and diameter of artery of four posterior maxillary teeth areas were tested by ANOVA. The mean value and standard deviation of the distance of artery to alveolar crest, the distance of artery to sinus floor and diameter of artery canal of four posterior

maxillary areas were compared not only between dentate and edentulous but also

between male and female via independent t test. Pearson correlation was used to

determine intraexaminer variance for 20% of total samples.

#### 4. RESULTS

#### 4.1 Demographic data

4.1(a) Maxillary sinuses

To regard with our selection criteria, 184 maxillary sinuses were satisfied.

Ninety-one were dentate and ninety-three were edentulous maxilla (Table 1). Fifty-

eight were in male and one hundred and twenty-six were in female (Table 2). Mean

age and standard deviation of age was 51.16 ± 12.15 years and range from 19 to 84

years.

Table 1. Dentate and edentulous maxillary sinuses				
Dentate	Edentulous	Total		
91	93	184		

Table 2. Male and female maxillary sinuses

Male	Female	Total
58	126	184

Of total 746 posterior maxillary teeth areas, 671 areas were obtained by our

selection criteria. Of 671 areas, 563 were dentate and 108 were edentulous maxilla

(Table 3). In distribution of gender, 203 were male and 468 were female (Table 4).

Tooth areas	Dentate	Edentulous	Total
1 <sup>st</sup> premolar	122	8	130
2 <sup>nd</sup> premolar	153	24	177
1 <sup>st</sup> molar	131	51	182
2 <sup>nd</sup> molar	157	25	182
All four areas	563	108	671

Table 3. Dentate and edentulous posterior maxillary teeth areas



Table 4. Male and female posterior maxillary teeth areas

Tooth areas	Male	Female	Total
1 <sup>st</sup> premolar	37	93	130
2 <sup>nd</sup> premolar	54	123	177
1 <sup>st</sup> molar	56	126	182
2 <sup>nd</sup> molar	56	126	182
All four areas	203	468	671

#### 4.2(a) Prevalence of alveolar antral artery canal of maxillary sinus

The alveolar antral artery canal was detected in 111 of total 184 sinuses (60.3%). Comparison of the prevalence of artery canal of maxillary sinus between dentate side (54 of 91, 59.3%) and edentulous side (57 of 93, 61.3%) and between male (38 of 58, 65.5%) and female (73 of 126, 57.9%) was no statistically significant difference (Table 5 & 6).

D PLANY MAL				
	Dentate (N=91)	Edentulous	<b>Total</b> (N=184)	
		(N=93)		
No. of detection	54 (59.3)	57 (61.3)	111 (60.3)	
(%)	DIOLALONGKONN	PRIVERSITI		

Table 5. Prevalence of alveolar antral artery between dentate and edentulous maxilla

P=0.880, Pearson chi-square test

	<b>Male</b> (N=58)	Female (N=126)	<b>Total</b> (N=184)
No. of detection (%)	38 (65.5)	73 (57.9)	111 (60.3)

Table 6. Prevalence of alveolar antral artery between male and female

P=0.418, Pearson chi-square test

# 4.2(b) Prevalence of alveolar antral artery canal of four posterior maxillary teeth areas

Of total 671 posterior maxillary teeth areas, artery canal was investigated at

208 areas (31.0%). Prevalence of alveolar antral artery canal at first premolar, second

premolar, first molar and second molar areas was 17.7%, 33.3%, 30.2% and 39.0%

respectively and statistically significant difference was discovered among them (P <

0.001, Pearson chi-square) (Table 7).

Tooth area	No. of detection (%)
1 <sup>st</sup> premolar (N=130)	23 (17.7)
2 <sup>nd</sup> premolar (N=177)	59 (33.3)
1 <sup>st</sup> molar (N=182)	55 (30.2)
2 <sup>nd</sup> molar (N=182)	71 (39.0)
Total 4 areas (N=671)	208 (31.0)

Table 7. Prevalence of alveolar antral canal at four posterior maxillary teeth areas

P value = 0.001, Pearson chi-square test

Although, artery canal was more detected in dentate than edentulous at

second premolar and second molar areas, more detection of artery canal was

investigated in edentulous than dentate at first premolar area, first molar area and in

total 4 areas. But, there was no statistically different significance between them (Table

8).

Tooth area	The prevalence of artery canal n/ total (%)		P value*
	Dentate	Edentulous	
1 <sup>st</sup> premolar	20/ 122 (16.4)	3/ 8 (37.5)	0.149
2 <sup>nd</sup> premolar	52/ 153 (34.0)	7/ 24 (29.2)	0.816
1 <sup>st</sup> molar	35/ 131 (26.7)	20/ 51 (39.2)	0.109
2 <sup>nd</sup> molar	62/ 157 (39.5)	9/ 25 (36.0)	0.827
Total 4 areas	169/ 563 (30.0)	39/ 108 (36.1)	0.213

Table 8. Prevalence of alveolar antral artery between dentate and edentulous maxilla

\*Pearson chi-square test

Artery canal was significantly more detected in male than female at all teeth

areas except second molar region. The prevalence of total four posterior maxillary

#### Chulalongkorn University

teeth areas between male (42.9%) and female (25.9%) was also statistically different

(P < 0.001, independent t test) (Table 9).

Tooth area	The prevalence of artery canal n/ total (%)		P value*
	Male Female		
1 <sup>st</sup> premolar	11/ 37 (29.7)	12/93 (12.9)	0.039
2 <sup>nd</sup> premolar	26/ 54 (48.2)	33/ 123 (26.8)	0.009
1 <sup>st</sup> molar	26/ 56 (46.4)	29/ 126 (23.0)	0.003
2 <sup>nd</sup> molar	24/ 56 (42.9)	47/ 126 (37.3)	0.513
Total 4 areas	87/ 203 (42.9)	121/ 468 (25.9)	<0.001

Table 9. Prevalence of alveolar antral artery between male and female

\*Pearson chi-square test

4.2(c) The distance of alveolar antral artery canal from alveolar crest of four posterior maxillary teeth areas

Mean value of the measurement from artery to alveolar crest was 24.62  $\pm$  3.55

mm, 20.35  $\pm$  4.74 mm, 15.82  $\pm$  4.09 mm and 15.93  $\pm$  3.57 mm at first premolar, second

premolar, first molar and second molar appropriately and there was statistically

significant difference was seen among them (P value <0.001, ANOVA). Total four areas'

mean value of the measurement from artery to alveolar crest was 18.12  $\pm$  5.05 mm

(range from 5.44 ± 37.08) (Table 10).

Tooth area	Measurement	
	(Mean ± SD) mm	
1 <sup>st</sup> premolar	24.62 ± 3.55	
2 <sup>nd</sup> premolar	20.35 ± 4.74	
1 <sup>st</sup> molar	15.82 ± 4.09	
2 <sup>nd</sup> molar	15.93 ± 3.57	
Total 4 areas	18.12 ± 5.05	

Table 10. Distance of alveolar antral artery from alveolar crest at four posterior

maxillary teeth areas

P value < 0.001, ANOVA

Mean value of the measurement from artery canal to alveolar crest was greater

in dentate than edentulous at all posterior maxillary teeth areas and in total 4 areas

except second premolar area. But comparison of that between dentate (18.32  $\pm$  5.06

mm) and edentulous (17.25  $\pm$  4.94 mm) was not statistically significant. (P - 0.236)

(Table 11).

45

Tooth area	Measurement from artery to alveolar crest		P value*	
	(Mean ± SD) mm			
	Dentate	Edentulous		
1 <sup>st</sup> premolar	24.73 ± 3.51	23.87 ± 4.49	0.706	
2 <sup>nd</sup> premolar	20.18 ± 4.91	21.62 ± 3.10	0.454	
1 <sup>st</sup> molar	15.98 ± 4.16	15.53 ± 4.08	0.697	
2 <sup>nd</sup> molar	16.00 ± 3.45	15.47 ± 4.48	0.679	
Total 4 areas	18.32 ± 5.06	17.25 ± 4.94	0.236	

Table 11. Distance of alveolar antral artery from alveolar crest between dentate and edentulous maxilla

\*Independent t-test

4.2(d) The distance of alveolar antral artery canal from maxillary sinus floor of four maxillary teeth areas

Chill alongkorn University

Mean value of the measurement from artery to maxillary sinus floor was 11.08

± 4.49 mm, 8.01 ± 4.01 mm, 8.22 ± 4.43 mm, 7.39 ± 3.42 mm at first premolar, second

premolar, first molar and second molar appropriately and there was statistically

significant difference was seen among them (P value = 0.002, ANOVA). Mean value of

the measurement from artery to alveolar crest of total 4 areas was 8.19  $\pm$  4.11 mm

(range from 0.72 ± 19.56 mm) (Table 12).

Tooth area	Measurement	
	(Mean ± SD) mm	
1 <sup>st</sup> premolar	11.08 ± 4.49	
2 <sup>nd</sup> premolar	8.01 ± 4.01	
1 <sup>st</sup> molar	8.22 ± 4.43	
2 <sup>nd</sup> molar	7.39 ± 3.42	
Total 4 areas	8.19 ± 4.11	

Table 12. Distance of artery from maxillary sinus floor at four maxillary teeth areas

P value = 0.002, ANOVA

Mean value of the measurement from artery canal to maxillary sinus floor was

greater in edentulous than dentate at all posterior maxillary teeth areas and in total 4

areas except first premolar area. But comparison of that between dentate  $(8.00 \pm 4.05)$ 

mm) and edentulous (9.02  $\pm$  4.32 mm) was not statistically significant (P = 0.163) (Table

13).

CHILLALONGKORN UNIVERSITY

Tooth area	Measurement from artery to sinus floor		P value*
	(Mean ± SD) mm		
	Dentate	Edentulous	
1 <sup>st</sup> premolar	11.39 ± 4.69	9.04 ± 2.39	0.411
2 <sup>nd</sup> premolar	7.70 ± 4.10	10.21 ± 2.48	0.122
1 <sup>st</sup> molar	7.68 ± 4.01	9.16 ± 5.05	0.235
2 <sup>nd</sup> molar	7.33 ± 3.30	7.77 ± 4.36	0.722
Total 4 areas	8.00 ± 4.05	9.02 ± 4.32	0.163

Table 13. Distance of artery from maxillary sinus floor between dentate and edentulous

\*Independent t-test

4.2(e) Diameter of alveolar antral artery canal of four posterior maxillary teeth areas

Mean diameter of alveolar antral artery canal was  $1.15 \pm 0.51$  mm,  $1.07 \pm 0.36$ 

หาลงกรณ์มหาวิทยาลัย

mm, 1.27 ± 0.41 mm and 1.11 ± 0.40 mm at first premolar, second premolar, first

molar and second molar respectively and statistically significant difference was seen

among them (P = 0.045, ANOVA). The mean diameter of total 4 areas was investigated

to be  $1.14 \pm 0.41$  mm (range from 0.50 to 2.70 mm) (*Table 14*).

Tooth area	Diameter of artery	
	(Mean ± SD)mm	
1 <sup>st</sup> premolar	1.15 ± 0.51	
2 <sup>nd</sup> premolar	$1.07 \pm 0.36$	
1 <sup>st</sup> molar	$1.27 \pm 0.41$	
2 <sup>nd</sup> molar	$1.11 \pm 0.40$	
Total 4 areas	$1.14 \pm 0.41$	

Table 14. Diameter of alveolar antral artery at four posterior maxillary teeth areas

P value = 0.045, ANOVA

Even though mean diameter of artery canal was larger in dentate than

edentulous at first premolar and second premolar areas, larger mean diameter artery

canals was seen in edentulous at first molar, second molar areas and in total 4 areas.

But comparison of that between dentate and edentulous at four posterior maxillary

areas and in total 4 areas was not statistically significant (Table 15).

Tooth area	<b>Diameter of</b> a (Mean ±	P value*			
	Dentate	Dentate Edentulous			
1 <sup>st</sup> premolar	$1.20 \pm 0.52$	0.81 ± 0.27	0.222		
2 <sup>nd</sup> premolar	$1.09 \pm 0.37$	0.91 ± 0.37	0.215		
1 <sup>st</sup> molar	$1.27 \pm 0.40$	$1.28 \pm 0.42$	0.920		
2 <sup>nd</sup> molar	$1.10 \pm 0.42$	$1.15 \pm 0.27$	0.746		
Total 4 areas	1.14 ± 0.42	$1.15 \pm 0.37$	0.969		

Table 15. Diameter of alveolar antral artery between dentate and edentulous maxilla

\*Independent t-test

Diameter of artery canal was significantly larger in male than female at all teeth

areas and in total 4 posterior maxillary teeth areas except first premolar region (Table

16).

Tooth area	<b>Diameter of</b> (Mean ±	P value*	
	Male		
1 <sup>st</sup> premolar	1.21 ± 0.62	1.10 ± 0.39	0.595
2 <sup>nd</sup> premolar	$1.15 \pm 0.36$	$1.00 \pm 0.34$	0.112
1 <sup>st</sup> molar	1.44 ± 0.41	1.12 ± 0.34	0.003
2 <sup>nd</sup> molar	$1.34 \pm 0.37$	0.99 ± 0.36	<0.001
Total 4 areas	$1.38 \pm 0.46$	$1.02 \pm 0.35$	<0.001

Table 16. Diameter of alveolar antral artery between male and female

\*Independent t-test

# 4.2(f) Classification of alveolar antral artery canal according to the position

Artery canal is situated below the maxillary sinus membrane (58.7%), intraosseously as a tunnel shape (26.9%) and intraosseously as a circular shape (14.4%)

(Table 17).

Tooth area	Type 1	Type 2	Type 3	Total
	(n/ %)	(n/ %)	(n/ %)	Ν
1 <sup>st</sup> premolar	3/ 13.0	11/ 47.8	9/ 39.1	23
2 <sup>nd</sup> premolar	13/ 22.0	27/ 45.8	19/ 32.2	59
1 <sup>st</sup> molar	8/ 14.5	43/ 78.2	4/ 7.3	55
2 <sup>nd</sup> molar	6/ 8.5	41/ 57.7	24/ 33.8	71
Total 4 areas	30/ 14.4	122/ 58.7	56/ 26.9	208

Table 17. Classification of artery according to position

Type 1 = intraosseous - circular shape, type 2 = below the maxillary sinus membrane, type 3 =

intraosseous - tunnel shape.

4.2(g) Classification of alveolar antral artery canal according to the diameter

One to two mm diameter of artery canal was detected in 61.1% and < 1 mm

diameter was in 37.0% while only 1.9% of > 2mm diameter was seen in total 4 areas.

Like the result in total, 1 to 2 mm diameter artery canal was highly detected while <

1 mm diameter were in second and > 2 mm diameter arteries were in the lowest in

all posterior maxillary teeth areas (Table 18).

Tooth area	< 1mm	1 to 2 mm	> 2mm	Total
	(n/ %)	(n/ %)	(n/ %)	Ν
1 <sup>st</sup> premolar	10/ 43.5	12/ 52.2	1/ 4.3	23
2 <sup>nd</sup> premolar	23/ 39.0	35/ 59.3	1/ 1.7	59
1 <sup>st</sup> molar	13/ 23.6	41/ 74.5	1/ 1.8	55
2 <sup>nd</sup> molar	31/ 43.7	39/ 55.0	1/ 1.4	71
Total 4 areas	77/ 37.0	127/ 61.1	4/ 1.9	208

Table 18. Classification of artery canal according the diameter

Pearson correlation test for intraexaminer variance was 0.987.

### 5. DISSCUSSION AND CONCLUSSION

#### 5.1 Discussion

#### 5.1 (a) Prevalence of alveolar antral artery canal of maxillary sinus

When the prevalence of artery canal ranges from 47 to 89.3% (16, 20, 22, 44-

47), alveolar antral artery canal was evaluated in 111 of total 184 maxillary sinuses

(60.3%) in our study. Although our result investigated on Thai people was relatively

lower than the previous three reports (16, 48, 49) that revealed higher detection rate

of artery canal, 89.3%, 78% and 82% respectively conducted on Turkish and Greece

people, the result of our study was very similar to the value from the studies on (Asian)

Korean population that revealed 52.9%, 54.8% and 64.3% (20, 47, 52). With regard to

these values, artery canal was investigated less high via CBCT in Asian than European

and Turkish. The possible another reasons of less detection rate of artery of our study

than those three studies are due to different CBCT machines and resolution of CBCT

that depends not only on voxel dimension but also on hardware, contrast resolution,

artifacts and noises (53). When voxel size (0.25 mm) was applied in recent study, 0.2 mm was used in those three studies (16, 48, 49) that proved high detection rate, 89.3%, 78% and 82%. Therefore 0.2 mm and 0.4 mm diameter arteries were detected in the studies of Apostolakis et al. 2014 (16) and Ilguy et al. 2013 (48) studies respectively. However, less than 0.5 mm diameter artery could not be identified in our study. Anyhow, our result is still the same with the average prevalence (62.03%) of our

literature review of 10 previous CT studies on 2100 maxillary sinuses.

To compare the prevalence of artery canal of maxillary sinus between male

and female, our results showed no significant difference and this is the same with the

Park et al. 2012 (47) and Ilguy et al. 2013 (48). However, Kim et al. 2011 (52) conducted

higher detection was seen in male than female.

While higher prevalence was noticed in dentate than edentulous maxilla (48),

there was no significant difference between them in our study. This is limitation of our

research that we did not know when the tooth was lost. The longer duration of tooth

loss can provide more of the bone resorption on that area (33). That can affect on the

prevalence of artery canal at edentulous area (48).

5.1 (b) Prevalence of alveolar antral artery canal of four posterior maxillary teeth areas

At four posterior maxillary teeth areas, the artery canal was much more observed at second molar region (39.0%) than second premolar region (33.3%), first

molar region (30.2%) and first premolar region (17.7%).

While higher prevalence was significantly noticed in dentate than edentulous

maxilla in the study of Ilguy et al. 2013 (48), there was no significantly difference

between them in our study. This is limitation of our research that we did not know

when the tooth was lost. The longer duration of tooth loss can provide more of the

bone resorption on that area (33). That can affect on the prevalence of artery at

edentulous area (48). Although the previous result based on the prevalence of artery

canal of maxillary sinus, our result came from the prevalence of artery canal of four

posterior maxillary teeth areas.

Artery canal was significantly more detected in male than female while

investigating at four posterior maxillary teeth areas except second molar region. The

summarization of detection rate of total four posterior maxillary teeth areas was also statistically higher in male than female (p < 0.001). In the prevalence of artery canal of maxillary sinus, when there was no significant difference between male and female in our study according to Apostolakis & Bissoon. 2014 (16), Kim et al. 2011 (52) revealed higher detection rate was found in male. Definition of the prevalence of artery canal of maxillary sinus is that only artery investigated at least one of four posterior maxillary teeth areas represents the prevalence of artery canal of maxillary sinus (16). Interestingly, to confirm that detection of artery canal is higher in male than female, the value from the prevalence of artery of four areas of posterior maxillary teeth is clearly more realistic than that of the artery canal of maxillary sinus from previous

studies' technique. With regard to our study at four posterior maxillary areas, we could

conclude that greater detection of artery is observed in male than female.

# 5.1 (c) The distance of alveolar antral artery canal from alveolar crest of four posterior maxillary teeth areas

Artery canal is situated 24.62 ± 3.55 mm, 20.35 ± 4.74 mm, 15.82 ± 4.09 mm

and 15.93 ± 3.57 mm from the alveolar crest at first premolar, second premolar, first

molar and second molar appropriately in our study. The course of artery canal is

curved with the most inferior site at first molar area and the most superior site at first

premolar area. Location of artery canal at first premolar area is the safest for doing

lateral osteotomy of sinus lift because of the highest distance from the alveolar crest

among four posterior maxillary teeth areas. The nearest location of artery canal from

alveolar crest is first molar area in our study and this is the same with Yang & Kye. 2014

(50) and Kurt et al. 1014 (49); 15.6 ± 4.06 mm and 24.6 ±7.9 mm from alveolar crest

respectively. To compare with the result from Turkish people from Kurt et al. 2014

(49), artery canal is probed closer to the alveolar crest at first molar area in Asian than

Turkish via our study based on Thai people and Yang & Kye 2014 (50) conducted on

Korean. To avoid the accidental damage of alveolar antral artery, superior border of

lateral window have to be up to 15 mm from the alveolar crest regarding Mardinger

et al. 2007 (46) and Kang et al. 2013 (20) and they concluded that all of their cases were safe to perform surgery by their mean value from selected posterior maxillary areas. Although all posterior maxillary areas are safe for surgery with regard to mean value of our study, we investigated 55 cases of artery canal of total 208 (26%) located less than 15 mm from alveolar crest at molar areas. Therefore, to obtain good surgical outcome and reduce complications due to perforation of artery, CBCT is still necessary

prior to perform surgery to locate the artery canal in every case.

To compare the distance of artery canal from alveolar crest between dentate and edentulous, there was significantly higher in dentate than edentulous maxilla in the studies of Rosano et al. 2011 (22), Park et al. 2012 (47) and Ilguy et al. 2013 (48).

However there was no statistically significant difference in our study even greater mean

value distance was found at all teeth areas and in total four posterior maxillary teeth

areas of dentate maxilla except second premolar area that is due to abnormally very

high location of one artery canal (37.08 mm from alveolar crest) investigated at second

premolar area in edentulous maxilla. The possible reasons of no difference of artery

canal location from alveolar crest between dentate and edentulous maxilla is our

limitation of study that we did not know when the tooth was lost. The longer duration of tooth loss can provide more of the bone resorption on that area (33). And there was correlation between bone resorption and location of artery canal that is closer to the alveolar crest (48). Another reasons is only the images of the patients scheduled for sinus lift surgery were used as samples in the previous study (22). But we utilized images from the patients who planned for implant placement. Therefore, the situation of quantity of remaining bone may be different between the previous study and our study. The last reason is that although our results come from the measurement at four posterior maxillary teeth areas, selected posterior maxillary teeth areas were used to do calibration in previous study.

5.1 (d) The distance of alveolar antral artery canal from maxillary sinus floor of four posterior maxillary teeth areas

The distance from artery to maxillary sinus floor was 11.08  $\pm$  4.49 mm, 8.01  $\pm$ 

4.01 mm, 8.22 ± 4.43 mm, 7.39 ± 3.42 mm at first premolar, second premolar, first

molar and second molar appropriately. While the shortest distance from artery canal

to sinus floor was measured at first premolar area in Hur et al. 2009 (54), Kurt et al. 2014 (49) and our study revealed at second molar area. Although Hur et al. 2009(54) and Kurt et al. 2014 (49) investigated that the longest distance of artery canal from sinus floor was at first molar area, the highest location of artery canal was detected at first premolar area in our study. The mean distance of the artery canal of four posterior maxillary teeth areas from sinus floor was 8.19  $\pm$  4.11 mm in our study and 9.73 mm in Hur et al. 2009(54) that is conducted on Korean people. To compare with the mean value (13.25 mm) of Kurt et al. 2014 (49) studied on Turkish, alveolar antral artery is

more close to the maxillary sinus floor in Asian than Turkish.

To compare the distance from artery canal to maxillary sinus floor between

dentate and edentulous maxilla, greater mean distance from artery to sinus floor was investigated at all teeth area and in total 4 areas of edentulous maxilla except first premolar area. At first premolar area, greater distance was seen in dentate maxilla. Our result is nearly the same with the report of Park et al. 2012 (47) measured at two areas

(between premolars and between first molar and second molar) that greater distance

was found at molar area in edentulous maxilla but at premolar area, greater distance

was investigated in dentate maxilla oppositely. Both our result and report of Park et

al. 2012 (47) were statistically not significant between dentate and edentulous maxilla.

When the teeth are in function, size of maxillary sinus is stable, but sinus expends not

only posteriorly but also anteriorly after the posterior maxillary teeth are lost (34).

However, there was no sinus expansion at first premolar area in edentulous maxilla in

our study. We do agree with Jung et al. 2009 (55) that very low pneumatization can be

occurred at anterior maxillary sinus after the tooth extraction. Another reason is

limitation of our study that we did not know the duration of the tooth loss as we

mentioned earlier.

# จุฬาลงกรณิมหาวิทยาลัย Chulalongkorn University

5.1 (e) Diameter of alveolar antral artery canal of four posterior maxillary teeth areas

In our study, diameters of artery canal of four posterior maxillary teeth areas

were 1.15  $\pm$  0.51 mm, 1.07  $\pm$  0.36 mm, 1.27  $\pm$  0.41 mm and 1.11  $\pm$  0.40 mm at first

premolar, second premolar, first molar and second molar respectively. Although

Rahpeyma et al. 2014 (56) stated that the least risk of bleeding tendency be at second

molar area due to presenting smallest diameter of artery canal at that area, our result reveal that surgery at second premolar area is the safest ( $1.07 \pm 0.36$  mm diameter of artery canal). But we agree with Rahpeyma et al. (56) artery canal does not have a constant diameter even in the same artery.

There was no significant difference of mean diameter of artery canal between dentate and edentulous in our study. Although Pietrokovski. 1975 (33) proposed alveolar bone resoption is occurred not only in width but in height after the tooth loss, Apostolakis & Bissoon. 2014 (16) concluded that maxillary sinus expansion and lateral bone resorption are far lower chance than alveolar bone resorption. The result of Mardinger et al. 2007 (46) revealed there was no correlation of diameter of artery canal between in presence of teeth and absence of teeth areas. Therefore, we can conclude

between in presence of teeth and absence of teeth areas. Therefore, we can conclude

that diameter of artery canal is not different between in dentate and edentulous

maxilla.

In the study of diameter of artery canal of four posterior maxillary teeth areas,

larger diameter of artery canal was investigated in male than female at all areas. At

first molar region, second molar region and in total 4 areas, diameter of artery canal

of male was remarkably larger than that of female. Interestingly, all > 2 mm diameter artery canals (4 of 208/1.9%) were investigated only in male.

# 5.1 (f) Classification of alveolar antral artery canal according to the position

In the position of artery canal, while Guncu et al. 2011 (44) and Ilguy et al. 2014 (48) mentioned intreosseous - tunnel shape, below the membrane and outer the cortex of lateral sinus wall, intraosseous - circular shape, intraosseous - tunnel shape and below the membrane were investigated in our research. Instead of outer the cortex artery canal, intraosseous - circular type was discovered in our study. Although

intraosseous - tunnel artery canals were the most detected in previous two studies;

68.2% (44) and 71.1% (48), below the membrane type was the highest (58.7%) of all

four maxillary teeth areas and in overall in our investigation. Our result based on the

measurement at four posterior maxillary teeth areas, but the previous two papers did

not mentioned where and how many areas the calibration was performed.

#### 5.1 (g) Classification of alveolar antral artery canal according to the diameter

In classification of diameter of artery canal, 1 to 2 mm in diameter were the highly detected and followed by < 1 mm and > 2 mm at four posterior maxillary teeth areas. In average of four posterior maxillary teeth areas, 1 to 2 mm diameter were highly discovered (61.1%) and the second one was < 1 mm (37%) and the last was > 2 mm (1.9%) This is the same with Guncu et al. 2011 (44); 1 to 2 mm diameter (51.4%), less than 1 mm (36.1%) and > 2 mm (12.3%). Like this study, > 2 mm diameter was the lowest detection in the previous four studies; 6.7% (46), 12.3% (44), 4.35 (22) and 4% (16). To compare with those, > 2mm diameter artery canal was more rarely

detected in our research. The smallest diameter that we investigated was 0.5 mm (only

2 numbers). Our result is comparable with Rahpeyma et al. 2014 (56) that less than

0.5mm diameter artery canal were not detected.

We retrospectively examined 671 posterior maxillary areas (first premolar to second molar) on 184 maxillary sinuses via CBCT images. There were no significant differences of the prevalence of alveolar antral artery canal, the distance of alveolar antral artery canal from alveolar crest, the distance of alveolar antral artery canal from maxillary sinus floor and diameter of alveolar antral artery between dentate and edentulous maxilla

# 5.3 Further study

# The measurement of alveolar antral artery to alveolar crest along the lateral

border of alveolar bone (Figure 11) is clinically more useful than our measurement

technique. Comparison of alveolar antral artery between fully edentulous on one side

and fully dentate on the other will be more effective to obtain information between

dentate and edentulous maxilla. The combined study of all maxillary sinus anatomy

that can cause immediate complication in sinus lift surgery such as maxillary sinus

septum, maxillary sinus membrane and alveolar antral artery will provide more useful

information in sinus lift surgery than separate maxillary sinus anatomical study.

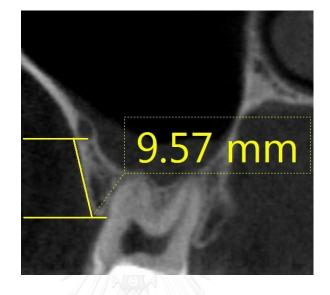

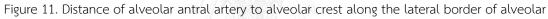



#### REFERENCES

1. Woo I, Le BT. Maxillary sinus floor elevation: review of anatomy and two techniques. Implant dentistry. 2004 Mar;13(1):28-32. PubMed PMID: 15017301.

2. Pjetursson BE, Tan WC, Zwahlen M, Lang NP. A systematic review of the success of sinus floor elevation and survival of implants inserted in combination with sinus floor elevation. J Clin Periodontol. 2008;35(s8):216-40.

3. Anitua E, Orive G, aguirre JJ, Andia I. Five-year clinical evaluation of short dental implants placed in posterior areas: A retrospective study. J Periodontol. 2008;79 Number 1:42-7.

4. Jaffin RA, Berman CL. The Excessive Loss of Branemark Fixtures in Type IV Bone: A 5-Year Analysis. J Periodontol. 1991;62(1):1-4.

5. Maló P, Nobre MdA, Lopes A, Ferro A, Moss S. Extramaxillary Surgical Technique: Clinical Outcome of 352 Patients Rehabilitated with 747 Zygomatic Implants with a Follow-Up between 6 Months and 7 Years. Clinical implant dentistry and related research. 2015; 17, Supplement 1:153-62.

6. Smiler DG, Johnson PW, Lodaza JL, Mish C, Rosenlicht JL, Tatum OH. Sinus lift grafts and endosseous implant: Treatment of the atrophic maxilla. Dent Clin North Am. 1992;36:151-86.

7. Tatum HJ. Maxillary and sinus implant reconstructions. Dent Clin North Am. 1986;30:207-29.

8. Summers RB. A new concept in maxillary implant surgery: the osteotome technique. Compendium. 1994;15:152-6.

9. Rosen PS, Summers R, Mellado JR, Salkin LM, Shanaman RH, Marks MH. The Bone-Added Osteotome Sinus Floor Elevation Technique: Multicenter Retrospective Report of Consecutively Treated Patients. The International journal of oral & maxillofacial implants. 1999;14:853-8.

10. Zijderveld SA, van den Bergh JP, Schulten EA, ten Bruggenkate CM. Anatomical and surgical findings and complications in 100 consecutive maxillary sinus floor elevation procedures. Journal of oral and maxillofacial surgery : official journal of the American Association of Oral and Maxillofacial Surgeons. 2008 Jul;66(7):1426-38. PubMed PMID: 18571027.

11. Ella B, Sedarat C, Noble Rda C, Normand E, Lauverjat Y, Siberchicot F, et al. Vascular connections of the lateral wall of the sinus: surgical effect in sinus augmentation. The International journal of oral & maxillofacial implants. 2008 Nov-Dec;23(6):1047-52. PubMed PMID: 19216273.

12. Testori T, Rosano G, Taschieri S, Del Fabbro M. Ligation of an unusually large vessel during maxillary sinus floor augmentation. A case report. European journal of oral implantology. 2010 Autumn;3(3):255-8. PubMed PMID: 20847995.

13. Rosano G, Taschieri S, Gaudy JF, Del Fabbro M. Maxillary sinus vascularization: a cadaveric study. The Journal of craniofacial surgery. 2009 May;20(3):940-3. PubMed PMID: 19461336.

 Kqiku L, Biblekaj R, Weiglein AH, Kqiku X, Stadtler P. Arterial blood architecture of the maxillary sinus in dentate specimens. Croatian medical journal.
 2013 Apr;54(2):180-4. PubMed PMID: 23630145. Pubmed Central PMCID: 3641875.

15. Elian N, S W, SC C, ZN J. Distribution of the maxillary artery s it relates to sinus floor augmentation. J Oral Maxillofac Implants. 2005;20(5):784-7.

16. Apostolakis D, Bissoon AK. Radiographic evaluation of the superior alveolar canal: measurements of its diameter and of its position in relation to the maxillary sinus floor: a cone beam computerized tomography study. Clinical oral implants research. 2014 May;25(5):553-9. PubMed PMID: 23413918.

17. Maridati P, Stoffella E, Speroni S, Cicciu M, Maiorana C. Alveolar antral artery isolation during sinus lift procedure with the double window technique. The open dentistry journal. 2014;8:95-103. PubMed PMID: 24949106. Pubmed Central PMCID: 4062959.

18. Cauwenberge PV, Sys L, Belder TD. Anatomy and physiology of the nose and paranasal sinuses. Immunol Allgery Cli North Am 2004;24 (1):1-17.

19. Fabbro MD, Testori T. Anatomy of maxillary sinus. Textbook of maxillary sinus surgery and alternatives in treatment. 2009;Chapter-2(8-21).

20. Kang SJ, Shin SI, Herr Y, Kwon YH, Kim GT, Chung JH. Anatomical structures in the maxillary sinus related to lateral sinus elevation: a cone beam computed

tomographic analysis. Clinical oral implants research. 2013 Aug;24 Suppl A100:75-81. PubMed PMID: 22150785.

21. Solar P, Geyerhofer U, Traxier H, Windisch A, Ulm C, Watzek G. Blood supply to the maxillary sinus relavent to sinus floor elevation procedures. clinical Oral Implant Research. 1999;10:34-44.

22. Rosano G, Taschieri S, Gaudy JF, Weinstein T, Del Fabbro M. Maxillary sinus vascular anatomy and its relation to sinus lift surgery. Clinical oral implants research. 2011 Jul;22(7):711-5. PubMed PMID: 21143535.

23. Nkenke E, Stelzle F. Clinical outcomes of sinus floor augmentation for implant placement using autogenous bone or bone substitutes: a systematic review. . Clinical oral implants research. 2009;4:124–33.

24. Cagici CA, Yilmazer C, Hurcan C, Ozer C, Ozer F. Appropriate interslice gap for screening coronal paranasal sinus tomography for mucosal thickening. Eur Arch Otorhinolaryngol.266:519–25.

25. Chan HL, Wang HL. Sinus pathology and anatomy in relation to complications in lateral window sinus augmentation. Implant dentistry.20:1–7.

26. Pignataro L, Mantovano M, Torretta S, Felisati G, Sambataro G. ENT assessment in the integrated management of candidate for (maxillary) sinus lift. Acta Otorhinolaryngol Ital. 2008;28:110– 9.

Brook I. Sinusitis of odontogenic origin. Otolaryngol Head Neck Surg.
 2006;35:349–55.

28. Shanbhag S, Karnik P. Association between periapical lesions and mucosal thickening: a retrospective Cone-beam computed study. Journal of endodontics. 2013;39:853–7.

29. Cakur B, Sumbullu MA, Durna D. Relationship among Sneiderian membrane, Underwood<sup>'</sup>s septa, and the maxillary sinus inferior border. Clinical implant dentistry and related research. 2011;6:1–4.

30. Neugebauer J, Ritter L, Mischkowski RA, Dreiseidler T, Schherer P, Ketterle M. Evaluation of maxillary sinus anatomy by cone - beam CT prior to sinus floor elevation. The International journal of oral & maxillofacial implants. 2010;5:258–5. 31. Angelopoulos C, Scarfe WC, farman AG. A Comparison of Maxillofacial CBCT and Medical CT. Atlas Oral Maxillofacial Surg N Am. 2012;20:1-17.

32. Beaumont C, ropoulos GZ, Rohmann K, Tatakis DN. Prevalence of maxillary sinus disease and abnormalities in patients scheduled for sinus lift procedures. J Periodontol. 2005;76:461–7.

33. Pietrokovski J. The bony residual ridge in man. J Prosthet Dent. 1975;34:456-62.

34. Misch CE. Divisions of available bone in implant dentistry. The International journal of oral & maxillofacial implants. 1990;7:9-17.

35. Li T, Kong L, Wang Y, Hu K, Song L, Liu B, et al. Selection of dental implant diameter and lengthin type IV bone: a three-dimensional finite element analysis International journal of oral and maxillofacial surgery. 2009;38 (10):1077-83.

36. Meyer U, Vollmer D, Runte C, Bourauel C, Joos U. Bone loading pattern around implants in average and atrophic edentulous maxillae: a finite-element analysis. The Journal of craniofacial surgery. 2001;29 (2):100-5.

37. Delvin H, Horner K, Ledgerton D. A comparison of maxillary and madibular bone mineral densities. J Prosthet Dent. 1998;79 (3):323-7.

38. Lekholm U, Zarb GA. Tissue-integrated prostheses. In: Branemark PI, Zarb GA, Albrektsson T. Tissue-integrated prosthese Quintessence, Chicago. 1985.

39. Danza M, Zollino I, Paracchini L, Riccardo G, Fanali S, Carinci F. 3D finite element analysis to detect stress distribution: spiral family implants. Journal of oral and maxillofacial surgery : official journal of the American Association of Oral and Maxillofacial Surgeons. 2009;8 (4):334-9.

40. Cawood JI, Stoelinga PJW, Blackburn TK. The evolution of preimplant surgery from preprosthetic surgery. International journal of oral and maxillofacial surgery. 2007;36 (5):377–85.

41. Nkenke E, Hahn M, Lell M, Wiltfang J, Mosgau SS, StechB B. Anatomic site evaluation of the zygomatic bone for dental implant placement. Clin Oral Impl Res. 2003;14:72–9. 42. Eufinger H, Gellrich NC, Sandmann D, Dieckmann J. Descriptive and metric classification of jaw atrophy: An evaluation of 104 mandibles and 96 maxillae of dried skulls. International journal of oral and maxillofacial surgery. 1997;26 (1):23–8.

43. Bryant SR, Zarb GA. Outcomes of implant prosthodontic treatment in older adults. J Can Dent Assoc. 2002;68 (2):97–102.

44. Guncu GN, Yildirim YD, Wang HL, Tozum TF. Location of posterior superior alveolar artery and evaluation of maxillary sinus anatomy with computerized tomography: a clinical study. Clinical oral implants research. 2011 Oct;22(10):1164-7. PubMed PMID: 21244499.

45. Elian N, Wallace S, Cho SC, Jalbout ZN, Froum S. Distribution of the maxillary artery as it relates to sinus floor augmentation. The International journal of oral & maxillofacial implants. 2005 Sep-Oct;20(5):784-7. PubMed PMID: 16274154.

46. Mardinger O, Abba M, Hirshberg A, Schwartz-Arad D. Prevalence, diameter and course of the maxillary intraosseous vascular canal with relation to sinus augmentation procedure: a radiographic study. International journal of oral and maxillofacial surgery. 2007 Aug;36(8):735-8. PubMed PMID: 17629462.

47. Park W-H, Choi S-Y, Kim C-S. Study on the position of the posterior superior alveolar artery in relation to the performance of the maxillary sinus bone graft procedure in a Korean population. J Korean Assoc Oral Maxillofac Surg. 2012;38:71-7.

48. Ilguy D, Ilguy M, Dolekoglu S, Fisekcioglu E. Evaluation of the posterior superior alveolar artery and the maxillary sinus with CBCT. Brazilian oral research.
2013 Sep-Oct;27(5):431-7. PubMed PMID: 24036981.

49. Kurt MH, Kurşun EŞ, Alparslan YN, Öztaş B. POSTERIOR SUPERIOR ALVEOLAR ARTERY EVALUATION IN A TURKISH SUBPOPULATION USING CBCT. Clinical Dentistry and Research. 2014;38(2):12-9.

50. Yang SM, Kye SB. Location of maxillary intraosseous vascular anastomosis based on the tooth position and height of the residual alveolar bone: computed tomographic analysis. J Periodontal Implant Sci. 2014;44:50-6.

51. Friedman LM, Furberg CD, Demets DL. Fundamentals of Clinical Trials: Springer; [cited Chapter-8]. Fourth:[133-67]. 52. Kim JH, Ryu JS, Kim KD, Hwang SH, Moon HS. A radiographic study of the posterior superior alveolar artery. Implant dentistry. 2011 Aug;20(4):306-10. PubMed PMID: 21778887.

53. Pauwels R, Beinsberger J, Stamatakis H, Tsiklakis K, Walker A, Bosmans H, et al. Comparison of spatial and contrast resolution for cone-beam computed tomography scanners. Oral surgery, oral medicine, oral pathology and oral radiology. 2012 Jul;114(1):127-35. PubMed PMID: 22727102.

54. Hur M-S, Kim J-K, Hu K-S, Bae HEK, Park H-S, Kim H-J. Clinical implications of the topography and distribution of the posterior superior alveolar artery. Journal of Craniofacial Surgery. 2009;20(2):551-4.

55. Jung YH, Nah KS, Cho BH. Maxillary sinus pneumatization after maxillary molar extraction assessed with cone beam computed tomography. Korean Journal of Oral and Maxillofacial Radiology. 2009;39(3):109-13.

56. Rahpeyma A, Khajehahmadi S, Amini P. Alveolar Antral Artery: Does its Diameter Correlate with Maxillary lateral wall Thickness in Dentate Patients? Iranian journal of otorhinolaryngology. 2014 Jul;26(76):163-7. PubMed PMID: 25009806. Pubmed Central PMCID: 4087855.

> จุฬาลงกรณ์มหาวิทยาลัย Chulalongkorn University

# Record of Measurements

Subject No (	), Age (	) yrs., Sex (	).
	$\mathcal{I},\mathcal{I}_{\mathcal{S}} \subset \mathcal{I}$	) yr 3., Dex (	<i>.</i>

1. Prevalence of alveolar antral artery of maxillary sinus

Right maxilla		Left r	naxilla
Dentate	Edentulous	Dentate Edentulous	

2(a) Location of alveolar antral artery (from lower border of artery to lowest point

of buccal alveolar crest)

	Right maxilla (mm)		Left ma	xilla (mm)
	Dentate	Edentulous	Dentate	Edentulous
First premolar				
Second				
premolar				
First molar				
Second molar				

2(b) Location of alveolar antral artery (from lower border of artery to lowest point

	Right maxilla (mm)		Left ma	xilla (mm)
	Dentate	Edentulous	Dentate	Edentulous
First premolar				
Second				
premolar		MILLIN		
First molar				
Second molar				

of maxillary sinus floor)

2(c) Diameter of alveolar antral artery artery (greatest distance between the inner

sides of the aretey canal)

	Right maxilla (mm)		Left ma	xilla (mm)
	Dentate	Edentulous	Dentate	Edentulous
First premolar				
Second premolar				
First molar				
Second molar				

# Statistic Output

 Table 1: Demographic data of Maxillary sinuses according type of jaw

	Type of jaw						
					Cumulative		
		Frequency	Percent	Valid Percent	Percent		
Valid	dentate	91	49.5	49.5	49.5		
	edentulous	93	50.5	50.5	100.0		
	Total	184	100.0	100.0			

 Table 2: Demographic data of Maxillary sinuses according to sex

	Sex					
					Cumulative	
		Frequency	Percent	Valid Percent	Percent	
Valid	male	58	31.5	31.5	31.5	
	female	126	68.5	68.5	100.0	
	Total	184	100.0	100.0		



 Table 3: Demographic data of four posterior maxillary teeth areas according to type

 of jaw

	Type of jaw					
					Cumulative	
		Frequency	Percent	Valid Percent	Percent	
Valid	dentate	563	83.9	83.9	83.9	
	edentulous	108	16.1	16.1	100.0	
	Total	671	100.0	100.0		

 Table 4: Demographic data of four posterior maxillary teeth areas according to type

 of jaw

			Sex		
					Cumulative
		Frequency	Percent	Valid Percent	Percent
Valid	ale	203	30.3	30.3	30.3
	female	468	69.7	69.7	100.0
	Total	671	100.0	100.0	



*Table 5:* Comparison of the prevalence of alveolar antral artery of maxillary sinus between dentate and edentulous maxilla

Type of jaw \* prevalence of artery Cross tabulation

Count
-------

		prevalenc	e of artery	
		presence	absence	Total
type of jaw	dentate	54	37	91
	edentulous	57	36	93
Total		111	73	184

# Chulalongkorn University

#### **Chi-Square Tests**

			Asymp. Sig.	Exact Sig.	Exact Sig.
	Value	df	(2-sided)	(2-sided)	(1-sided)
Pearson Chi-Square	.073 <sup>a</sup>	1	.787		
Continuity Correction <sup>b</sup>	.014	1	.905		
Likelihood Ratio	.073	1	.787		
Fisher's Exact Test				.880	.452
Linear-by-Linear Association	.073	1	.788		
N of Valid Cases	184				

a. 0 cells (0.0%) have expected count less than 5. The minimum expected count is 36.10.

 Table 6: Comparison of the prevalence of alveolar antral artery of maxillary sinus

 between male and female

Sex * prevalence of artery Cross tabulation
---

Count

		prevalenc		
		presence	Total	
sex	male	38	20	58
	female	73	53	126
Total		111	73	184

Chi-Sq	uare	Tests
--------	------	-------

	Value	df	Asymp. Sig. (2-sided)	Exact Sig. (2- sided)	Exact Sig. (1-sided)
Pearson Chi-Square	.954ª	1	.329		
Continuity Correction <sup>b</sup>	.663	1	.415		
Likelihood Ratio	.963	1	.326		
Fisher's Exact Test				.418	.208
Linear-by-Linear Association	.948	1	.330		
N of Valid Cases	184				

a. 0 cells (0.0%) have expected count less than 5. The minimum expected count is 23.01.



 Table 7: Comparison of the prevalence of alveolar antral artery of maxillary sinus of

 four posterior maxillary teeth areas

Count						
			toot	n		
		first	second		second	
		premolar	premolar	first molar	molar	Total
prevalence of artery	prese nce	23	59	55	71	208
	absen ce	107	118	127	111	463
Total		130	177	182	182	671

#### Prevalence of artery \* tooth Cross tabulation

#### Chi-Square Tests

			Asymp. Sig. (2-
	Value	df	sided)
Pearson Chi-Square	16.726 <sup>a</sup>	3	.001
Likelihood Ratio	17.680	3	.001
Linear-by-Linear Association	12.112	1	.001
N of Valid Cases	671		

a. 0 cells (0.0%) have expected count less than 5. The minimum expected count is 40.30.

 Table 8: Comparison of the prevalence of alveolar antral artery at first premolar area

 between dentate and edentulous

Type of jaw \* prevalence of artery Cross tabulation

Count

		prevalence		
		presence	absence	Total
type of jaw	dentate	20	102	122
	edentulous	3	5	8
Total		23	107	130

<b>Chi-Square Tests</b>	
-------------------------	--

			Asymp. Sig.	Exact Sig.	Exact Sig.
	Value	df	(2-sided)	(2-sided)	(1-sided)
Pearson Chi-Square	2.297ª	1	.130		
Continuity Correction <sup>b</sup>	1.076	1	.300		
Likelihood Ratio	1.898	1	.168		
Fisher's Exact Test				.149	.149
Linear-by-Linear Association	2.279	1	.131		
N of Valid Cases	130				

a. 1 cells (25.0%) have expected count less than 5. The minimum expected count is 1.42.



 Table 8: Comparison of the prevalence of alveolar antral artery at second premolar

 area between dentate and edentulous

Type of jaw \* prevalence of artery Cross tabulation

Count

		prevalence of artery		
		presence	absence	Total
type of jaw	dentate	52	101	153
	edentulous	7	17	24
Total		59	118	177

Chi-Square Tests						
			Asymp. Sig.	Exact Sig. (2-	Exact Sig.	
	Value	df	(2-sided)	sided)	(1-sided)	
Pearson Chi-Square	.217ª	1	.641			
Continuity Correction <sup>b</sup>	.054	1	.816			
Likelihood Ratio	.221	1	.638			
Fisher's Exact Test				.816	.415	
Linear-by-Linear Association	.216	1	.642			
N of Valid Cases	177					

a. 0 cells (0.0%) have expected count less than 5. The minimum expected count is 8.00.



 Table 8: Comparison of the prevalence of alveolar antral artery at first molar area

 between dentate and edentulous

Type of jaw \* prevalence of artery Cross tabulation

Count

		prevalence		
		presence	absence	Total
type of jaw	dentate	35	96	131
	edntulous	20	31	51
Total		55	127	182

	Value	df	Asymp. Sig. (2-sided)	Exact Sig. (2- sided)	Exact Sig. (1-sided)	
	Value	u	(2 31000)	Sidedy	(T Slucu)	
Pearson Chi-Square	2.719 <sup>a</sup>	1	.099			
Continuity Correction <sup>b</sup>	2.159	1	.142			
Likelihood Ratio	2.646	1	.104			
Fisher's Exact Test				.109	.072	
Linear-by-Linear Association	2.704	1	.100			
N of Valid Cases	182					

#### **Chi-Square Tests**

a. 0 cells (0.0%) have expected count less than 5. The minimum expected count is 15.41.

 Table 8: Comparison of the prevalence of alveolar antral artery at second molar area

 between dentate and edentulous

Type of jaw \* prevalence of artery Cross tabulation

Count

		prevalence		
		presence	absence	Total
type of jaw	dentate	62	95	157
	edentulous	9	16	25
Total		71	111	182

#### **Chi-Square Tests**

			Asymp. Sig.	Exact Sig.	Exact Sig.
	Value	df	(2-sided)	(2-sided)	(1-sided)
Pearson Chi-Square	.110ª	1	.740		
Continuity Correction <sup>b</sup>	.012	1	.911		
Likelihood Ratio	.111	1	.739		
Fisher's Exact Test				.827	.460
Linear-by-Linear Association	.110	1	.740		
N of Valid Cases	182				

a. 0 cells (0.0%) have expected count less than 5. The minimum expected count is 9.75.



 Table 8: Comparison of the prevalence of alveolar antral artery of four posterior

 maxillary teeth areas between dentate and edentulous

#### Type of jaw \* prevalence of artery Cross tabulation

Count

		prevalence		
		presence	absence	Total
type of jaw	dentate	169	394	563
	edentulous	39	69	108
Total		208	463	671

Chi-Square	e Tests
------------	---------

			Asymp. Sig.	Exact Sig.	Exact Sig. (1-
	Value	df	(2-sided)	(2-sided)	sided)
Pearson Chi-Square	1.573ª	1	.210		
Continuity Correction <sup>b</sup>	1.301	1	.254		
Likelihood Ratio	1.539	1	.215		
Fisher's Exact Test				.213	.128
Linear-by-Linear Association	1.571	1	.210		
N of Valid Cases	671				

a. 0 cells (0.0%) have expected count less than 5. The minimum expected count is 33.48.



 Table 9: Comparison of the prevalence of alveolar antral artery at first premolar area

 between male and female

Sex \* prevalence of artery Cross tabulation

Count

_		prevalence		
		presence	Total	
sex	male	11	26	37
	female	12	81	93
Total		23	107	130

Chi-Square Tests							
	Value	df	Asymp. Sig.	Exact Sig.	Exact Sig.		
	value	ui	(2-sided)	(2-sided)	(1-sided)		
Pearson Chi-Square	5.146ª	1	.023				
Continuity Correction <sup>b</sup>	4.056	1	.044				
Likelihood Ratio	4.783	1	.029				
Fisher's Exact Test				.039	.025		
Linear-by-Linear Association	5.107	1	.024				
N of Valid Cases	130						

a. 0 cells (0.0%) have expected count less than 5. The minimum expected count is 6.55.

b. Computed only for a 2x2 table

Chulalongkorn University

 Table 9: Comparison of the prevalence of alveolar antral artery at second premolar

 area between male and female

Sex *	preva	lence o	of artery	Cross	tabulation
-------	-------	---------	-----------	-------	------------

Count

		prevalence		
		presence	absence	Total
sex	male	26	28	54
	female	33	90	123
Total		59	118	177

**Chi-Square Tests** 

			Asymp. Sig.	Exact Sig.	Exact Sig.
	Value	df	(2-sided)	(2-sided)	(1-sided)
Pearson Chi-Square	7.675 <sup>a</sup>	1	.006		
Continuity Correction <sup>b</sup>	6.745	1	.009		
Likelihood Ratio	7.478	1	.006		
Fisher's Exact Test				.009	.005
Linear-by-Linear Association	7.631	1	.006		
N of Valid Cases	177				

a. 0 cells (0.0%) have expected count less than 5. The minimum expected count is 18.00.



 Table 9: Comparison of the prevalence of alveolar antral artery at first molar area

 between male and female

Sex *	prevalence of	artery Cross	tabulation
-------	---------------	--------------	------------

Count

-		prevalence		
		presence	absence	Total
sex	male	26	30	56
	female	29	97	126
Total		55	127	182

Chi-	Square	Tests

			Asymp. Sig.	Exact Sig.	Exact Sig. (1-
	Value	df	(2-sided)	(2-sided)	sided)
Pearson Chi-Square	10.078ª	1	.002		
Continuity Correction <sup>b</sup>	8.998	1	.003		
Likelihood Ratio	9.736	1	.002		
Fisher's Exact Test				.003	.002
Linear-by-Linear Association	10.022	1	.002		
N of Valid Cases	182				

a. 0 cells (0.0%) have expected count less than 5. The minimum expected count is 16.92.

b. Computed only for a 2x2 table



**Table 9:** Comparison of the prevalence of alveolar antral artery at second molar area

 between male and female

Sex \* prevalence of artery Cross tabulation

Count

-		prevalence		
		presence	absence	Total
sex	male	24	32	56
	female	47	79	126
Total		71	111	182

**Chi-Square Tests** 

			Asymp. Sig.	Exact Sig.	Exact Sig.
	Value	df	(2-sided)	(2-sided)	(1-sided)
Pearson Chi-Square	.503ª	1	.478		
Continuity Correction <sup>b</sup>	.297	1	.586		
Likelihood Ratio	.500	1	.479		
Fisher's Exact Test				.513	.292
Linear-by-Linear Association	.500	1	.479		
N of Valid Cases	182				

a. 0 cells (0.0%) have expected count less than 5. The minimum expected count is 21.85.

b. Computed only for a 2x2 table

 Table 9: Comparison of the prevalence of alveolar antral artery of four posterior

 maxillary teeth areas between male and female

Sex \* prevalence of artery Cross tabulation

Count

		prevalence		
		presence	absence	Total
sex	male	87	116	203
	female	121	347	468
Total		208	463	671

Chi-Square rests								
			Asymp. Sig.	Exact Sig.	Exact Sig. (1-			
	Value	df	(2-sided)	(2-sided)	sided)			
Pearson Chi-Square	19.136ª	1	.000					
Continuity Correction <sup>b</sup>	18.349	1	.000	1				
Likelihood Ratio	18.603	1	.000	'				
Fisher's Exact Test				.000	.000			
Linear-by-Linear Association	19.107	1	.000	1 '				

#### **Chi-Square Tests**

a. 0 cells (0.0%) have expected count less than 5. The minimum expected count is 62.93.

671

b. Computed only for a 2x2 table

N of Valid Cases

Unulalungkunn Universitt

 Table 10: Comparison of distance of artery from alveolar crest of four posterior

 maxillary teeth areas

					95% Confidence Interval for Mean			
	N	Mean	Std. Deviation	Std. Error	Lower Bound	Upper Bound	Minimum	Maximum
first premolar	23	24.6187	3.54625	.73944	23.0852	26.1522	17.38	29.39
second premolar	59	20.3519	4.73854	.61691	19.1170	21.5867	9.00	37.08
first molar	55	15.8173	4.09422	.55206	14.7104	16.9241	5.44	24.00
second molar	71	15.9304	3.56528	.42312	15.0865	16.7743	7.12	23.19
Total	208	18.1154	5.04628	.34990	17.4256	18.8052	5.44	37.08

#### Descriptives

### ANOVA

#### artery to alveolar crest

	Sum of Squares	df	Mean Square	F	Sig.
Between Groups	1897.280	3	632.427	38.238	.000
Within Groups	3373.959	204	16.539		
Total	5271.239	207			

### artery to alveolar crest

### Tukey HSD<sup>a,b</sup>

		Subset for alpha = 0.05				
teeth areas	N	1	2	3		
first molar	55	15.8173				
second molar	71	15.9304				
second premolar	59		20.3519			
first premolar	23			24.6187		
Sig.		.999	1.000	1.000		

Means for groups in homogeneous subsets are displayed.

a. Uses Harmonic Mean Sample Size = 43.153.

b. The group sizes are unequal. The harmonic mean of the group sizes

is used. Type I error levels are not guaranteed.

 Table 11: Comparison of distance of alveolar antral artery from alveolar crest at first

 premolar area between dentate and edentulous

Group Statistics							
	type of jaw	N	Mean	Std. Deviation	Std. Error Mean		
artery to alveolar crest	dentate	20	24.7305	3.51201	.78531		
	edentulous	3	23.8733	4.49463	2.59498		

	Independent Samples Test											
Levene's Test for Equality of Variances t-lest for Equality of Means												
							Mean	Std. Error	95% Confidence Interval of the Difference			
		F	Sig.	t	df	Sig. (2-tailed)	Difference	Difference	Lower	Upper		
artery to alveolar crest	Equal variances assumed	.290	.596	.383	21	.706	.85717	2.23949	-3.80012	5.51445		
	Equal variances not assumed			.316	2.381	.777	.85717	2.71120	-9.18993	10.90427		



 Table 11: Comparison of distance of alveolar antral artery from alveolar crest at

 second premolar area between dentate and edentulous

Group Statistics										
type of jaw N Mean Std. Deviation Std. Error Mear										
artery to alveolar crest	dentate	52	20.1808	4.91446	.68151					
	edentulous	7	21.6229	3.10217	1.17251					

	Independent Samples Test												
Levene's Test for Equality of Variances t-test for Equality of Means													
							Mean	Std. Error	95% Confidence Interval of th Difference				
		F	Sig.	t	df	Sig. (2-tailed)	Difference	Difference	Lower	Upper			
artery to alveolar crest	Equal variances assumed	1.800	.185	753	57	.454	-1.44209	1.91490	-5.27661	2.39244			
	Equal variances not assumed			-1.063	10.597	.311	-1.44209	1.35619	-4.44095	1.55678			

 Table 11: Comparison of distance of alveolar antral artery from alveolar crest at first

 molar area between dentate and edentulous

Group Statistics										
	type of jaw	Ν	Mean	Std. Deviation	Std. Error Mean					
artery to alveolar crest	dentate	35	15.9820	4.15515	.70235					
	edntulous	20	15.5290	4.07529	.91126					

Croup Statistics

	Independent Samples Test											
Levene's Test for Equality of Variances Etest for Equality of Means												
							Mean	Std. Error	95% Confidence Interval of Difference			
		F	Sig.	t	df	Sig. (2-tailed)	Difference	Difference	Lower	Upper		
artery to alveolar crest	Equal variances assumed	.024	.877	.392	53	.697	.45300	1.15674	-1.86712	2.77312		
	Equal variances not assumed			.394	40.326	.696	.45300	1.15052	-1.87170	2.77770		



 Table 11: Comparison of distance of alveolar antral artery from alveolar crest at

 second molar area between dentate and edentulous

Group	Statistics

	type of jaw	N	Mean	Std. Deviation	Std. Error Mean					
artery to alveolar crest	dentate	62	15.9979	3.45288	.43852					
	edentulous	9	15.4656	4.47628	1.49209					

	Independent Samples Test												
		Levene's Test for Equality of Variances			t-test for Equality of Means								
							Mean	Std. Error	95% Confidence Interval of t Difference				
		F	Sig.	t	df	Sig. (2-tailed)	Difference	Difference	Lower	Upper			
artery to alveolar crest	Equal variances assumed	.215	.644	.416	69	.679	.53235	1.27934	-2.01987	3.08456			
	Equal variances not assumed			.342	9.432	.740	.53235	1.55520	-2.96132	4.02601			

 Table 11: Comparison of distance of alveolar antral artery from alveolar crest of four

 posterior maxillary teeth areas between dentate and edentulous

	Group Statistics											
	type of jaw	N	Mean	Std. Deviation	Std. Error Mean							
artery to alveolar crest	dentate	169	18.3151	5.06385	.38953							
	edentulous	39	17.2500	4.94003	.79104							

Independent Samples Test												
Levene's Test for Equality of Variances t-test for Equality of Means												
		Mean		Std. Error	95% Confidenc Differ							
		F	Sig.	t	df	Sig. (2-tailed)	Difference	Difference	Lower	Upper		
artery to alveolar crest	Equal variances assumed	.012	.911	1.189	206	.236	1.06509	.89556	70054	2.83072		
	Equal variances not assumed			1.208	57.893	.232	1.06509	.88174	69998	2.83016		



 Table 12: Comparison of distance of alveolar antral artery from maxillary sinus floor

 of four posterior maxillary teeth areas

Descriptives

artery to sinus floor								
					95% Confiden Me			
	N	Mean	Std. Deviation	Std. Error	Lower Bound	Upper Bound	Minimum	Maximum
first premolar	23	11.0839	4.48893	.93601	9.1428	13.0251	2.32	18.25
second premolar	57	8.0061	4.01192	.53139	6.9416	9.0706	.72	19.56
first molar	55	8.2165	4.42776	.59704	7.0196	9.4135	1.50	18.44
second molar	71	7.3899	3.42112	.40601	6.5801	8.1996	1.25	16.94
Total	206	8.1935	4.10987	.28635	7.6290	8.7581	.72	19.56

## ANOVA

artery to sinus floor					
	Sum of Squares	df	Mean Square	F	Sig.
Between Groups	240.038	3	80.013	5.015	.002
Within Groups	3222.620	202	15.954		
Total	3462.658	205			

## artery to sinus floor

Tukey HSD <sup>a,b</sup>									
		Subset for alpha = 0.05							
teeth_areas	N	1	2						
second molar	71	7.3899							
second premolar	57	8.0061							
first molar	55	8.2165							
first premolar	23		11.0839						
Sig.		.773	1.000						

Means for groups in homogeneous subsets are displayed.

a. Uses Harmonic Mean Sample Size = 42.878.

b. The group sizes are unequal. The harmonic mean of the group sizes is used. Type I error levels are not guaranteed.

 Table 13: Comparison of distance of alveolar antral artery from maxillary sinus floor

 at first premolar area between dentate and edentulous

Group Statistics										
	type of jaw	N	Mean	Std. Deviation	Std. Error Mean					
artery to sinus floor	dentate	20	11.3900	4.68754	1.04817					
	edentulous	3	9.0433	2.39352	1.38190					

		Levene's Test for Equality of Variances					t-test for Equality	of Means		
							Mean	95% Confidence Interval o Std. Error Difference		
		F	Sig.	t	df	Sig. (2-tailed)	Difference	Difference	Lower	Upper
artery to sinus floor	Equal variances assumed	2.242	.149	.839	21	.411	2.34667	2.79821	-3.47253	8.16586
	Equal variances not assumed			1.353	4.796	.236	2.34667	1.73444	-2.16947	6.86280

Independent	Samples Test
-------------	--------------

 Table 13: Comparison of distance of alveolar antral artery from maxillary sinus floor

 at second premolar area between dentate and edentulous

Group Statistics										
	type of jaw	N	Mean	Std. Deviation	Std. Error Mean					
artery to sinus floor	dentate	50	7.6978	4.10479	.58051					
	edentulous	7	10.2086	2.48396	.93885					

		Variances		t-test for Equality of Means								
									Mean	Std. Error	95% Confidence Interval of the Difference	
		F	Sig.	t	df	Sig. (2-tailed)	Difference	Difference	Lower	Upper		
artery to sinus floor	Equal variances assumed	2.146	.149	-1.571	55	.122	-2.51077	1.59822	-5.71367	.69213		
	Equal variances not assumed			-2.275	11.263	.043	-2.51077	1.10382	-4.93336	08819		
			2000			2				•		

Independent Samples Test



 Table 13: Comparison of distance of alveolar antral artery from maxillary sinus floor

 at first molar area between dentate and edentulous

Chulalongkorn University

	Group Statistics											
	type of jaw	N	Mean	Std. Deviation	Std. Error Mean							
artery to sius floor	dentate	35	7.6763	4.00866	.67759							
	edntulous	20	9.1620	5.04832	1.12884							

Independent Samples Test												
Levene's Test for Equality of Variances			t-test for Equality of Means									
		-	01-		df	Mean Std. Error Dit		95% Confidence Differ Lower	ence			
		F	Sig.	τ	ar	Sig. (2-tailed)	Difference	Difference	Lower	Upper		
artery to sius floor	Equal variances assumed	2.007	.162	-1.202	53	.235	-1.48571	1.23605	-3.96491	.99349		
	Equal variances not assumed			-1.128	32.780	.267	-1.48571	1.31659	-4.16501	1.19358		

Table 13: Comparison of distance of alveolar antral artery from maxillary sinus floor at second molar area between dentate and edentulous

Group Statistics										
	type of jaw	N	Mean	Std. Deviation	Std. Error Mean					
artery to sinus floor	dentate	62	7.3342	3.30411	.41962					
	edentulous	9	7.7733	4.35638	1.45213					

		Levene's Test for Equality of Variances					t-test for Equality	ofMeans		
							Mean	95% Confidence Interval of th Std. Error Difference		
		F	Sig.	t	df	Sig. (2-tailed)	Difference	Difference	Lower	Upper
artery to sinus floor	Equal variances assumed	1.109	.296	358	69	.722	43914	1.22801	-2.88896	2.01068
	Equal variances not assumed			291	9.383	.778	43914	1.51154	-3.83731	2.95903

Independent Samples Test

		Levene's Test for Equality of Variances		t-test for Equality of Means							
						Mean	Std. Error	95% Confidence Interval of the Difference			
	F	Sig.	t	df	Sig. (2-tailed)	Difference	Difference	Lower	Upper		
artery to sinus floor Equal variances assumed	1.109	.296	358	69	.722	43914	1.22801	-2.88896	2.01068		
Equal variances not assumed			291	9.383	.778	43914	1.51154	-3.83731	2.95903		

Table 13: Comparison of distance of alveolar antral artery from maxillary sinus floor of four posterior maxillary teeth areas between dentate and edentulous

Group Statistics										
	type of jaw	N	Mean	Std. Deviation	Std. Error Mean					
artery to sinus floor	dentate	167	8.0005	4.04863	.31329					
	edentulous	39	9.0203	4.31890	.69158					

	Independent Samples Test											
		Levene's Test Varia	t-test for Equality of Means									
							Mean	95% Confidence li Std. Error Differen		ence		
		F	Sig.	t	df	Sig. (2-tailed)	Difference	Difference	Lower	Upper		
artery to sinus floor	Equal variances assumed	.261	.610	-1.398	204	.163	-1.01978	.72922	-2.45756	.41801		
	Equal variances not assumed			-1.343	54.670	.185	-1.01978	.75923	-2.54152	.50196		

Table 14: Comparison of diameter of alveolar antral artery from maxillary sinus floor of four posterior maxillary teeth areas

diameter of artery								
					95% Confiden Me			
	Ν	Mean	Std. Deviation	Std. Error	Lower Bound	Upper Bound	Minimum	Maximum
first premolar	23	1.1522	.50671	.10566	.9331	1.3713	.58	2.70
second premolar	59	1.0700	.35526	.04625	.9774	1.1626	.50	2.17
first molar	55	1.2716	.40535	.05466	1.1621	1.3812	.64	2.22
second molar	71	1.1058	.40036	.04751	1.0110	1.2005	.50	2.32
Total	208	1.1446	.40757	.02826	1.0889	1.2003	.50	2.70

## ANOVA

diameter of artery					
	Sum of Squares	df	Mean Square	F	Sig.
Between Groups	1.324	3	.441	2.724	.045
Within Groups	33.061	204	.162		
Total	34.386	207			



Table 15: Comparison of diameter of alveolar antral artery at first premolar area between dentate and edentulous

**Group Statistics** 

	type of jaw	N	Mean	Std. Deviation	Std. Error Mean
Diameter of artery	dentate	20	1.2030	.51870	.11599
	edentulous	3	.8133	.26502	.15301

	Independent Samples Test											
Levene's Test for Equality of Variances			test for Equality of Means									
							Mean	Std. Error	95% Confidence Interval of the Difference			
		F	Sig.	t	df	Sig. (2-tailed)	Difference	Difference	Lower	Upper		
Diameter of artery	Equal variances assumed	1.083	.310	1.258	21	.222	.38967	.30964	25427	1.03360		
	Equal variances not assumed			2.030	4.792	.101	.38967	.19200	11039	.88972		

 Table 15: Comparison of diameter of alveolar antral artery at second premolar area

 between dentate and edentulous

Group Statistics										
	type of jaw	N	Mean	Std. Deviation	Std. Error Mean					
diameter of artery	dentate	52	1.0912	.36899	.05117					
	edentulous	7	.9129	.17327	.06549					

	Independent Samples Test												
		Levene's Test Varia	t-test for Equality of Means										
							Mean	95% Confidence Interva Std. Error Difference		ence			
		F	Sig.	l t	df	Sig. (2-tailed)	Difference	Difference	Lower	Upper			
diameter of artery	Equal variances assumed	2.318	.133	1.253	57	.215	.17830	.14233	10672	.46331			
	Equal variances not assumed			2.145	14.908	.049	.17830	.08311	.00105	.35554			



 Table 15: Comparison of diameter of alveolar antral artery at first molar area between

 dentate and edentulous

# หาลงกรณ์มหาวิทยาลัย

Group Statistics										
	type of jaw	N	Mean	Std. Deviation	Std. Error Mean					
diameter of artery	dentate	35	1.2674	.40398	.06829					
	edntulous	20	1.2790	.41814	.09350					

Levene's Test for Equality of Variances			t-test for Equality of Means									
							Mean	95% Confidence Interv Std. Error Difference				
		F	Sig.	t	df	Sig. (2-tailed)	Difference	Difference	Lower	Upper		
diameter of artery	Equal variances assumed	.021	.885	101	53	.920	01157	.11468	24158	.21844		
	Equal variances not assumed			100	38.546	.921	01157	.11578	24585	.22270		

#### Independent Samples Test

 Table 15: Comparison of diameter of alveolar antral artery at second molar area

 between dentate and edentulous

Group Statistics										
	type of jaw	N	Mean	Std. Deviation	Std. Error Mean					
diameter of artery	dentate	62	1.0998	.41722	.05299					
	edentulous	9	1.1467	.27028	.09009					

				heependen	Sumples re						
		Levene's Test Varia		y of t-test for Equality of Means							
							Mean	Mean Std. Error		e interval of the ence	
		F	Sig.	t	df	Sig. (2-tailed)	Difference	Difference	Lower	Upper	
diameter of artery	Equal variances assumed	1.460	.231	326	69	.746	04683	.14373	33356	.23991	
	Equal variances not assumed			448	14.268	.661	04683	.10452	27061	.17695	

Table 15: Comparison of diameter of alveolar antral artery of four posterior maxillary
teeth areas between dentate and edentulous

Group Statistics											
	type of jaw	N	Mean	Std. Deviation	Std. Error Mean						
diameter of artery	dentate	169	1.1441	.41613	.03201						
	edentulous	39	1.1469	.37322	.05976						

	Independent Samples Test													
			t-test for Equality of Means											
		Mean Std. Error		Std. Error	95% Confidence Interval Difference									
		F	Sig.	t	df	Sig. (2-tailed)	Difference	Difference	Lower	Upper				
diameter of artery	Equal variances assumed	.997	.319	039	206	.969	00284	.07258	14593	.14025				
	Equal variances not assumed			042	61.781	.967	00284	.06780	13837	.13269				

Independent Samples Test

 Table 16: Comparison of diameter of alveolar antral artery at first premolar area

 between male and female

	Group Statistics											
	sex	N	Mean	Std. Deviation	Std. Error Mean							
Diameter of artery	male	11	1.2127	.62322	.18791							
	female	12	1.0967	.39165	.11306							

	Independent Samples Test													
		Levene's Test Varia			t-test for Equality of Means									
							Mean	Std. Error	95% Confidence Interval of th Difference					
		F	Sig.	t	df	Sig. (2-tailed)	Difference	Difference	Lower	Upper				
Diameter of artery	Equal variances assumed	1.039	.320	.540	21	.595	.11606	.21500	33106	.56318				
	Equal variances not assumed			.529	16.576	.604	.11606	.21930	34752	.57964				

 Table 16: Comparison of diameter of alveolar antral artery at second premolar area

 between male and female

	Group Statistics											
	sex	N	Mean	Std. Deviation	Std. Error Mean							
diameter of artery	male	26	1.1531	.36454	.07149							
	female	33	1.0045	.33899	.05901							

		Levene's Test Varia		t-test for Equality of Means						
							Mean	Std. Error	95% Confidence Differ	ence
		F	Sig.	t	df	Sig. (2-tailed)	Difference	Difference	Lower	Upper
diameter of artery	Equal variances assumed	.394	.533	1.616	57	.112	.14853	.09189	03548	.33254
	Equal variances not assumed			1.602	51.863	.115	.14853	.09270	03750	.33456

Independent Samples Test

 Table 16: Comparison of diameter of alveolar antral artery at first molar area between

 male and female

	Group Statistics											
	sex	N	Mean	Std. Deviation	Std. Error Mean							
diameter of artery	male	26	1.4373	.40987	.08038							
	female	29	1.1231	.34430	.06394							

	Independent Samples Test												
		Levene's Test Varia		t-test for Equality of Means									
							Mean	Std. Error	95% Confidence Differ	ence			
		F	Sig.	t	df	Sig. (2-tailed)	Difference	Difference	Lower	Upper			
diameter of artery	Equal variances assumed	1.754	.191	3.089	53	.003	.31420	.10173	.11016	.51825			
	Equal variances not assumed			3.059	49.094	.004	.31420	.10271	.10781	.52060			

 Table 16: Comparison of diameter of alveolar antral artery at second molar area

 between male and female

	Group Statistics											
	sex	N	Mean	Std. Deviation	Std. Error Mean							
diameter of artery	male	24	1.3354	.37348	.07624							
	female	47	.9885	.36415	.05312							

			h	ndependent	Samples Te	st				
	for Equality of nces	t-test for Equality of Means								
		F	Sig.		df	Sig. (2-tailed)	Mean Difference	Std. Error Difference	95% Confidence Interval of the Difference Lower Upper	
diameter of artery	Equal variances assumed	.001	.971	3.765	69	.000	.34691	.09215	.16308	.53073
	Equal variances not assumed			3.734	45.401	.001	.34691	.09292	.15981	.53400

**Table 16:** Comparison of diameter of alveolar antral artery of four posterior maxillaryteeth areas between male and female

Group Statistics							
	sex	N	Mean	Std. Deviation	Std. Error Mean		
diameter of artery	male	87	1.2959	.42833	.04592		
	female	121	1.0359	.35574	.03234		

Independent Samples Test										
			's Test for Equality of Variances			t-test for Equality of Means				
						Std. Error	95% Confidence Interval of the Difference			
		F	Sig.	t	df	Sig. (2-tailed)	Difference	Difference	Lower	Upper
diameter of artery	Equal variances assumed	3.411	.066	4.771	206	.000	.25999	.05450	.15255	.36744
	Equal variances not assumed			4.629	163.617	.000	.25999	.05617	.14909	.37090

Table 17: Classification of alveolar antral artery according to position

Type of artery							
					Cumulative		
		Frequency	Percent	Valid Percent	Percent		
Valid	circular	30	4.5	14.4	14.4		
	semicircular	122	18.2	58.7	73.1		
	through	56	8.3	26.9	100.0		
	Total	208	31.0	100.0			
Missing	System	463	69.0				
Total		671	100.0				

 Table 18: Classification of alveolar antral artery according to diameter

Classification of artery					
					Cumulative
		Frequency	Percent	Valid Percent	Percent
Valid	less than 1mm	77	11.5	37.0	37.0
	1 - 2 mm	127	18.9	61.1	98.1
	more than 2mm	4	.6	1.9	100.0
	Total	208	31.0	100.0	
Missing	System	463	69.0		
Total		671	100.0		

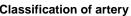



เหาลงกรณ์มหาวิทยาลัย

	Correlations		
		first	second
		measurement	measurement
first measurement	Pearson Correlation	1	.987**
	Sig. (2-tailed)		.000
	Ν	63	63
second measurement	Pearson Correlation	.987**	1
	Sig. (2-tailed)	.000	
	Ν	63	63

\*\*. Correlation is significant at the 0.01 level (2-tailed).



จุฬาลงกรณีมหาวิทยาลัย Chulalongkorn University

# VITA

Name - C Mung San Aung

Nationality – Myanmar

Education and Employee

BDS - Institute of Dental Medicine, Mandalay (1999 to 2005)

Dental Surgeon - Myitkyina General Hospital, Kachin State, Myanmar (2006 to 2013)

MS (Oral and Maxillofacial Surgery) - Chulalongkorn University (2013 to up to now)



จุฬาลงกรณ์มหาวิทยาลัย Chulalongkorn University