# THE OVERALL ESTHETIC ASSESSMENT OF ANTERIOR SINGLE-TOOTH IMPLANT RESTORATION USING ESTHETIC SUSTAINABLE CRITERIA IN 5-YEAR CLINICAL CROSS-SECTIONAL STUDY



A Thesis Submitted in Partial Fulfillment of the Requirements for the Degree of Master of Science in Esthetic Restorative and Implant Dentistry Common Course FACULTY OF DENTISTRY Chulalongkorn University Academic Year 2020 Copyright of Chulalongkorn University การประเมินความสวยงามโดยรวมของงานบูรณะพันด้วยรากเทียมบริเวณพันหน้าแบบหนึ่งซี่โดยการ ใช้เกณฑ์ความสวยงามอย่างยั่งยืน โดยการศึกษาผลทางคลินิก ณ เวลา 5 ปี หลังการใส่รากพันเทียม



วิทยานิพนธ์นี้เป็นส่วนหนึ่งของการศึกษาตามหลักสูตรปริญญาวิทยาศาสตรมหาบัณฑิต สาขาวิชาทันตกรรมบูรณะเพื่อความสวยงามและทันตกรรมรากเทียม ไม่สังกัดภาควิชา/เทียบเท่า คณะทันตแพทยศาสตร์ จุฬาลงกรณ์มหาวิทยาลัย ปีการศึกษา 2563 ลิขสิทธิ์ของจุฬาลงกรณ์มหาวิทยาลัย

Thesis Title	THE OVERALL ESTHETIC ASSESSMENT OF ANTERIOR SINGLE-
	TOOTH IMPLANT RESTORATION USING ESTHETIC
	SUSTAINABLE CRITERIA IN 5-YEAR CLINICAL CROSS-
	SECTIONAL STUDY
Ву	Miss Tharitsawan Sangprasertkul
Field of Study	Esthetic Restorative and Implant Dentistry
Thesis Advisor	Associate Professor PRAVEJ SERICHETAPHONGSE, D.D.S., M.S.
Thesis Co Adviso	or Associate Professor ATIPHAN PIMKHAOKHAM, D.D.S., M.S.,
	Ph.D.
	WAREERATN CHENGPRAPAKORN, D.D.S., M.S., Ph.D.
Accept	ted by the FACULTY OF DENTISTRY, Chulalongkorn University in Partial
	ne Requirement for the Master of Science
	Dean of the FACULTY OF DENTISTRY
	(Associate Professor Pornchai Jansisyanont, D.D.S., M.S.,
	Ph.D.)
THESIS COMMIT	TEE
	Chairman
	(Professor MANSUANG ARKSORNNUKIT, D.D.S., M.S., Ph.D.)
	Thesis Advisor
	(Associate Professor PRAVEJ SERICHETAPHONGSE, D.D.S., M.S.)
	Thesis Co-Advisor
	(Associate Professor ATIPHAN PIMKHAOKHAM, D.D.S., M.S.,
	Ph.D.)
	Thesis Co-Advisor
	(WAREERATN CHENGPRAPAKORN, D.D.S., M.S., Ph.D.)
	External Examiner
	(Associate Professor Pattapon Asvanund, D.D.S., M.S., Ph.D.)

ธฤษวรรณ แสงประเสริฐกุล : การประเมินความสวยงามโดยรวมของงานบูรณะฟันด้วยรากเทียมบริเวณฟันหน้าแบบหนึ่งชี่โดย การใช้เกณฑ์ความสวยงามอย่างยั่งยืน โดยการศึกษาผลทางคลินิก ณ เวลา 5 ปี หลังการใส่รากฟันเทียม . ( THE OVERALL ESTHETIC ASSESSMENT OF ANTERIOR SINGLE-TOOTH IMPLANT RESTORATION USING ESTHETIC SUSTAINABLE CRITERIA IN 5-YEAR CLINICAL CROSS-SECTIONAL STUDY ) อ.ที่ปรึกษาหลัก : รศ. ทพ.ประเวศ เสรีเซษฐพงษ์, อ.ที่ปรึกษา ร่วม : รศ. ทพ. ดร.อาทิพันธุ์ พิมพ์ขาวขำ,ทพญ. ดร.วรีย์รัตน์ เจิ่งประภากร

วัตถุประสงค์: เพื่อเปรียบเทียบคะแนนความสวยงามโดยรวมของรากเทียมโดยใช้เกณฑ์ความสวยงามอย่างยั่งยืนระหว่างหลักยึด รากเทียมชนิดไทเทเนียม เซอร์โคเนีย และโลหะผสมทอง โดยการศึกษาผลทางคลินิก ณ เวลา 5 ปี หลังการใส่รากฟันเทียม

วัสดุและวิธีการทดลอง: การศึกษาแบบตัดขวางโดยทำการเรียกคนไข้ที่ทำการปักรากเทียมบริเวณฟันหน้าบนแบบหนึ่งซี่จำนวน 24 คน โดยแบ่งเป็น 8 คนต่อหลักยึดหนึ่งชนิด มาตรวจลักษณะเนื้อเยื่อรอบรากเทียม คราบจุลินทรีย์ การอักเสบ ระดับร่องลึกปริทันต์ และ ประเมินความสวยงามโดยรวมโดยใช้เกณฑ์ความสวยงามอย่างยั่งยืน ซึ่งสามารถแบ่งได้เป็น คะแนนความสวยงามของเหงือก ครอบฟัน และ คุณภาพของกระดูกที่รองรับรากเทียม นอกจากนี้ทำการเปรียบเทียบความหนาและความสูงเฉลี่ยของกระดูกด้านริมฝีปากที่รองรับรากเทียม ณ เวลา 0-2 ปี และ 5 ปี ภายหลังใส่ครอบฟันบนรากเทียมสำเร็จ

ผลการศึกษา: หลักยึดบนรากเทียมแต่ละชนิดมีคราบจุลินทรีย์ การอักเสบของเนื้อเยื่อรอบรากเทียมและระดับร่องลึกปริทันต์ไม่ แตกต่างกันอย่างมีนัยสำคัญ และให้ผลคะแนนความสวยงามอย่างยั่งยืน ได้แก่ คะแนนความสวยงามของเหงือก ครอบฟัน และคุณภาพของ กระดูกรอบรากเทียมไม่แตกต่างกันอย่างมีนัยสำคัญ อย่างไรก็ตามพบว่าเส้นแกนรากเทียมของหลักยึดชนิดเซอร์โคเนียได้รับคะแนนสูงกว่าหลัก ยึดไทเทเนียมอย่างมีนัยสำคัญ โดยเป็นเส้นแกนรากเทียมที่ออกจากปุ่มคอฟัน นอกจากนี้เมื่อเปรียบเทียบความหนาและความสูงเฉลี่ยของ กระดูกด้านริมฝีปากที่รองรับรากเทียม ณ เวลา 0-2 ปี และ 5 ปี หลังใส่ครอบฟัน พบว่าความหนาเฉลี่ยของกระดูกด้านริมฝีปากที่รองรับรากเทียมของหลักยึดเซอร์ เทียมของหลักยึดไทเทเนียมและเซอร์โคเนียลดลงอย่างมีนัยสำคัญ และความสูงเฉลี่ยของกระดูกด้านริมฝีปากที่รองรับรากเทียมของหลักยึดเซอร์ โคเนียและโลหะผสมทองลดลงอย่างมีนัยสำคัญ

สรุป: ภายใต้ข้อจำกัดของการศึกษาแบบตัดขวาง พบว่า ไม่มีความแตกต่างอย่างมีนัยสำคัญระหว่างหลักยึดสามชนิดในแง่คราบ จุลินทรีย์ การอักเสบของเนื้อเยื่อรอบรากเทียม ระดับร่องลึกปริทันต์และคะแนนความสวยงามโดยรวมในแง่ของเหงือกและครอบฟัน อย่างไรก็ ตามการเปรียบเทียบการเปลี่ยนแปลงของความหนาและความสูงของกระดูกด้านริมฝีปากยังไม่สามารถสรุปได้ชัดเจน เนื่องจากภาพเอกซเรย์ ของกระดูก ณ เวลา 0-2 ปี ของแต่ละหลักยึดมีจำนวนไม่เท่ากัน จึงแนะนำทำการศึกษาเพิ่มเติมต่อไป

# จุฬาลงกรณ์มหาวิทยาลัย Chulalongkorn University

สาขาวิชา	ทันตกรรมบูรณะเพื่อความสวยงามและทันตก	ลายมือชื่อนิสิต
	รรมรากเทียม	
ปีการศึกษา	2563	ลายมือชื่อ อ.ที่ปรึกษาหลัก
		ลายมือชื่อ อ.ที่ปรึกษาร่วม
		ลายมือชื่อ อ.ที่ปรึกษาร่วม

# # 6075814632 : MAJOR ESTHETIC RESTORATIVE AND IMPLANT DENTISTRY

KEYWORD: dental implant abutment, esthetic evaluation

Tharitsawan Sangprasertkul : THE OVERALL ESTHETIC ASSESSMENT OF ANTERIOR SINGLE-TOOTH IMPLANT RESTORATION USING ESTHETIC SUSTAINABLE CRITERIA IN 5-YEAR CLINICAL CROSS-SECTIONAL STUDY . Advisor: Assoc. Prof. PRAVEJ SERICHETAPHONGSE, D.D.S., M.S. Co-advisor: Assoc. Prof. ATIPHAN PIMKHAOKHAM, D.D.S., M.S., Ph.D., WAREERATN CHENGPRAPAKORN, D.D.S., M.S., Ph.D.

Objective: To compare the esthetic score (using the Esthetic Sustainable Criteria) among titanium, zirconia and gold alloy abutments of single tooth implant in 5 years follow up.

Mateirals and Methods: 24 patients who were treated with single anterior implant at Faculty of Dentistry, Chulalongkorn University were recruited. There were 8 patients for each abutment material. Demographic data, biological parameters such as modified plaque index (mPI), modified sulcus bleeding index (mSBI), probing depth (PD), radiographic images (Periapical films and CBCT images) were collected. The esthetic score (gingival, prosthodontic and bone score) was evaluated according to the Esthetic Sustainable Criteria. The mean difference of modified sulcus bleeding index, gingival score, prosthodontic score and bone score were analysed by Kruskal-Wallis. While the mean differences of labial bone thickness, labial bone height, the distance from implant platform to the first bone-implant contact (DIB), pocket depth were compared by One-Way ANOVA. Furthermore, the comparison of labial bone thickness and height between 0-2 years and 5 years were analyzed by paired t-test, which 0.05 was the significant level.

Results: All abutment materials showed similar modified plaque index (mPI), modified sulcus bleeding index (mSBI), mean of probing depth (PD) and esthetic score (gingival, prosthodontic and bone score). Moreover, zirconia abutment illustrated better implant axis score than titanium abutment significantly. Furthermore, labial bone thickness was significantly reduced from 0-2 years to 5 years in titanium and zirconia abutments. And labial bone height was also shown to be significantly decreased in zirconia and gold alloy groups.

Conclusion: Within the limitations of this study, these three abutment materials showed the similar acceptable status for periodontal parameters such as modified plaque index, modified sulcus bleeding index, probing depth, esthetic score in term of peri-implant soft tissue and prosthesis during 5 years follow up period. However, the comparison of labial bone thickness and height alterations among abutment materials could not be concluded. Because the number of CBCT images at 0-2 years in each abutment group was not equal. It was suggested that more study with a larger sample size should be conducted.

Field of Study:

Academic Year:

Esthetic Restorative and Implant Dentistry 2020 Student's Signature .....

Advisor's Signature ..... Co-advisor's Signature ..... Co-advisor's Signature .....

### ACKNOWLEDGEMENTS

The dissertation on "THE OVERALL ESTHETIC ASSESSMENT OF ANTERIOR SINGLE-TOOTH IMPLANT RESTORATION USING ESTHETIC SUSTAINABLE CRITERIA IN 5-YEAR CLINICAL CROSS-SECTIONAL STUDY" has been given to me as part of the curriculum in Master degree of Esthetic Restoratives and Implant Dentistry Program.

I would like to thank a number of people for their help and support during the production of this thesis. Thank you to my supervisor, Assoc. Prof. Pravej Serichetaphongse for your patience, guidance, and support. I have benefited greatly from your wealth of knowledge. I am extremely grateful that you took me on as a student and continued to have faith in me over the years. Moreover, I would like be grateful to my two co-advisors, Assoc. Prof. Atiphan Pimkhaokham, Ph.D. who gave me helpful information and Wareeratn Chengprapakorn, Ph.D. who always supported me. Her encouraging words and thoughtful, detailed feedback have been very important to me.

I would also like to express my sincere to thank to the members of Thesis Supervisory Committee, Prof. Mansuang Arksornnukit, Ph.D. and Assoc. Prof. Pattapon Asvanund, Ph.D. who share expertise, sincere and priceless knowledge to me.

My sincere thank goes to all professors and staffs at radiology department for their valuable suggestions, ever encouraging and motivating guidance.

I am also thankful to all patients and all beloved dental staffs in this program for assisting and co-operating me to prepare research material for using in the experiment. Without them, this research could not be possible.

Most importantly, I am grateful for my family's unconditional, unequivocal, and loving support.

Tharitsawan Sangprasertkul

# TABLE OF CONTENTS

	Page
ABSTRACT (THAI)	iii
ABSTRACT (ENGLISH)	iv
ACKNOWLEDGEMENTS	V
TABLE OF CONTENTS	vi
LIST OF TABLES	viii
LIST OF FIGURES	
Chapter I INTRODUCTION	1
Rationale and Significance of the Problem	1
Research Questions	
Research Objectives	3
Hypotheses	4
Null hypothesis	4
Alternative hypothesis	4
Conceptual Framework	4
Expected Benefit of the Study	5
CHAPTER II REVIEW OF LITERATURES	6
Implant abutment material	6
Esthetic index for anterior maxillary implant-support restorations	9
1. Pink and white esthetic score	9
2. Esthetic Sustainable Criteria (ESC)	12
2.1 Gingival score	

2.2 Prosthodontic score	
2.3 Bone score	
CHAPTER III MATERIALS AND METHODS	26
Research design	
Research methodology	
Participants	
Examiner	27
History taking from treatment record	
Intraoral examination	
Esthetic Sustainable criteria	
Part I Gingival score	
Part II Prosthodontic score	
Part III Bone score	
Statistical analysis	
CHAPTER IV RESULTS	
CHAPTER V DISCUSSION AND CONCLUSION	
CHULALONGKORN UNIVERSITY Discussion	50
Limitation and suggested further studies	
Conclusion	
REFERENCES	
APPENDIX	67
VITA	70

# LIST OF TABLES

P	age
Table 1 Pink and White esthetic score	. 11
Table 2 Summary of gingival score of Esthetic Sustainable Criteria	. 15
Table 3 Summary of prosthodontic score of Esthetic Sustainable Criteria	. 18
Table 4 Summary of bone score of Esthetic Sustainable Criteria	. 24
Table 5 Modified plaque index (mPI)	. 28
Table 6 Modified sulcus bleeding index (mSBI)	. 29
Table 7 Demographic data, Implant system and detail of treatment	.41
Table 8 Modified plaque index (mPI), modified sulcus bleeding index (mSBI) and	
probing depth	. 43
Table 9 Comparison of gingival, prosthodontic and bone score among different	
abutment materials	. 46
Table 10 Implant axis	. 47
Table 11 The actual bone dimension	. 47
Table 12 The comparison of the labial bone thickness between 0-2 years and 5	
years of each abutment	. 48
Table 13 The comparison of the labial bone height between 0-2 years and 5 yea	rs
of each abutment	. 48
Table 14 Bone augmentation technique of each abutment materials	. 59

# LIST OF FIGURES

	Page	2
Figure 1 C	Conceptual framework	1
Figure 2V	ariables in the pink and white esthetic score10	С
Figure 3 R	Research methodology	5
Figure 4 A	djustment of CBCT image in sagittal view35	5
Figure 5 N	Neasurement of labial bone thickness and height from CBCT image (pink	
arrow)		5
Figure 6 N	Neasurement of the distance from implant platform (yellow line) to the	
first bone-i	implant contact (blue arrow)	7



#### Chapter I INTRODUCTION

#### Rationale and Significance of the Problem

Dental implant has been widely used due to its high success rate. Dental

implant showed acceptable high success rate in many studies. Clinical study showed

90-95% success rate of single-tooth implant in anterior maxilla (1, 2). In anterior maxilla,

esthetic outcome of dental implant is as important as its function. In order to evaluate

the quality of anterior single implant in term of esthetic, many considerable factors

should be qualified in long term usablility such as condition of prosthesis, peri-implant

soft tissue stability and bone foundation.

Regarding soft tissue and crown condition, pink and white esthetic score

(PES/WES), proposed by Belser et al (3), is well known objective index to evaluate

esthetic outcome of single tooth implant (4, 5) and inclusively covered both peri-

implant soft tissue and prosthetic component. However, this criteria fails to thoroughly

show charecteristic of bone foundation. Rokn and colleagues reported soft tissue

stability around anterior maxillary single tooth implant in long term 12 years follow

up. They found that pink esthetic score was statistically significant decreased over the following 12 years. But majority of implants still presented as acceptable and almost perfect soft tissue outcome. Inadequate bone support was one of the risk factor that effected soft tissue stability from this study (6). The Esthetic Sustaiable Criteria (ESC) is a new modified objective index that realize the significant of bone parameter and provide dentist in more detail of bone quality (7). All of gingiva, prosthodontic and bone parameters are evaluated in this criteria. Although, this criteria shows more accurate parameters, it still need the long term clinical study. For long term success in implant restoration, there are multifactorial factors to promote successful esthetic outcomes. Abutment materials possible influence the soft tissue stability around implant. Transmucosal zone of the peri-implant soft tissue is

critical area for emergence profile of abutment contour. The biocompatibility of

material is a significant factor in this particular transmucosal area (8). Various materials

such as titanium, zirconia and gold alloy have been used as implant abutment

material. Each material shows different advantages and disadvantages on peri implant

soft tissue response. Previous studies showed different outcome in term of histological

analysis, soft tissue parameters and marginal bone loss (9-11).

In order to clarify the long term effect of abutment materials, the Esthetic

Sustaiable Criteria is used to evaluate all soft tissue, prosthesis and bone support

around each abutment implant. Therefore, the objective of this study is to evaluate

and compare soft tissue, prosthesis and bone support of anterior single tooth implant

using different abutment material in a cross-sectional study.

### **Research Questions**

Are there any difference in the gingival, prosthodontic and bone score (using

Esthetic Sustainable Criteria) among different abutment materials?

# Chulalongkorn University

### **Research Objectives**

To compare the gingival, prosthodontic and bone score (using Esthetic

Sustainable Criteria) among different abutment materials of single tooth implant in 5

years follow up.

#### Hypotheses

Null hypothesis

There are no difference in the gingival, prosthodontic and bone score (using

Esthetic Sustainable Criteria) in different abutment materials.

Alternative hypothesis

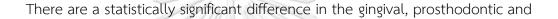

bone score (using Esthetic Sustainable Criteria) in different abutment materials.

### **Conceptual Framework**

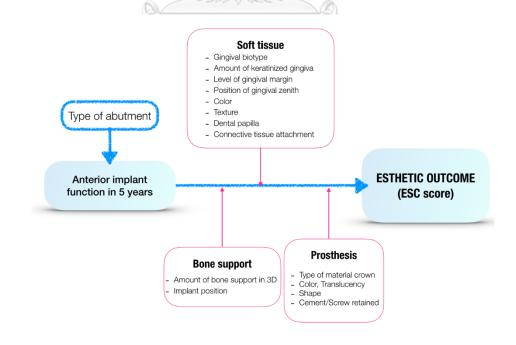

Figure 1 Conceptual framework

# Expected Benefit of the Study

All gingival, prosthodontic and bone score from different abutment materials will be compared. And provide useful information for abutment selection in anterior esthetic zone.



#### CHAPTER II REVIEW OF LITERATURES

Loss of teeth is one of major dental problem that patient concern about. Many treatment options for replace missing teeth such as removable partial denture, fix partial denture and dental implant are presented. Dental implant has been become well known treatment nowadays. It has been developed in decades in term of surface characteristic, thread design and its ability of osteointegration. Moreover, dental implant also showed acceptable high success rate in many studies. It was reported that the success and survival rate of single tooth implant reached to 95% (1, 2). Nowadays, the function of implant itself is not only the most essential issue that dentist should be aware about. But esthetic appearance also plays significant role too.

this study, review literature will focus on the implant abutment material.

### Implant abutment material

Abutment material is another factor that influence the soft tissue stability

around implant. Transmucosal part of the peri-implant soft tissue was critical area for

emergence profile of abutment contour. The biocompatibility of material play significant role in this transmucosal part (8). Various materials have been used as implant abutment and show different outcome on peri implant soft tissue response.

Titanium has been used as implant abutment for decades due to its strength

and biocompatibility to soft tissue. It is considered as a gold standard abutment

because of high success rate and its properties (12, 13). However, titanium abutment

in anterior region possibly showed greyish color of soft tissue around implant and

effect to esthetic outcome (14). Recently, either coated titanium abutment with nitride

or anodized with chemico-electrical discharge made yellow gold color for titanium and

enhanced pink color at transmucosal zone. However, this color interfered ceramic

color of Glass restoration such as Emax.

Zirconia has been introduced as abutment recently with prefabricated and

customized design. Due to its white color, zirconia abutment is a better choice for thin

biotype patient. Zirconia abutment is recommended for high translucent ceramic

restoration. Moreover, it was reported that zirconia showed good biocompatibility to

soft tissue and lower plaque accumulation (15). However, zirconia abutment was

reported for abutment fracture (16) especially in small diameter of dental implant.

Gold alloy abutment has been used as implant abutment by customized

casting technique for decades. The emergence profile of abutment can be designed

and fabricated to fit to gingival contour of each patient. Abutment contour is designed

to maintain gingival architecture. Furthermore, because of the yellow color of gold is

a complementary color with pink, this abutment enhance warm soft tissue color (10).

However, the biocompatibility of gold alloy is still controversy. Sampatanukul et al,

compared inflammatory number cell response of human tissue around different

implant material over 8 weeks follow up. They reported that the area of inflammation

and amount of inflammation cells were higher found in the soft tissue around the gold

alloy abutments than titanium and zirconia abutments. Gold alloy showed the worst

epithelium attachment compare to titanium and zirconia (9). However, one animal

study showed different result in histological analysis. There was no significant

difference of epithelium attachment length between titanium and gold abutment in

dogs over 6 months follow up (8).

#### Esthetic index for anterior maxillary implant-support restorations

To evaluate esthetic result, there are various methods reported. Overall,

Esthetic outcome can be easily grouped by subjective and objective method.

Subjective method is personal satisfaction. The score from each patient cannot

compare with another patient's score. Patient interview and questionaire are usually

used to evaluated subjective outcome. Moreover, it also provided patient's quality of

life after function. Whereas, objective method is a certain index contained significant

prerequisites that good quality of anterior implant should be present. There are various

index that was proposed to determined esthetic outcome.

1. Pink and white esthetic score

Pink and white esthetic score was proposed by Belser at al(3). This index

combined pink esthetic score with restorative evaluation. It was proven that pink

esthetic score was both high inter-rater reliability and intra-rater reproducibility (17).

So, it was well known and universal widely used to evaluate esthetic outcome.

Implants were evaluated by intraoral photographs and study models.

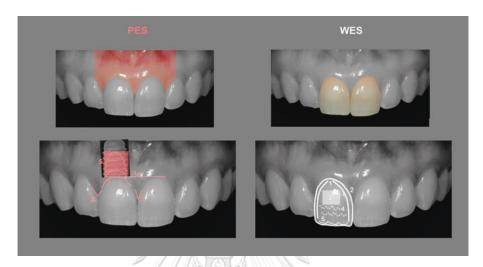

Figure 2 Variables in the pink and white esthetic score



Variables	Score				
Variables	0	1	2		
Pink esthetic score (PES)					
Mesial papilla	Absent	Incomplete	Complete		
Distal papilla	Absent	Incomplete	Complete		
Curvature of facial mucosa	Major	Minor	No		
	Discrepancy	Discrepancy	Discrepancy		
Level of facial mucosa	Major	Minor	No		
	Discrepancy	Discrepancy	Discrepancy		
Root convexity/	Major	Minor	No		
soft tissue color	Discrepancy				
and texture	Discrepancy	Discrepancy	Discrepancy		
Maximum score of PES		10			
Wł	nite esthetic score	e (WES)			
Tooth form	Major	Minor	No		
	Discrepancy	Discrepancy	Discrepancy		
Tooth volume/outline	Major	Minor	No		
	Discrepancy	Discrepancy	Discrepancy		
Color (hue/value)	Major	Minor	No		
	Discrepancy	Discrepancy	Discrepancy		
Surface texture	Major	Minor	No		
	Discrepancy	Discrepancy	Discrepancy		
Translucancy	Major	Minor	No		
Translucency	Discrepancy	Discrepancy	Discrepancy		
Maximum score of WES	10				

The maximum total score is 20. Excellent overall esthetic outcome is accepted

if score is 17 or above. In addition, if score is less than 12 which means less favorable

outcome and unacceptable clinical threshold (3).

2. Esthetic Sustainable Criteria (ESC)

Bone foundation is also important factor to support soft tissue stability. It

should be another consideration for successful of single tooth implant at anterior

maxilla. Esthetic sustainable criteria is proposed Komutpol et al, 2017. The objective

of this criteria is to combine this invisible part which is underlining bone support with

visible parts which are soft tissue and restoration (7). This system is a modified objective

criteria from pink and white esthetic score. So, this criteria composes of 3 main

parameters, which are gingival score, prosthodontic score, bone foundation score. The

score of 2, 1, or 0 is assigned in each variables.

2.1 Gingival score

Gingival assessment is done by 7 variables which are mesial papilla, distal

papilla, soft tissue level, soft tissue contour, labial soft tissue convexity, soft tissue

color and soft tissue texture. In detail, all variables are similar to pink esthetic score

index but this assessment provides more detail of soft tissue.

Dental papilla is observed both mesial and distal side compared to adjacent

tooth. Score 2 means papilla capable fill all of gap. While incomplete papilla fill is

score 1. And score 0 means loss of papilla.

Soft tissue level is the position of the gingival zenith that should be same level

with contralateral tooth. Score 2 means that implant gingival zenith equal to

contralateral tooth or the difference is less than 1 mm. Score 1 implies that the

discrepancy is between 1-2 mm. While score 0 means that the distance is more than

2 mm.

# จุฬาลงกรณ์มหาวิทยาลัย Chulalongkorn University

Soft tissue contour is contour line of gingival margin at buccal side. Symmetrical

gingival margin compared to contralateral tooth is scored to 2. While score 1 is slightly

detected unsymmetrical curve. And score 0 is apparent unsymmetrical curve of free

gingival margin.

labial soft tissue convexity is soft tissue contour in occlusal view when compare

to adjacent teeth. Score 2 is harmonious contour of soft tissue. Score 1 is slightly

different of soft tissue harmony. While score 0 is no harmony of soft tissue.

Soft tissue color is determined by compare it with adjacent tooth. Score 2

means that the color of implant site similar to adjacent soft tissue. Score 1 interprets

that the difference of soft tissue color is moderate. Score 0 is obvious mismatch of

soft tissue color.

soft tissue texture is compared with adjacent tooth. Score 2 would be given if

the texture is the same with adjacent tooth. Score 1 means that a moderate difference

of soft tissue texture is found. While score 0 is clearly obvious difference.

# **CHULALONGKORN UNIVERSITY**

Variables	Poforonco	Score			
variables	Reference	0	1	2	
1. Mesial papilla	Adjacent tooth	Absent	Incomplete	Complete	
2. Distal papilla	Adjacent tooth	Absent	Incomplete	Complete	
3. Soft tissue level	Contralateral tooth	Discrepancy > 2 mm	Discrepancy 1-2 mm	Discrepancy < 1 mm	
4. Soft tissue contour	Contralateral tooth	Asymmetry	Slightly Symmetry	Symmetry	
5. Soft tissue convexity	Adjacent tooth	No harmony	Slightly harmony	Harmony	
6. Soft tissue color	Adjacent tooth	Obvious Difference	Moderate Difference	No difference	
7. Texture	Adjacent tooth	Obvious difference	Moderate difference	No difference	
Maximum gingival score			14		

Table 2 Summary of gingival score of Esthetic Sustainable Criteria

### 2.2 Prosthodontic score

Restorative assessment consists of 6 parameters, which are tooth shape or

outline, tooth form, labial contour, color, texture, translucency and characteristics.

These variables can examined by both photograph and cast model.

Tooth shape or outline is outer border of tooth. Perfect restoration should be the same shape as contralateral tooth and would be given as score 2. While score 1 is restoration that moderate difference of tooth shape is presented. And score 0 is obviously different tooth shape.

Tooth form is the prosthodontic line angle that should be the same line angle with contralateral tooth and would be given as score 2. Score 1 is restoration that moderate difference of tooth form is presented. And score 0 is obviously different tooth form.

Labial contour of restoration is compared with contralateral tooth in both

vertical and horizontal direction. A study model is used to exam both side. Score 2

## Chulalongkorn University

means that restoration shows the same contour in both directions. Score 1 is

restoration that slightly different labial tooth contour is presented. And score 0 is

obviously different labial tooth contour.

Color of restoration is evaluated by using intraoral photograph. Score 2 means

that the color restoration and contralateral tooth are the same. Score 1 is slightly

different restoration color from control. And score 0 is obviously different restoration color.

Texture of restoration is compared with contralateral tooth. Score 2 means that the texture of restoration and contralateral tooth are the same. Score 1 is slightly different restoration texture from control. And score 0 is obviously different restoration

texture.

Translucency and characteristics of restoration are evaluated by using intraoral

photograph and compared with contralateral tooth. Score 2 means that the

translucency and characteristics of restoration and contralateral tooth are the same.

Score 1 is slightly different translucency and characteristics from control. And score 0

## Chulalongkorn University

is obviously different translucency and characteristics.

Variables	Reference	Score			
variables		0	1	2	
1. Tooth shape/outline	Contralateral tooth	Obvious unidentical	Slightly unidentical	Identical	
2. Tooth form	Contralateral tooth	Obvious unidentical	Slightly unidentical	Identical	
3. Labial contour	Contralateral tooth	Obvious unidentical	Slightly unidentical	Identical	
4. Color	Contralateral tooth	Obvious unidentical	Slightly unidentical	Identical	
5. Texture	Contralateral tooth	Obvious unidentical	Slightly unidentical	Identical	
6. Translucency and characteristic	Contralateral tooth	Obvious unidentical	Slightly unidentical	Identical	
Maximum prosthodontic score 12					

Table 3 Summary of prosthodontic score of Esthetic Sustainable Criteria

### 2.3 Bone score

Bone support is assessed by both periapical film and dental CBCT. Six

parameters are evaluated, which are labial bone thickness, labial bone height, distance

from base of contact point to bone (DCB) at mesial side, distance of contact point to

contact (DIB), implant position in 3 dimension (mesiodistal, orofacial, apicocoronal), and implant axis. The distance from base of contact point to bone (DCB) and the distance from implant platform to the first visible bone-implant contact (DIB) are measured by periapical radiograph. While the others are done by CBCT images

bone (DCB) at distal, distance from implant platform to the first visible bone-implant

evaluation.

Labial bone thickness is calculated from implant platform surface to outer

cortex of labial bone. Score 2 would be given when the distance is more than 2 mm.

While score 1 would be given when the distance is between 1 to 2 mm. And score 0

would be given when the distance is less than 1 mm or dehiscence is found.

# Chulalongkorn University

Labial bone height is determined from the implant platform to the highest

point of labial wall. This parameter can be both positive value and negative value. If

the peak of labial bone is higher than implant platform, positive value is given. While

negative score means the peak of labial is below implant platform. In conclusion, the

score 2 would be given if labial bone height is more than 0 mm. Score 1 means that

the height is more than -2 mm but less than or equal to 0 mm. Score 0 means that the height is less than -2 mm.

Distance from base of contact point to bone or DCB is measured by long cone paralleling technique. XCP is recommended to use in order to ensure parallel of the film. Ligature wire size 0.1 mm is used to ligate at both mesial and distal contact. Score 2 is given if the distance is less than 5 mm. While score 1 is given if the distance is between 5-7 mm. And score 0 is given if the distance is more than 7 mm. Distance

must be measure separately between mesial and distal.

Distance from implant platform to the first bone-implant contact or DIB is also

used periapical radiograph. DIB is derived from the average distance from mesial and

## **Chulalongkorn University**

distal aspect. This parameter can be both positive value and negative value. If the

first bone-implant contact position is higher than implant platform, positive value is

given. While negative score means the first bone-implant contact position is lower

than implant platform. DIB was derived from the average distance from mesial and

distal aspect. Score 2 is given if the distance is more than -0.6 mm. Score 1 is given if

the distance is between -0.6 mm to -2.5 mm. And score 0 is given if the distance is

less than -2.5 mm.

All distance from periapical radiograph is calibrated with actual implant length

in order to assure the distance.

Implant position is considered in 3 dimension by using dental CBCT. Score 2 is

given if implant is located in all 3 dimensions. While score 1 is given if position of

implant is corrected only 2 dimensions. And score 1 is given if implant position is

corrected only 1 dimension or wrong in all 3 dimensions.

In mesiodistal direction, implant should be placed at least 1.5 mm. away from

adjacent tooth. The distance is measured from the surface of implant platform to

adjacent tooth in cross-sectional view. Correct implant should be placed correctly in

both mesial and distal part. If distance is less than 1.5 mm only 1 side, implant

immediately considered to wrong position in mesiodistal view.

In buccolingual direction, implant position is determined by distance between

labial surface of single tooth implant to the imaginary line. Imaginary line is the curve

that touches the labial surface of 4 adjacent teeth of anterior maxilla in occlusal view.

Correct position is considered if the distance is showed in range of 2-3 mm. In contrast,

if the distance is more than 3 mm or less than 2 mm, implant position is considered

to wrong position in buccolingual view.

In Apicocoronal direction, implant position is measured by distance between

implant platform to the imaginary line which is level of contralateral CEJ. Correct

implant platform should be below this line 3-4 mm. However, if distance is less than

3 or more than 4 mm, wrong position of implant in apicocoronal view is given.

Taken together in 3 dimension, score 2 is given when implant position must be

corrected in all dimension above. Score 1 is given if implant position is corrected only

## Chulalongkorn University

2 dimension. In the other hand, score 0 means that implant position is corrected only

1 direction or wrong in all directions.

Implant axis is evaluated in sagital view. Imaginary line is drew cross in the

middle of implant. If this line pass through cingulum area, implant axis is called

cingulum position. On the other hand, incisal and labial position is given if the imaginary

line is pass through incisal or labial area. Score 2 is considered when cingulum position is presented with no fenestration. While score 1 means that incisal position is found without fenestration. And score 0 means that labial position is shown. In addition, if there is any fenestration, score 0 will be given definitely.



Variables	Reference	Score		
Variables	helefence	0	1	2
1. Labial bone thickness	Implant platform	<1	1-2	>2
2. Labial bone height	Implant platform	< -2	Between 0 to -2 mm	>0
3. DCB: Mesial	Distance between base of contact point to the connecting line of bone contact to adjacent root	>7	5-7	<5
4. DCB: Distal	Distance between base of contact point to the connecting line of bone contact to adjacent root	>7	5-7	<5
5. DIB: Mesial and distal	Distance between implant platform to the first bone-to implant contact	la electrication of the second	Between -0.6 to -2.5 mm	>-0.6
6. Implant	Mesiodistal, orofacial, and	Number of correct dimension		imension
position	apicocoronal position correction	1 or 0	2	3
		Fenestration		
7. Implant axis	Midsagittal view for the position	Yes	No	No
	and move plane for observing a sign fenestration	Implant axis		
		Labial	Incisal	Cingulum
Maximum bone score	14	14		

Table 4 Summary of bone score of Esthetic Sustainable Criteria

Komutpol et al, applied this Esthetic Sustaiable Criteria to evaluated 26 anterior single tooth implants. All implants were scored as acceptable clinical threshold by the pink and white esthetic score index. They found that they were catagorized into 3 groups according to ESC criteria. First, an excellent group, which total score were 32-36, interpreted that both of bone and gingival score were high. Second, a medium group, which total score were 24-27, meant that both of bone and gingival score were low. These two group represented that quality of bone was directly associated with quality of soft tissue. If there was something harm to bone, it definitely showed the result through gingiva too. Lastly, a divergent group, which total score were 29-33, meant that gingival and bone score showed contrast result. Authors described that

there were another factors such as gingival biotype, type of abutment or amount of

attach gingiva might be the contributing factors which improved gingival appearance.

### CHAPTER III MATERIALS AND METHODS

#### Research design

This study is cross-sectional study.

#### Research methodology

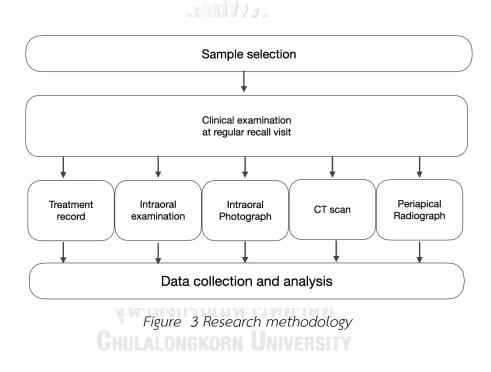

### Participants

In this cross-sectional study, samples are patients who were treated with anterior single tooth implant in maxillary region at Faculty of Dentistry, Chulalongkorn

University between January 2010 and December 2017. In detail, adjacent teeth must

not be a major restoration, veneer, or crown. Moreover, all recruited patients would

be excluded if they presented only one of exclusion criteria which were active

periodontal disease, heavy smoker (>10 cigarettes/day), uncontrolled systemic disease

and no posterior tooth support. The study protocol was approved by the Human

Research Ethics Committee of the Faculty of Dentistry, Chulalongkorn University (Study

code : HREC-DCU 2019-029). All included participants signed an informed consent form.

Patient were recalled for regular maintenance program.

#### Examiner

One examiner was assigned to measure all intraoral photographs, study

models, CBCT images and periapical radiographs. Post graduated dental student in

Esthetic restorative and implant dentistry program is chosen to be examiner. The

examiner must not be involved in any part of treatment. Intra-examiner reliablity had

done by re-evaluate score 3 times every week.

#### History taking from treatment record

All demographic data are collected, for example, demographic data, treatment

time, Implant size and length, abutment material and design, surgical procedure, flap

design, GBR technique, bone augmentation technique, restoration material and type

of retention.

### Intraoral examination

Clinical parameters were examined according to previous study (18, 19).

Modified plaque index (mPI), modified sulcus bleeding index (mSBI) and probing depth

(PD) were recorded at mesial, distal, buccal and palatal side. Width of keratinized

gingiva was recorded at midbuccal area of implant.

# Chulalongkorn University

Table 5 Modified plaque index (mPI)

Clinical examination	Score
No bleeding	0
Isolated bleeding spots	1
Blood forms a confluent red line	2
Heavy or profuse bleeding	3

Table 6 Modified sulcus bleeding index (mSBI)

Clinical examination	Score
No plaque	0
Plaque recognized by running a probe	1
Plaque can be seen by naked eye	2
Abundance of soft matter	3

Gingival biotype was determined by using Kan's recommendation (20).

Periodontal probe was introduced into gingival sulcus at midbuccal area of adjacent

natural tooth. Thin biotype would be given if shadow of the probe label reflected

through gingiva. On the other hand, no noticeable ban of the probe on gingiva was

found in thick biotype.

## จุหาลงกรณ์มหาวิทยาลัย

To evaluate the esthetic outcome of single implant, Intraoral photograph was

taken with digital camera (NikonD750; Nikon, Tokyo, Japan), using a 105-mm lens (AF-S

Micro-Nikkor 105mm 1:2.8G; Nikon) and a dual-point wireless flash (R1C1; Nikon). Upper

and lower impression was done by alginate impression material. Then, study model

was fabricated by type III stone. Standardized upper anterior teeth photographs and

study models were taken according to previously published methods (4). The Esthetic

sustainable criteria was used in this study. This index composes of 3 parts, which are

gingival, prosthesis and bone score. All parameters can examined by both photograph

and cast model.

#### Esthetic Sustainable criteria

Part I Gingival score

Gingival assessment was done by 7 variables which were mesial papilla, distal

papilla, soft tissue level, soft tissue contour, labial soft tissue convexity, soft tissue

color and soft tissue texture.

Dental papilla was observed both mesial and distal side compared to adjacent

tooth. Score 2 means papilla was completely filled all of gap. While incomplete papilla

## **CHULALONGKORN UNIVERSITY**

fill was score 1. And score 0 implied that papilla was totally lost.

Level of facial mucosa was the position of the gingival zenith that should be

same level with contralateral tooth. Score 2 showed that implant gingival zenith equal

to contralateral tooth or the difference was less than 1 mm. Score 1 implied that the

discrepancy was between 1-2 mm. While score 0 showed that the distance was more than 2 mm.

Curvature of facial mucosa was contour line of gingival margin at buccal side. Symmetrical gingival margin compared to contralateral tooth is scored to 2. While score 1 was slightly detected unsymmetrical curve. And score 0 showed apparent unsymmetrical curve of free gingival margin.

Root convexity, soft tissue color and texture were evaluated separately. Labial

soft tissue convexity was soft tissue contour in occlusal view when compare to

adjacent teeth. Score 2 showed harmonious contour of soft tissue. Score 1 was slightly

different of soft tissue harmony. While score 0 showed no harmony of soft tissue.

## **CHULALONGKORN UNIVERSITY**

Soft tissue color was determined by compare it with adjacent tooth. Score 2

meant that the color of peri-implant tissue was similar to adjacent soft tissue. Score 1

interpreted that the difference of soft tissue color was moderate. Score 0 was obvious

dismatch of soft tissue color.

soft tissue texture was compared with adjacent tooth. Score 2 would be given

if the texture was the same with adjacent tooth. Score 1 meant that a moderate difference of soft tissue texture was found. While score 0 was clearly obvious difference.

Part II Prosthodontic score

Restorative assessment consisted of 6 parameters, which were tooth shape or

outline, tooth form, color, texture, translucency and characteristics.

Tooth shape or outline was outer border of tooth. Perfect restoration should

be the same shape as contralateral tooth and would be given as score 2. While score

1 was restoration that moderate difference of tooth shape was presented. And score

#### CHULALONGKORN UNIVERSITY

0 was obviously different tooth shape.

Tooth form was the prosthesis line angle that should be the same line angle

with contralateral tooth and would be given as score 2. Score 1 was restoration that

moderate difference of tooth form was presented. And score 0 was obviously different

tooth form.

Labial contour of restoration was compared with contralateral tooth in both

vertical and horizontal direction. A study model and intraoral photograph were used.

Score 2 meant that restoration showed the same contour in both directions. Score 1

was restoration that slightly different labial tooth contour was presented. And score 0

was obviously different labial tooth contour.

Color of restoration was evaluated by using intraoral photograph. Score 2

meant that the color restoration and contralateral tooth were the same. Score 1 was

slightly different restoration color from control. And score 0 was obviously different

restoration color.



Texture of restoration was compared with contralateral tooth. Score 2 showed

# Chulalongkorn University

that the texture of restoration and contralateral tooth were the same. Score 1 was

slightly different restoration texture from control. And score 0 was obviously different

restoration texture.

Translucency and characteristics of restoration were evaluated by using

intraoral photograph and compared with contralateral tooth. Score 2 illustrated that

the translucency and characteristics of restoration and contralateral tooth were the

same. Score 1 was slightly different translucency and characteristics from control. And

score 0 was obviously different translucency and characteristics.

Part III Bone score

Bone support was assessed by both periapical film and dental CBCT. Four

parameters that related to transmucosal area were evaluated, which were labial bone

thickness, labial bone height, distance from implant platform to the first visible bone-

implant contact (DIB), and implant axis. Only the distance from implant platform to

the first visible bone-implant contact (DIB) was measured by periapical radiograph.

While the others were done by CBCT images.

## **CHULALONGKORN UNIVERSITY**

All radiographic images were interpreted by INFINITT program. Implant was

adjusted to be centered in all views; sagittal, coronal and transverse plane. In sagittal

view, horizontal reference line (blue line) was located at platform of implant, while

vertical reference line (yellow line) was moved to the center of fixture and bisected

implant equally in antero-posterior dimension. Implant was rotated until fixture was

parallel with vertical reference line or perpendicular with horizontal plane on both

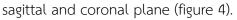

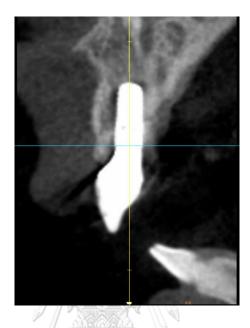

Figure 4 Adjustment of CBCT image in sagittal view

Labial bone thickness was calculated from implant platform surface to outer

## ุหาลงกรณ์มหาวิทยาลัย

cortex of labial bone (figure 5). Score 2 would be given when the distance was more

than 2 mm. While score 1 would be given when the distance was between 1 to 2 mm.

And score 0 would be given when the distance was less than 1 mm or dehiscence.

Labial bone height was determined from the implant platform to the highest point of labial wall (figure 5). This parameter can be both positive value and negative value. If the peak of labial bone is higher than implant platform, positive value is given. While negative score meant the peak of labial is below implant platform. In conclusion, the score 2 would be given if labial bone height is more than 0. Score 1 means that the height was less than 0 but more than or equal to -2 mm. Score 0 means that the height is less than -2 mm.

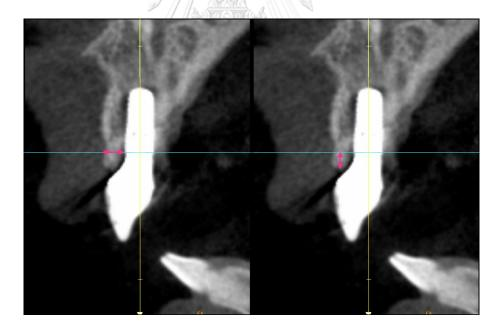

Figure 5 Measurement of labial bone thickness and height from CBCT image (pink arrow)

Distance from implant platform to the first bone-implant contact or DIB is also used periapical radiograph. DIB is derived from the average total distance from mesial and distal aspect. This parameter can be both positive value and negative value. If the first bone-implant contact position is higher than implant platform, positive value is given. While negative score means the first bone-implant contact position is lower than implant platform. Score 2 is given if the distance is more than -0.6 mm. Score 1

is given if the distance is between -0.6 mm to -2.5 mm. And score 0 is given if the

distance is less than -2.5 mm.

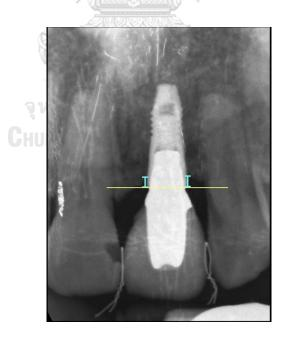

Figure 6 Measurement of the distance from implant platform (yellow line) to the first bone-implant contact (blue arrow)

All distance from periapical radiograph was calibrated with actual implant length in order to assure the distance.

Implant axis was evaluated in sagittal view. Imaginary line was drew cross in the middle of implant. If this line passed through cingulum area, implant axis was called cingulum position. On the other hand, incisal and labial position was given if the imaginary line was passed through incisal or labial area, respectively. Score 2 was considered when cingulum position was presented with no fenestration. While score 1 meant that incisal position was found without fenestration. And score 0 meant that

given.

## จุหาลงกรณ์มหาวิทยาลัย

## **CHULALONGKORN UNIVERSITY**

Further analysis of the labial bone thickness and height alterations, the earlier

CBCT images, which were taken at 0-2 years after crown delivery, were used as

labial position was shown. In addition, if there was any fenestration, score 0 will be

comparisons and compared to 5-year CBCT images as a retrospective analysis to

demonstrate the amount of labial bone resorption of each abutment material.

#### Statistical analysis

All data were analyzed by statistical software (SPSS 21.0, SPSS, Chicago, IL, USA).

The Shapiro-Wilk test was used to test normality. Mean differences of labial bone

thickness, labial bone height, distance from implant platform to the first bone-implant

contact (DIB), pocket depth and observation time of each abutment were compared

by One-Way ANOVA, followed by Tukey post hoc analysis. While, mean difference of

modified sulcus bleeding index, gingival score, prosthodontic score and bone score

were analysed by Kruskal-Wallis, followed by Dunn's post hoc test. Furthermore, the

comparison of labial bone thickness and height between 0-2 years and 5 years were

analyzed by paired t-test. P-value less than 0.05 would be considered statistically

significant. CHULALONGKORN UNIVERSITY

#### CHAPTER IV RESULTS

According to the inclusion criteria, 24 patients were recruited for the experiment. The youngest patient in this study was 24 while the oldest one was 68 years old, an average age was 48.5. The mean of observation period was 73.96±31.72 months after prosthesis was completely done which 14 months was minimum and 113 months was maximum time of implant use. Regarding to abutment material, there were no significant difference in term of observation time among abutment materials (p-value<0.05). The clinical information associated with anterior single implant are shown in Table 7. 18 implants were placed as central incisor while the others were placed as lateral incisor and canine position. Regarding implant system, 12 of the implants were used by Straumann system (Institute Straumann, Basel, Straumann, Switzerland), while 12 of them were used by Astratech system (Densply Implant, Mölndal, Sweden). Majority of implant were placed at healed site as delayed placement. Six implants were immediate implant placement and only one was early implant placement. Guided bone regeneration was done simultaneously in most of samples. Both of deproteinized bovine bone mineral (Bio-Oss Collagen, Geistlich Pharma AG) and biphasic calcium phosphate ceramic bone (Straumann Bone Ceramic,

Institut Straumann AG) were used as bone substitute in GBR technique. Autogenous

bone graft harvested from mandibular ramus was done in 5 cases prior to implant

placement. While alveolar ridge expansion was performed in 4 cases. Connective tissue

graft was done in 10 cases. (Table 7)

Table 7 Demographic data, Implant system and detail of treatment

Variables	Subjects (n=24)
Age (years), mean±SD	48.5±12.56
Gender, N (%)	
- Male	8 (33.3%)
- Female	16 (66.6%)
Implant site, N (%)	
- Central incisor	18 (75%)
- Lateral incisor จหาลงกรณ์มหาวิ	ุทยาลัย <sup>5 (21%)</sup>
- Canine	1 (10)
Reason for extraction, N (%)	
- Infection: Periapical	12 (50%)
lesion/fistula/root resorption	12 (5070)
- Unrestorable tooth/trauma	5 (21%)
- Other	7 (29%)
Implant system, N (%)	
- Straumann	12 (50%)
- Astratech	12 (50%)
Abutment material, N (%)	
- UCLA abutment (Gold alloy)	8 (33.3%)

- Titanium abutment	8 (33.3%)
- Zirconia abutment	8 (33.3%)
Observation period (months)	73.96±31.72
- Gold alloy abutment	87.63±20.31*
- Titanium abutment	59.13±32.45*
- Zirconia abutment	75.13±37.06*
Implant placement, N (%)	
- Immediate placement	6 (25%)
- Early placement (6-8 weeks)	1 (4%)
- Delay placement	17 (71%)
Bone augmentation technique, N (%)	
- Bone block graft, followed by	
implant placement with guided bone	5 (21%)
regeneration	
- Guided bone regeneration only	15 (63%)
- Ridge expansion	1 (4%)
- Ridge expansion and guided bone	3 (12%)
regeneration	5 (12%)
Soft tissue graft after implant	ทยาลัย 10 (42%)
integrated, N (%)	

\*No significant difference among abutment groups (*p*-value>0.05), using One-Way ANOVA

All of 24 maxillary anterior implants showed good osseointegration, no mobility

and suppuration. 15 cases showed no any functional problem after loading. However,

there were some problems in 9 cases. Most of problems were resin composite

dislodgement at screw hole and dislodgement of crown restoration in cemented type

crown. Clinical parameters such as modified plaque index (mPI), modified sulcus

bleeding index (mSBI) and mean of probing depth (PD) were listed on table 8. In

summary, patients presented good oral hygiene and healthy gingiva. Modified sulcus

bleeding index was low. There were no statistically significant difference of modified

plaque index, modified sulcus bleeding index and probing depth among abutment

materials, see Table 8.

Table 8 Modified plaque index (mPI), modified sulcus bleeding index (mSBI) and probing depth

	Gold alloy (n=8)	Zirconia (n=8)	Titanium (n=8)	P-value
mPl	0	0	0	-
mSBl <sup>a</sup>	0.13±0.25	0.13±0.44	0.25±0.69	0.759
mPD <sup>b</sup>	1.63±0.38	1.66±0.63	1.95±0.53	0.257

<sup>a</sup>Differences among abutment materials, analysed using Kruskal-Wallis <sup>b</sup>Differences among abutment materials, analysed using One-Way ANOVA

Regarding to esthetic evaluation, All patients were recruited and calculated

using Esthetic sustainable criteria (ESC). There were 3 parts which were gingival,

prosthodontic and bone score. (Table 9)

Among the gingival parameters, there were no significant difference among abutment materials in term of mesial and distal papilla, soft tissue level, soft tissue contour, convexity, color and texture. Likewise, three abutment materials showed similar all prosthodontic score which were tooth shape or outline, tooth form, labial

contour, color, texture, translucency and characteristic.

According to bone support, all abutment materials showed similar bone score

in term of labial bone thickness, labial bone height, the distance between implant

platform to the first bone to implant contact (DIB). However, zirconia abutment

showed the significant highest score of implant axis. Zirconia abutment illustrated

better implant axis than titanium abutment significantly. Most of zirconia abutment

showed cingulum implant axis. While, majority of gold alloy and titanium abutment

showed labial axis (table 10). By further analysis of the data, the exact amount of bone

dimension was shown in table 11. Zirconia abutment showed the highest labial bone

thickness (2.23±0.93 mm) with significant difference with titanium abutment group

(1.13±0.96 mm). On the other hand, there were no significant difference among three

abutment groups in term of labial bone height on CBCT image and the distance between implant platform to the first bone to implant contact (DIB) on periapical film. An average labial bone height of gold alloy, zirconia and titanium were  $0.42\pm0.65$ ,  $0.76\pm1.08$ ,  $0.41\pm1.03$  mm., respectively above implant platform. The distance from implant platform to the first bone-implant contact of gold alloy, zirconia and titanium were  $0.27\pm0.28$ ,  $0.14\pm0.29$ ,  $0.31\pm0.51$ mm., respectively which the first bone-implant

contact located below implant platform (table 11).



Gingival score	Gold alloy Med (IQR)	Zirconia Med (IQR)	Titanium Med (IQR)	P-value
	(n=8)	(n=8)	(n=8)	
- Mesial papilla	1.5 (1.0)	2.0 (0)	2.0 (1.0)	0.081
- Distal papilla	1.0 (1.0)	2.0 (0)	2.0 (1.0)	0.078
- Soft tissue level	2.0 (1.0)	2.0 (0.8)	1.0 (2.0)	0.147
- Soft tissue contour	1.5 (1.0)	2.0 (0)	1.5 (1.0)	0.216
- Soft tissue	1.5 (1.0)	2.0 (1.0)	1.0 (0.8)	0.298
convexity				
- Soft tissue color	2.0 (1.0)	2.0 (0)	1.5 (1.0)	0.078
- Texture	2.0 (0)	2.0 (0)	2.0 (0.8)	0.232
Prosthodontic score				
- Tooth	10(10)	20(10)	2.0 (0.8)	0.287
shape/outline	1.0 (1.0)	1.0 (1.8) 2.0 (1.0)		0.287
- Tooth form	2.0 (1.0)	2.0 (0.0)	2.0 (0.8)	0.505
- Labial contour	2.0 (0)	2.0 (0)	2.0 (0)	1.000
- Color จุฬาลง	1.5 (1.0)	2.0 (1.0)	1.5 (1.0)	0.851
- Texture CHULALO	2.0 (0)	2.0 (0)	2.0 (0)	0.368
- Translucency and	1 5 (1 0)	2.0.(0)	2.0.(0)	0.147
characteristic	1.5 (1.0)	2.0 (0)	2.0 (0)	0.147
Bone score				
- Labial bone	10(10)	1 5 (1 0)	O E (1 0)	
thickness	1.0 (1.0)	1.5 (1.0)	0.5 (1.8)	0.085
- Labial bone height	2.0 (1.0)	2.0 (0.8)	2.0 (0)	0.528
- DIB	2.0 (0)	2.0 (0)	2.0 (0.8)	0.334
- Implant axis	0 (1.8) <sup>A,B</sup>	2.0 (0.8) <sup>A</sup>	0 (0.8) <sup>B</sup>	0.010*

Table 9 Comparison of gingival, prosthodontic and bone score among different abutment materials.

IQR, Interquartile range

\*Differences among abutment materials, analysed using Kruskal-Wallis, followed by Dunn's post hoc test.

 $^{A,B}$ Same superscript letter means no significant difference in same row (*p*-value>0.05)

	Gold alloy	Zirconia	Titanium
Implant axis	(n=8)	(n=8)	(n=8)
Cingulum position, number	2 (25%)	6 (75%)	-
Incisal position, number	1 (12.5%)	1 (12.5%)	2 (25%)
Labial position or fenestration,	5 (62.5%)	1 (12.5%)	6 (75%)
number	Ĭ		

Table 10 Implant axis

Table 11 The actual bone dimension

Bone parameter (Mean±SD, mm)	Gold alloy (n=8)	Zirconia (n=8)	Titanium (n=8)	P-value
Labial bone thickness	1.25±0.53 <sup>A,B</sup>	2.23±0.93 <sup>A</sup>	1.13±0.96 <sup>B</sup>	0.029*
Labial bone height	0.42±0.65	0.76±1.08	0.41±1.03	0.699
DIB	-0.27±0.28	-0.14±0.29	-0.31±0.51	0.662

<sup>\*</sup>Differences among abutment materials, analysed using One-Way ANOVA, followed by Tukey post hoc analysis

<sup>A,B</sup>Same superscript capital letter means no significant difference in same row (*p*-value>0.05)

In order to compare the amount of labial bone resorption from the beginning

after loading. Previous CBCT images, which had been taken at 0-2 years after crown

delivery, were used as reference films to calculate the exact number of labial bone

resorption. However, the initial CBCT images could not be found in some cases, due

to the limitation of the retrospective study. Statistical analysis showed, the labial bone

thickness of zirconia and titanium abutments reduced significantly after five years of

crown delivery (Table12). In addition, labial bone height was also statistically significant

reduced in the gold alloy and zirconia groups (Table 13).

Table 12 The comparison of the labial bone thickness between 0-2 years and 5 years of each abutment.

Labial bone thickness (Mean±SD, mm)	0-2 years	Average 5 years	P-value
Gold alloy abutment (n=7)	1.76±0.46	1.34±0.50	0.067
Zirconia abutment (n=6)	2.54±1.03	2.36±1.03	0.001*
Titanium abutment (n=4)	1.76±1.06	1.31±1.10	0.005*

\*Differences of labial bone thickness between 0-2 years and 5 years of each abutment, analysed using Paired t-test.

Table 13 The comparison of the labial bone height between 0-2 years and 5 years of each abutment.

Labial bone height (Mean±SD, mm)	0-2 years	Average 5 years	P-value
Gold alloy abutment (n=7)	0.85±0.69	0.50±0.67	0.009*
Zirconia abutment (n=6)	1.26±1.16	0.76±1.27	0.005*
Titanium abutment (n=4)	1.18±1.37	0.94±1.14	0.177

\*Differences of labial bone height between 0-2 years and 5 years of each abutment, analysed using Paired t-test.

Regarding to intraclass correlation coefficient, the result of this study interpreted as excellent reliability which having a score of 0.91, 0.92, 0.99 for gingival,

prosthodontic and bone parameter, respectively.



#### CHAPTER V DISCUSSION AND CONCLUSION

#### Discussion

This cross-sectional study aimed to observe and compare the overall esthetic outcome of single implants in anterior region using the Esthetic Sustainable Criteria (ESC) in long term follow up among abutment materials. In this criteria, It comprehensively composed of gingiva, prosthodontic and bone variables. Bone support was intensively focused in this criteria. ESC score was first used to evaluate 26 anterior single tooth implants by Komutpol et al, 2017 (7). The result implied that bone foundation was an important factor effecting esthetic outcome. However, the observation time was 30 months after loading, so bone alterations still need to observe in long term clinical study. In this study, three dimensional bone response of gold alloy, zirconia and titanium abutment was observed. Type of abutment materials was one of factor that influence the soft tissue stability around implant. Transmucosal zone of the peri-implant soft tissue was critical area for emergence profile of abutment contour. The biocompatibility of material was a significant factor in this particular

transmucosal area. So, bone parameters related transmucosal area were focused, which were labial bone thickness and height at platform level, the distance between implant platform to the first bone to implant contact (DIB) at mesial and distal side and implant axis.

Total of 24 upper anterior implant cases was recruited in this study with average 73.96±31.72 months of function. Even gold alloy abutment showed the longest period of function. But statistical analysis showed no significant difference of observation time among three abutment materials. Two implant systems were used in this study. Straumann bone level implants create biologically horizontal microgap to crestal bone

in order to prevent bone resorption. Moreover, SLAactive surface modification can

promote osseointegration. Astratech bone level fixtures show MicroThread neck and

Conical Seal design, with Osseospeed technology to maintain marginal bone. Although,

these two implant systems have different design. Only bone level implants with

platform switching design were recruited in this study. Moreover, the number of both

implant systems and abutment materials also equal.

Good osseointegration was found in all cases. No mobility, no gingival abscess were showed. Prosthodontic issues, for example, crown dislodgement for cemented retained restoration or resin composite dislodgement at screw access for screw retained restoration were frequented found in maintenance visits. Although, zirconia abutment was reported for abutment fracture especially in small diameter of dental implant (16). But no abutment fracture was found in this study with diameter 3.5 (AstraTech system, Densply Implant, Mölndal, Sweden). Clinical examination of periimplant soft tissue for all abutments were healthy. All patient showed good oral hygiene. Dental plaque did not accumulated on any implants. Some of uncompliant patients presented mild gingival inflammation. Modified sulcus bleeding index and the average periodontal pocket of each abutment material was low. Buser and colleages found that pocket depth showed 2.78 mm in healthy peri-implant soft tissue in one year observation (21). Moreover, there were no statistical difference of all periodontal parameters among three abutment groups from our results. Similar to previous studies, no difference of inflammatory response and number of blood vessel were found between titanium and zirconia abutment after 3 months follow up with split mouth design (22). Furthermore, titanium and zirconia abutment also showed similar outcomes such as plaque score, bleeding score, pocket depth and amount of gingival recession in one year clinical trial (23). The biocompatibility of gold alloy, on the other hand, was still controversy between histological and long-term clinical study. In histological biopsy, there were the larger amount of inflammation cells and inflammatory area of peri-implant soft tissue of gold alloy when compared to titanium and zirconia abutment. This finding was done in 2 months in vivo study. Similar to animal studies, the gold alloy abutment groups had more soft tissue recession and bone resorption (24, 25). However, in a four-year clinical trial, gold alloy abutment showed no clinical difference from titanium abutment in terms of plague formation, gingival inflammation, and probing bleeding (10). Hosseini and colleagues also reported that all three abutment materials (gold alloy, titanium and zirconia) exhibited a low score of modified Plaque Index (mPl) and modified Sulcus Bleeding Index (mBI) with median score were 0. There were no clinically important differences between gold alloy, titanium, and zirconia abutment in 3-year prospective study (11).

Regarding clinical examination, all gingival and prosthodontic score showed no significant difference among abutment materials in this study. Gingival parameters still showed as clinical acceptable outcome in long term follow up. All implant-crown restoration exhibited favorable outcome. Various materials were used as implantcrown. In this study, most of cases were UCLA baked with porcelain, Lithium disilicate crown on either UCLA abutment or zirconia abutment, and Porcelain fused to metal crown. All materials showed acceptable color, texture, translucency and characteristic. Our result agreed with a previous studies, the implant crown aesthetic index (ICAI) was used to compare gingiva and crown quality between zirconia and titanium abutment. Both of abutment exhibited similar acceptable outcomes (23). Likewise, a clinical study by Hosseini and colleagues suggested that gold alloy, zirconia and titanium abutment all demonstrated the same mucosal discoloration and papilla characteristic in 3 years observation time (11).

Labial bone thickness and height, the distance between implant platform to the first

In order to evaluate three dimensional bone response in long term follow up.

bone to implant contact (DIB) at mesial and distal side of implant platform and implant axis were observed. Regarding bone score of ESC, there was no significant difference of bone scores among abutment materials except an implant axis. However, the actual labial bone thickness from CBCT image found some differences. Zirconia abutment showed the highest labial bone thickness (2.23±0.93 mm.) and significant difference from titanium group (1.13±0.96 mm.). While, gold alloy showed similar labial bone thickness with both titanium and zirconia group. Although, It was recommended that optimal buccal bone thickness should be 2 mm in order to maintain soft tissue stability and prevent further bone resorption (26). Our result exhibited that the remaining labial bone thickness of gold alloy and titanium abutment were 1.25±0.53 and 1.13±0.96 mm., respectively. Resemble to Miyamoto and Obama study, the proper minimum thickness of labial bone should be at least 1.2 mm in order to provide sufficient amount of underlying cancellous bone promoting adequate blood supply (27).

To compare bone alteration among abutment materials, none of previous

studies using measurement from 3D image. Marginal bone loss was observed at mesial

and distal side during longitudinal studies using periapical radiograph. Gold alloy and titanium abutment revealed similar bone resorption in 1 years (28) and 4 years follow up time (10). Moreover, zirconia and titanium also displayed the same marginal bone alterations in 1 year (23) and 3 years observation period (29). Our results suggested that the distance between implant platform to the first bone-to implant contact (DIB) showed no differences among three abutment materials which agreed with previous studies. However, these previous studies did not compare bone resorption among

three abutment materials.

On the other hand, a study by Hosseni et al, compared alveolar bone

resorption between gold, zirconia and titanium abutment using periapical films in 3

years prospective study. Marginal bone was more reduced in gold alloy group than

others (11). However, gold alloy abutment was usually used in improper angulated

implant in order to correct its path. So, marginal bone loss might be a consequence

of other factors such as inappropriate fixture position or angle of abutment. This

condition most likely occurred in our research as well. Normally, casting of gold alloy

abutment was selected to use in complex cases, for example, buccoversion of implant

fixture. This situation probably compromise labial bone support. In addition, all of

titanium and most of gold alloy abutments also showed incisal or labial axis. However,

zirconia presented appropriate implant axis, with 75% of fixture axis was cingulum,

which can promote stability of labial bone thickness.

Although zirconia showed the largest of labial bone thickness and height from

current CBCT images (table 11). It did not imply that zirconia abutment showed the

best results for maintaining labial bone. In order to illustrate the amount of labial bone

resorption of each abutment materials in this study, the earlier CBCT images, which

had been taken at 0-2 years following crown delivery, were used as references and

compared to 5-year CBCT images as retrospective study. Although, the number of each

abutment groups were not equal and too small. Labial bone thickness and height

showed a tendency to decrease in some abutments from 0-2 years to 5 years (table

12, 13). Similar to previous studies, Degidi and colleagues (30) also reported 29% and

26% of initial bone width and height was resorbed horizontally and vertically after 1

year recall of immediate implant placement. Moreover, Cho et al suggested that the mean of labial bone height resorption was  $1.32 \pm 0.86$  mm. in 3 years after immediate implant placement (31). In our study, the rate of labial bone height resorption was slower than the estimated resorption rate reported by Cho et al. However, Cho's study focused on bone response after implant placement, which has a tendency to resorb more than after crown delivery due to surgical procedure. Furthermore, Yang and colleagues proposed that the initial thickness of the labial bone influenced the rate of labial bone resorption. Horizontal bone resorption were 0.37  $\pm$  0.39, 0.46  $\pm$  0.35 mm in group of 0.5-1 mm and ≥1 mm preoperative labial bone thickness in 1 year-recall (32). The rate of horizontal bone resorption was closed to our findings, which showed that bone resorption was less than 0.5 mm. However, no related studies compared labial bone alteration using three different abutment materials in CBCT images. Rate of bone resorption depended on many factors such as grafting technique and bone graft material. To gain labial bone thickness, 23 cases in this study were

augmented by guided bone regeneration simultaneously with implant placement.

Chappuis and colleagues, observed facial bone wall alterations after 10 years of

function. Guided bone regeneration was done with a 2-layer composite technique graft.

Autogenous bone chip, followed by deproteinized bovine bone mineral and covered

with collagen membrane were simultaneous augmented at same day of early implant

placement. They found that labial bone thickness was stable in 10 years follow up

(33). However, they did not mention about abutment material used. Moreover,

different bone substitute materials such as Bio-Oss and Straumann bone Ceramic also

showed similar successful outcome in split mouth dehiscence defects (34). In this

study, only one zirconia abutment did not augment with GBR technique. GBR

procedures were done in both gold alloy and titanium abutment groups (Table 14).

#### CHULALONGKORN UNIVERSITY

Table 14 Bone augmentation technique of each abutment materials.

Bone augmentation technique	Gold alloy	Zirconia	Titanium
Bone block graft and guided bone	2	2	1
regeneration	_		_
Guided bone regeneration only	6	5	3
Ridge expansion only	-	1	-
Ridge expansion and guided bone			1
regeneration	-	-	4

Besides abutment materials, there were several possible explanations for labial bone alteration. Bone remodeling process spontaneously induced labial bone reduction after GBR technique (35). Moreover, immediate implant placement showed both more vertical and horizontal bone resorption than delayed implant placement

(36).

### Limitation and suggested further studies

- In this study, our limitation was the small number of samples of each
- abutment. Secondly, due to cross-sectional design, it was difficult to control

confounding factors such as, implant system, connection design, bone augmentation

technique, loading protocol. Lastly, there were no reference radiographic images at 0-

2 years to compare the amount of bone change from the start after loading in every

cases. So, each abutment group had an insufficient and unequal sample size (table 12,

13). A prospective study or randomised control trial with larger sample size was

recommended for further studies.

#### Conclusion

Within the limitations of this study, these three abutment materials showed the similar acceptable status for periodontal parameters such as modified plaque index, modified sulcus bleeding index, probing depth, esthetic score in term of periimplant soft tissue and prosthesis during 5 years follow up period. However, the comparison of labial bone thickness and height alterations among abutment materials could not be concluded. Because the number of CBCT images at 0-2 years in each

abutment group was not equal. It was suggested that more study with a larger sample

size should be conducted.

**Clinical implication** 

## **Chulalongkorn University**

According to the findings of this study, there were various factors to consider

when choosing an abutment for the anterior esthetic zone. Periodontal parameters,

peri-implant soft tissue, and esthetic zone restoration were all satisfactory with

zirconia, gold alloy, and titanium abutments in this study. However, a long-term

prospective research of bone response is still needed.

# Declaration of Conflicting interest

The authors declare that there is no conflict of interest.



**Chulalongkorn University** 

#### REFERENCES

1. Jung RE, Pjetursson BE, Glauser R, Zembic A, Zwahlen M, Lang NP. A systematic review of the 5-year survival and complication rates of implant-supported single crowns. Clinical Oral Implants Research. 2008;19(2):119-30.

2. Creugers N, Kreulen C, Snoek P, De Kanter R. A systematic review of single-tooth restorations supported by implants. Journal of Dentistry. 2000;28(4):209-17.

3. Belser UC, Grütter L, Vailati F, Bornstein MM, Weber H-P, Buser D. Outcome evaluation of early placed maxillary anterior single-tooth implants using objective esthetic criteria: a cross-sectional, retrospective study in 45 patients with a 2-to 4-year follow-up using pink and white esthetic scores. Journal of Periodontology. 2009;80(1):140-51.

4. Hof M, Umar N, Budas N, Seemann R, Pommer B, Zechner W. Evaluation of implant esthetics using eight objective indices—Comparative analysis of reliability and validity. Clinical Oral Implants Research. 2018;29(7):697-706.

5. Vilhjálmsson VH, Klock KS, Størksen K, Bårdsen A. Aesthetics of implant-supported single anterior maxillary crowns evaluated by objective indices and participants' perceptions. Clinical Oral Implants Research. 2011;22(12):1399-403.

6. Rokn A, Bassir S, Ghahroudi AR, Kharazifard M, Manesheof R. Long-term stability of soft tissue esthetic outcomes following conventional single implant treatment in the anterior maxilla: 10-12 year results. The Open Dentistry Journal. 2016;10:602.

7. Komutpol P. The overall esthetic assessment of anterior single-tooth implant restoration: Modified objective criteria [Thesis]. Bangkok: Chulalongkorn University; 2017.

8. Abrahamsson I, Cardaropoli G. Peri-implant hard and soft tissue integration to dental implants made of titanium and gold. Clinical Oral Implants Research 2007;18(3):269-74.

9. Sampatanukul T, Serichetaphongse P, Pimkhaokham A. Histological evaluations and inflammatory responses of different dental implant abutment materials: A human histology pilot study. Clinical Implant Dentistry and Related Research. 2018;20(2):160-9. 10. Vigolo P, Givani A, Majzoub Z, Cordioli G. A 4-year prospective study to assess peri-implant hard and soft tissues adjacent to titanium versus gold-alloy abutments in cemented single implant crowns. Journal of Prosthodontics. 2006;15(4):250-6.

11. Hosseini M, Worsaae N, Schiødt M, Gotfredsen K. A 3-year prospective study of implant-supported, single-tooth restorations of all-ceramic and metal-ceramic materials in patients with tooth agenesis. Clinical Oral Implants Research. 2013;24(10):1078-87.

12. Osman R, Swain M. A critical review of dental implant materials with an emphasis on titanium versus zirconia. Materials. 2015;8(3):932-58.

13. Turkoglu P, Kose A, Sen D. Abutment Selection for Anterior Implant-Supported Restorations. An Update of Dental Implantology and Biomaterial: IntechOpen; 2019.

14. Kim A, Campbell SD, Viana MA, Knoernschild KL. Abutment material effect on peri-implant soft tissue color and perceived esthetics. Journal of Prosthodontics. 2016;25(8):634-40.

15. Degidi M, Artese L, Scarano A, Perrotti V, Gehrke P, Piattelli A. Inflammatory infiltrate, microvessel density, nitric oxide synthase expression, vascular endothelial growth factor expression, and proliferative activity in peri-implant soft tissues around titanium and zirconium oxide healing caps. Journal of Periodontology. 2006;77(1):73-80.

16. Ekfeldt A, Fürst B, Carlsson GE. Zirconia abutments for single-tooth implant restorations: a retrospective and clinical follow-up study. Clinical Oral Implants Research. 2011;22(11):1308-14.

17. Vaidya S, Ho YLE, Hao J, Lang NP, Mattheos N. Evaluation of the influence exerted by different dental specialty backgrounds and measuring instrument reproducibility on esthetic aspects of maxillary implant-supported single crown. Clinical Oral Implants Research. 2015;26(3):250-6.

18. Buser D, Bornstein MM, Weber HP, Grütter L, Schmid B, Belser UC. Early implant placement with simultaneous guided bone regeneration following single-tooth extraction in the esthetic zone: A cross-sectional, retrospective study in 45 subjects with a 2-to 4-year follow-up. Journal of Periodontology. 2008;79(9):1773-81.

19. Mombelli A, Van Oosten M, Schürch Jr E, Lang N. The microbiota associated with successful or failing osseointegrated titanium implants. Oral microbiology immunology. 1987;2(4):145-51.

20. Kan JY, Morimoto T, Rungcharassaeng K, Roe P, Smith DH. Gingival biotype assessment in the esthetic zone: visual versus direct measurement. International Journal of Periodontics & Restorative Dentistry. 2010;30(3):237-43.

21. Buser D, Weber HP, Lang NP. Tissue integration of non-submerged implants. lyear results of a prospective study with 100 ITI hollow-cylinder and hollow-screw implants. Clinical Oral Implants Research. 1990;1(1):33-40.

22. Van Brakel R, Meijer GJ, Verhoeven JW, Jansen J, de Putter C, Cune MS. Soft tissue response to zirconia and titanium implant abutments: an in vivo within-subject comparison. Journal of Clinical Periodontology. 2012;39(10):995-1001.

23. Carrillo de Albornoz A, Vignoletti F, Ferrantino L, Cárdenas E, De Sanctis M, Sanz M. A randomized trial on the aesthetic outcomes of implant-supported restorations with zirconia or titanium abutments. Journal of Clinical Periodontology. 2014;41(12):1161-9.

24. Abrahamsson I, Berglundh T, Glantz PO, Lindhe J. The mucosal attachment at different abutments: An experimental study in dogs. Journal of Clinical Periodontology. 1998;25(9):721-7.

25. Welander M, Abrahamsson I, Berglundh T. The mucosal barrier at implant abutments of different materials. Clinical Oral Implants Research. 2008;19(7):635-41.

26. Grunder U, Gracis S, Capelli M. Influence of the 3-D bone-to-implant relationship on esthetics. International Journal of Periodontics & Restorative Dentistry. 2005;25(2):113-9.

27. Miyamoto Y, Obama T. Dental cone beam computed tomography analyses of postoperative labial bone thickness in maxillary anterior implants: comparing immediate and delayed implant placement. International Journal of Periodontics and Restorative Dentistry. 2011;31(3):215.

28. Drago CJ. A clinical study of the efficacy of gold-tite square abutment screws in cement-retained implant restorations. International Journal of Oral & Maxillofacial Implants. 2003;18(2).

29. Zembic A, Sailer I, Jung RE, Hämmerle CHF. Randomized-controlled clinical trial of customized zirconia and titanium implant abutments for single-tooth implants in canine and posterior regions: 3-year results. Clinical Oral Implants Research. 2009;20(8):802-8.

30. Degidi M, Daprile G, Nardi D, Piattelli A. Buccal bone plate in immediately placed and restored implant with Bio-Oss® collagen graft: a 1-year follow-up study. Clinical Oral Implants Research. 2013;24(11):1201-5.

31. Cho Y-B, Moon S-J, Chung C-H, Kim H-J. Resorption of labial bone in maxillary anterior implant. The Journal of Advanced Prosthodontics. 2011;3(2):85.

32. Yang X, Zhou T, Zhou N, Man Y. The thickness of labial bone affects the esthetics of immediate implant placement and provisionalization in the esthetic zone: A prospective cohort study. Clinical Implant Dentistry and Related Research. 2019;21(3):482-91.

33. Chappuis V, Rahman L, Buser R, Janner S, Belser U, Buser D. Effectiveness of contour augmentation with guided bone regeneration: 10-year results. Journal of Dental Research. 2018;97(3):266-74.

34. Van Assche N, Michels S, Naert I, Quirynen M. Randomized controlled trial to compare two bone substitutes in the treatment of bony dehiscences. Clinical Implant Dentistry and Related Research. 2013;15(4):558-68.

35. Ferrus J, Cecchinato D, Pjetursson EB, Lang NP, Sanz M, Lindhe J. Factors influencing ridge alterations following immediate implant placement into extraction sockets. Clinical Oral Implants Research. 2010;21(1):22-9.

36. Botticelli D, Berglundh T, Lindhe J. Hard-tissue alterations following immediate implant placement in extraction sites. Journal of Clinical Periodontology. 2004;31(10):820-8.

#### APPENDIX

APPENDIX A. Intraoral photograph of gold alloy, zirconia and titanium abutment

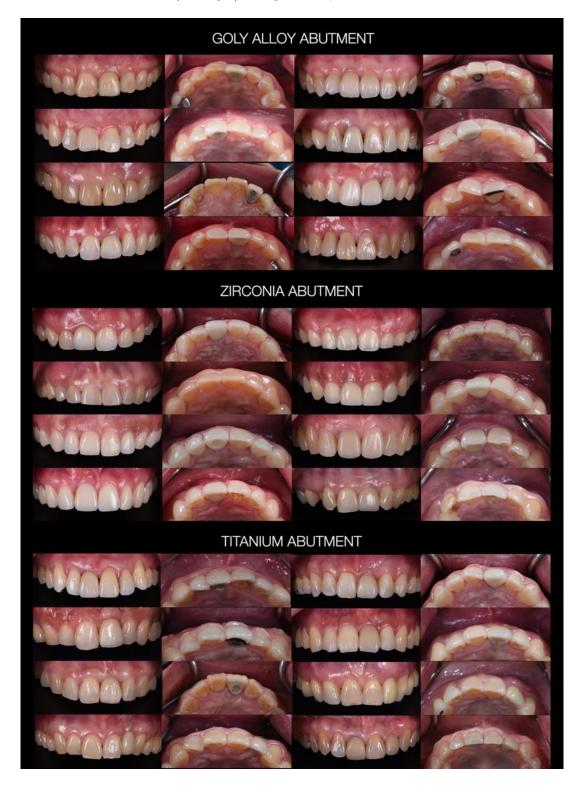

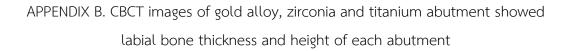

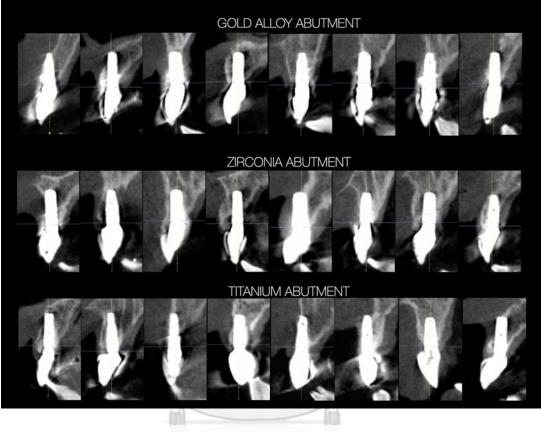

จุหาลงกรณ์มหาวิทยาลัย Chulalongkorn University

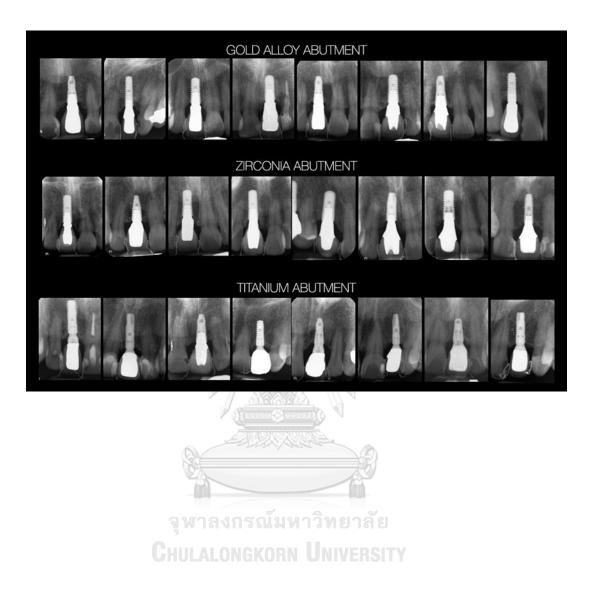

APPENDIX C. Periapical radiograph of gold alloy, zirconia and titanium abutment

## VITA

NAME ธฤษวรรณ แสงประเสริฐกุล

**DATE OF BIRTH** 5 ธันวาคม 2531

PLACE OF BIRTH สงขลา

INSTITUTIONS ATTENDED

หลักสูตรทันตกรรมบูรณะเพื่อความสวยงามและทันตกรรมรากเทียม (หลักสูตรนานาชาติ) คณะทันตแพทยศาสตร์ จุฬาลงกรณ์ มหาวิทยาลัย

HOME ADDRESS

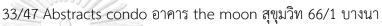



จุฬาลงกรณ์มหาวิทยาลัย Chulalongkorn University