A Retrospective study in Comparison of Skeletal Stability and Pharyngeal Airway Changes in Mandibular Prognathism after correction with Mandibular Setback Surgery using Two Different Types of Osteofixation Materials



A Thesis Submitted in Partial Fulfillment of the Requirements for the Degree of Master of Science in Oral and Maxillofacial Surgery Department of Oral and Maxillofacial Surgery FACULTY OF DENTISTRY Chulalongkorn University Academic Year 2021 Copyright of Chulalongkorn University

การศึกษาย้อนหลังเปรียบเทียบเสถียรภาพของโครงกระดูกและการเปลี่ยนแปลงของทางเดินหายใจใน ผู้ป่วยที่มีขากรรไกรล่างยื่น หลังการผ่าตัดถอยขากรรไกรล่างด้วยการใช้วัสดุยึดติดกระดูก สองประเภท



วิทยานิพนธ์นี้เป็นส่วนหนึ่งของการศึกษาตามหลักสูตรปริญญาวิทยาศาสตรมหาบัณฑิต สาขาวิชาศัลยศาสตร์ช่องปากและแม็กซิลโลเฟเชียล ภาควิชาศัลยศาสตร์ คณะทันตแพทยศาสตร์ จุฬาลงกรณ์มหาวิทยาลัย ปีการศึกษา 2564 ลิขสิทธิ์ของจุฬาลงกรณ์มหาวิทยาลัย

Thesis Title	A Retrospective study in Comparison of Skeletal	
	Stability and Pharyngeal Airway Changes in Mandibular	
	Prognathism after correction with Mandibular Setback	
	Surgery using Two Different Types of Osteofixation	
	Materials	
Ву	Miss Phu Hnin Thet	
Field of Study	Oral and Maxillofacial Surgery	
Thesis Advisor	Dr. BOOSANA KABOOSAYA, D.D.S., Ph.D.	

Accepted by the FACULTY OF DENTISTRY, Chulalongkorn University in Partial Fulfillment of the Requirement for the Master of Science

		Dean of the FACULTY OF
		DENTISTRY
	(Professor Dr. Pornchai Jansisyanc	ont, D.D.S., M.S., Ph.D.)
THESIS COMMI		
	Col.	Chairman
	(Associate Professor Dr. ATIPHAN	PIMKHAOKHAM, D.D.S.,
	M.P.A., Ph.D.)	Thesis Advisor
	(Dr. BOOSANA KABOOSAYA, D.D.S.	., Ph.D.)
		Examiner
	(Assistant Professor Dr. PAKSINEE	KAMOLRATANAKUL,
	D.D.S., Ph.D.)	
		External Examiner
	(Dr. Prakan Thanasrisuebwong, D.	D.S., M.Sc., Ph.D.)

พู นิน เตต :

การศึกษาย้อนหลังเปรียบเทียบเสถียรภาพของโครงกระดูกและการเปลี่ยนแปลงของทางเดินหายใจในผู้ป่วย ที่มีขากรรไกรล่างยื่น หลังการผ่าตัดถอยขากรรไกรล่างด้วยการใช้วัสดุยึดติดกระดูก สองประเภท. (A Retrospective study in Comparison of Skeletal Stability and Pharyngeal Airway Changes in Mandibular Prognathism after correction with Mandibular Setback Surgery using Two Different Types of Osteofixation Materials) อ.ที่ปรึกษาหลัก : อ.ทพญ. ดร.บุศนา คะบุศย์

วั ต ถุ ป ร ะ ส ง ค์ : การศึกษานี้เปรียบเทียบความคงตัวของโครงกระดูกและการเปลี่ยนแปลงของทางเดินหายใจบริเวณคอหอยหลังจากการผ่า ตัดถอยขากรรไกรล่างที่ยึดกระดูกด้วยไททาเนียมและวัสดุที่สามารถละลายตัวได้

วัสดุและวิธีการ: สุ่มเลือกผู้ป่วย 28 รายที่ได้รับการผ่าตัดถอยขากรรไกรล่างแบบ bilateral sagittal split ram us osteotom y (BSSRO) ที่ยึดกระดูกด้วยไททาเนียมและวัสดุที่สามารถละลายตัวได้ ทำการวิเคราะห์ภาพรังสีกระโหลกศีรษะด้านข้างก่อนการผ่าตัด (T0) สัปดาห์ที่ 1 หลังการผ่าตัด (T1) 3-6 เดือนหลังการผ่าตัด (T2) และ 1 ปีหลังการผ่าตัด (T3) โดยศึกษาความเสถียรของโครงกระดูกโดยการวัดแนวนอน (BX) การ วัด แนว ตั้ง (BY) และ การ วัด มุม (SNB และ Mandibular Plane Angle; MPA) และศึกษาการเปลี่ยนแปลงทางเดินหายใจบริเวณคอหอยโดยการวัดช่องว่างบริเวณจมูก (NOP), ลิ้นไก่ (UOP), ลิ้น (TOP) และฝาปิดกล่องเสียง (EOP)

ผลลัพธ์: ไม่มีความแตกต่างกันของระยะการถอยขากรรไกรล่างทั้งในไททาเนียม (6.61±3.96 มม.) และวัสดุยึดกระดูกที่สามารถละลายตัวได้ (5.08±3.21 มม.) พบการเปลี่ยนแปลงมุม MPA ที่มีนัยสำคัญทั้งในไททาเนียมและวัสดุยึดกระดูกที่สามารถละลายตัวได้ในช่วง 3-6 เดือนหลังการผ่าตัด โดยมุม MPA ยังคงแสดงการเปลี่ยนแปลงที่มีนัยสำคัญในวัสดุยึดกระดูกที่สามารถละลายตัวได้ในช่วง 1 ปีหลังการผ่าตัด (2.29±0.59; *p-value*=0.006) นอกจากนี้พบว่า วัสดุยึดกระดูกที่สามารถละลายตัวได้มีการเปลี่ยนแปลงบริเวณ EOP อย่างมีนัยสำคัญ (-1.21±0.3 มม.; *p-value*=0.02) ที่ 3-6 เดือนหลังการผ่าตัด จากนั้นจึงไม่มีการเปลี่ยนแปลงอย่างมีนัยสำคัญที่ 1 ปีหลังการผ่าตัด

ส รุ ป : ก า ร ศึ ก ษ า ค รั้ ง นี้ แ ส ด ง ใ ห้ เ ห็ น ว่ า วัสดุยึดกระดูกที่สามารถละลายตัวได้นั้นมีคุณสมบัติเทียบได้กับไททาเนียมในแง่ความคงตัวของทางเดินหายใจบริเวณคอห อยในระยะยาว แต่มีแนวโน้มที่จะเกิดการเปลี่ยนแปลงของกระดูกโดยเฉพาะมุม MPA

สาขาวิชา	ศัลยศาสตร์ช่องปากและแม็กซิลโลเฟเชี	ลายมือชื่อนิสิต
	ยล	
ปีการศึกษา	2564	ลายมือชื่อ อ.ที่ปรึกษาหลัก

6370031332 : MAJOR ORAL AND MAXILLOFACIAL SURGERY

KEYWORD: Titanium, Resorbable plate and screws, BSSRO, Stability, Pharyngeal airway Phu Hnin Thet : A Retrospective study in Comparison of Skeletal Stability and Pharyngeal Airway Changes in Mandibular Prognathism after correction with Mandibular Setback Surgery using Two Different Types of Osteofixation Materials. Advisor: Dr. BOOSANA KABOOSAYA, D.D.S., Ph.D.

Objectives: This study compared the skeletal stability and pharyngeal airway changes after mandibular setback procedure using the titanium and resorbable plate and screws fixation.

Materials and Methods: 28 patients with mandibular prognathism being treated with bilateral sagittal split ramus osteotomy (BSSRO) were randomly selected from titanium and resorbable fixations. Analyses of lateral cephalometric x-rays were performed according to preoperative (T0), 1st week post-surgery (T1), 3-6 months post-surgery (T2) and 1-year post-surgery (T3). The horizontal measurement (BX), vertical measurement (BY), and angle measurement (SNB and Mandibular Plane Angle; MPA) were studied for skeletal stability. The pharyngeal airway changes were observed by nasopharynx (NOP), uvula (UOP), tongue (TOP) and epiglottis (EOP).

Results: There were no significant difference of mandibular setback in titanium (6.61 \pm 3.97 mm.) and resorbable groups (5.08 \pm 3.21 mm.). Significant MPA changes were found in both titanium and resorbable groups in 3-6 months post-surgery, but MPA still expressed significant changes in the resorbable group in 1-year post-surgery (2.29 \pm 0.59; *p-value*=0.006). The resorbable group was found significant EOP changes (-1.21 \pm 0.3 mm; *p-value*=0.02) in 3-6 months post-surgery, then gradually returned to no significant changes in 1-year post-surgery.

Conclusion: This study could be demonstrated that osteofixation with resorbableplates and screws was comparable to titanium in long-term pharyngeal airway dimension, butField of Study:Oral and Maxillofacial SurgeryStudent's SignatureAcademic Year:2021Advisor's Signature

ACKNOWLEDGEMENTS

I would like to express my deepest gratitude and sincere appreciation to my advisor, Dr. Boosana Kaboosaya who made this work possible for me. Her encouragement, guidance, advice, patience and understanding carried me through all stages of this journey. I considered myself extremely fortunate to be one of her students.

I wish to express my warmest gratitude to my program director, Assoc. Prof. Dr. Atiphan Pimkhoakham, for granting me this opportunity to study in Chulalongkorn University. His kindness, care, advices and guidance were endless for us.

I also would like to show my sincere appreciation to the members of examination committee; Assist. Prof. Dr. Paksinee Kamolratanakul, Dr. Prakan Thanasrisuebwong for their great advices on my research. I deeply appreciated the Chairman and staffs of Department of Radiology for providing lateral cephalometric radiographic images for my research.

Special thanks go to the Dean, faculty members, seniors, colleges, juniors, nurses and staffs of Department of Oral and Maxillofacial Surgery for the kindness and love during my time in Bangkok.

My appreciation is extended to Chulalongkorn University for granting me the ASEAN scholarship award. Without this grant, it is impossible to focus only on study here in Chulalongkorn University.

Finally, I would like to appreciate to all of my professors, teachers, seniors and colleges in Myanmar who were facing the hard situations and still supporting me to be able to accomplish this journey.

Last but not least, I would like to express my love and gratitude to my father, mother and sisters for their limitless support and encouragement through all of these years which always help me to overcome all of these difficulties.



TABLE OF CONTENTS

Pa	age
ABSTRACT (THAI)i	iii
ABSTRACT (ENGLISH)i	iv
ACKNOWLEDGEMENTS	V
TABLE OF CONTENTS	/ii
LIST of TABLESi	
LIST OF FIGURES	X
1. INTRODUCTION	1
1.1 Background and Rationale	
1.2 Research Question	
1.3 Research Objectives	3
1.4 Research Hypothesis.	
1.5 Benefit of our study	3
1.6 Limitations of our study	
1.7 Conceptual framework	4
2. LITERATURE REVIEWS	5
2.1 Dentofacial Skeletal Deformities	5
2.2 Orthognathic Surgery	6
2.3 Internal Fixation	8
2.4 Titanium Plate and Screws	8
2.5 Resorbable Plate and Screws	9
2.6 Stability and Relapse1	.2

2.7 Changes in Pharyngeal airway after Mandibular setback procedure	13
2.8 Osteofixation and Stability	14
3. MATERIAL AND METHODS	16
3.1 Research Methodology Framework	16
3.2 Study Design	17
3.3 Ethical Consideration	17
3.4 Materials	
3.4(a) Subjects	
3.4(b) Inclusion Criteria	17
3.4(c) Exclusion Criteria	18
3.4(d) Sample size calculation	
3.5 Methods	19
3.6 Measurement error analysis	27
3.7 Statistical Analysis	
4. RESULTS	29
5. DISCUSSION AND CONCLUSION	33
CHULALONGKORN UNIVERSITY 5.1 Discussion	33
5.2 Conclusion	
5.3 Further study	
REFERENCES	39
STATISTIC OUTPUT	48
VITA	59

LIST of TABLES

	Page
Table 1. Commercially available bioabsorbable internal fixation system	11
Table 2. Description of cephalometric reference points and line for skeletal stability	τy
evaluation	21
Table 3. Description of cephalometric parameters for skeletal stability evaluation.	22
Table 4. Description of cephalometric reference points and line for pharyngeal	
evaluation	24
Table 5. Description of cephalometric parameters for pharyngeal airway evaluation	ו 25
Table 6. Intraclass correlation coefficient test for assessing intra-examiner accuracy	.29
Table 7. Patient characteristic data (age, gender, amount of setback) of Titanium a	
Resorbable groups	30
Table 8. Comparison of initial cephalometric analyses (T0) between titanium and	
resorbable groups	30
Table 9. Comparison of surgical changes (T1-T0), 3-6 months post-surgery (T2-T1),	and
1-year post-surgery (T3-T1) between titanium and resorbable groups	32

LIST OF FIGURES

	Page
Figure 1. Conceptual framework of this research study	4
Figure 2. Modifications of BSSRO technique	7
Figure 3. Diagram describing the degradation process of PGA and PLA polymers and	Ł
copolymers	10
Figure 4. Proffit's Hierarchy of predictability and stability for orthognathic surgical	
procedure	12
Figure 5. Study flowchart design for this study	16
Figure 6. Sample size calculation using G Power 3.1 for testing two groups	19
Figure 7. Cephalometric points and linear measurement for skeletal stability	
evaluation	20
Figure 8. Angular measurement for skeletal stability	22
Figure 9. Lateral cephalometric parameters for pharyngeal airway evaluation	23
Figure 10. Photo scanned of conventional manual tracing in this study	26

Chulalongkorn University

1. INTRODUCTION

1.1 Background and Rationale

The desire of both orthodontists and maxillofacial surgeons to remedy the deformities of the maxillomandibular complex was an old urge since the 19th century. When jaw deformity with or without occlusal discrepancy was beyond the orthodontic treatment limits, the corrective surgery has been considered. The first known orthognathic surgery was the anterior mandibular subapical osteotomy and setback procedure using the intraoral approach by American Surgeon Simon P. Hullihen in 1849 (1). Since then, the evolution of surgical techniques for the correction of dentofacial skeletal deformities has been developed.

The advantages of rigid internal fixation had a major influence not only on patients but also on the surgeons performing the surgery. An internal fixation with metal plates and screws provided less morbidity, more comfort and shorter hospital stayed for the patients because the requirement for intermaxillary fixation (IMF) was markedly reduced (2). It also provided an earlier return of masticatory function, better patient's satisfaction, and significant improvement in oral health-related quality of life.

CHULALONGKORN UNIVERSITY

Titanium plates and screws have been considered as the gold standard for internal fixation in the field of oral and maxillofacial surgery, such as trauma management, orthognathic surgery, maxillofacial oncology and reconstruction. Although titanium osteosynthesis system was highly recommended for its excellent biocompatibility, good mechanical and chemical properties, it also has several potential drawbacks, including screw or plate migration, growth restriction, radiographic obstruction, subsequent imaging distortion, and physiologic or psychological need for removal with second surgery (3-5). Those limitations of titanium plates and screws had led to the innovation of biologically resorbable osteofixation materials for the purpose of osteofixation.

Bioabsorbable materials have several advantages over metallic based materials, which were reduced stress-shielding effect, absence of metal corrosion, no interference with a radiological evaluation due to their radiolucent properties, easily bendable with forceps at the room temperature and maintained the desired position without requiring a heating device, and did not disturb growth potential (4-7). Meanwhile, the surgeon's primary concern was postoperative skeletal stability, which was achieved by using bioabsorbable plates and screws.

Mandibular setback played an important role in skeletal relapse tendency due to upper airway, soft palate and tongue changes (8). An increase in muscle tension because of stretching of the suprahyoid musculature might be related to skeletal relapse was postulated. The stability after mandibular setback procedures remained the third most problematic issue among orthognathic surgery, especially during the first post-surgical year (9). Previous studies reported that pharyngeal airway was significantly reduced after mandibular setback surgery, and depletion was maintained over the long term (10, 11). Several cephalometric studies have been carried out to compare the mandibular stability obtained by titanium and resorbable materials with different material designs (12), or the same osteofixation technique (13-16).

However, no article investigated skeletal stability and pharyngeal airway changes in mandibular setback surgery using two different types of osteofixation materials. This study aimed to compare the cephalometric analysis of skeletal stability of the mandible and resultant airway changes evaluation, achieved using resorbable plates and screws compared with gold standard titanium.

1.2 Research Question

Are the skeletal stability and pharyngeal airway positional changes maintained by the bioabsorbable plates and screws fixation the same as that of titanium plates and screws fixation?

1.3 Research Objectives

- 1. To compare the skeletal stability after mandibular setback procedure between using the bioabsorbable plate and screws fixation and titanium plate and screws fixation
- 2. To analyze the long-term pharyngeal airway changes after mandibular setback procedure between using the bioabsorbable plate and screws fixation and titanium plate and screws fixation

1.4 Research Hypothesis

Skeletal stability and pharyngeal airway positional changes after mandibular setback procedure using bioabsorbable plates and screws fixation are maintained the same as that in using titanium plates and screws fixation

จุหาลงกรณ์มหาวิทยาลัย

1.5 Benefit of our study

This is the first study analyzing the oropharyngeal complex and comparing the skeletal stability provided by monocortical bioabsorbable plate and screws fixation in mandibular setback procedure and the cases fixed by gold standard monocortical titanium plate and screws in terms of cephalometric analysis. The results from this study provided evidence-based information related to skeletal stability and the long-term pharyngeal airway changes that might help in determining the usage of bioabsorbable plates and screws instead of titanium plates and screws in the future.

1.6 Limitations of our study

A few numbers of patients with resorbable plate and screws were available (14 patients).

1.7 Conceptual framework

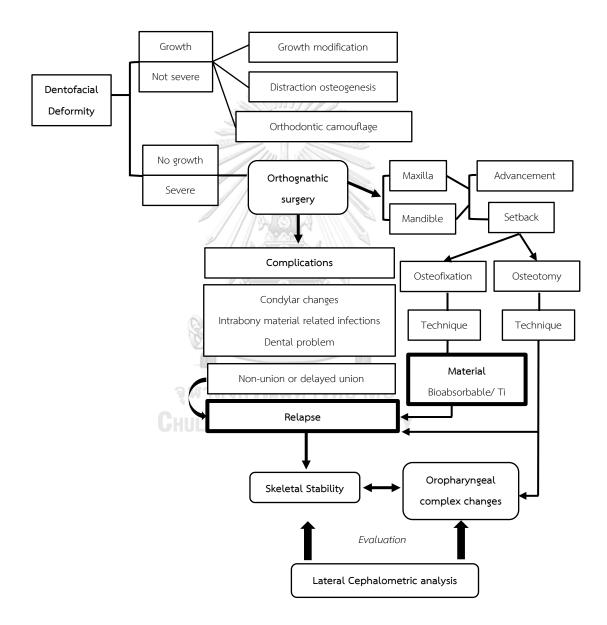

Figure 1. Conceptual framework of this research study

2. LITERATURE REVIEWS

2.1 Dentofacial Skeletal Deformities

The term dentofacial skeletal deformity was stated by Posnick JC (17) as a significant deviation from the normal proportions of the maxillomandibular complex that negatively affects the relationship of the teeth within the arch as well as the relationships of the arches with one another. The etiology of dentofacial skeletal deformities may be congenital, developmental, or acquired (traumatic) conditions. Disturbances in the normal growth pattern of various facial skeleton elements dismantle the anatomic proportions of the face resulting in aesthetic and functional impairments (18).

The prevalence and types of dentofacial skeletal deformities, especially mandibular prognathism, may vary among different racial groups and nationalities (19-22). Boeck et al. (19) reported that the most prevalent skeletal deformity in Brazilian patients was Class III skeletal malocclusion, with a higher incidence of asymmetry. Olkun et al. (20) pointed out that most Turkish patients with dentofacial deformity had Class III skeletal type. Similarly, Class III facial skeletal pattern was the most prevalent dentofacial deformity in Chinese and Caucasians (21). Ruslin et al. (22) also concluded that the mandibular prognathism with an open bite was the most common dentofacial deformity in South East Asian patients.

With dentofacial deformity, individuals have negative effects in functions such as malocclusion, breathing, chewing, swallowing, speaking and lip closure or posture. Dentofacial deformity not only adversely affects the anatomical structures like temporomandibular joints, periodontium, teeth but also causes the disturbances in the socio-psychological health status of the one being due to low self-esteem and decreased level of confidence (17). There were generally four dentofacial deformities treatment options according to the severity of malocclusion; growth modification, orthodontic treatment to compensate the jaw discrepancies, distraction osteogenesis and orthognathic surgery (23). In the absence of growth, beyond the limit of growth modification treatment, orthodontic treatment alone was not enough to improve the function and to obtain the desired esthetic appearance (23). Thereby, orthognathic surgery has become the most feasible option to correct the dentofacial deformity for the optimal results.

2.2 Orthognathic Surgery

Orthognathic surgery may be defined as repositioning the maxilla and/or mandible and/or their segments through a surgical approach to enhance the dentofacial function and appearance (in a stable manner) and health-related quality of life (24). The first mandibular osteotomy was performed by Hullihen in 1897 (24-26). After almost 50 years before, Blair (27) performed the first mandibular body osteotomy to correct of horizontal mandibular excess through an extraoral approach (17, 24, 26).

จุฬาลงกรณมหาวทยาลย

In the 1940s and 50s, the transition from an extraoral towards a complete intraoral approach for the mandibular ramus osteotomy had occurred (24). To obtain a broad bone-contacting surface for promoting stable bony union and avoid mandibular canal trauma, in 1953, Obwegeser (24, 28) performed sagittal split ramus osteotomy (SSRO) through an intraoral approach with better aesthetic outcomes. Further modifications were made to improve Obwegeser's SSRO by Dal Pont (29) in 1961, Hunsuck (1968) (30), and Epker (1977) (31) with the emphasis on decreasing relapse, promoting healing and minimizing complications (Figure 2) (24, 32).

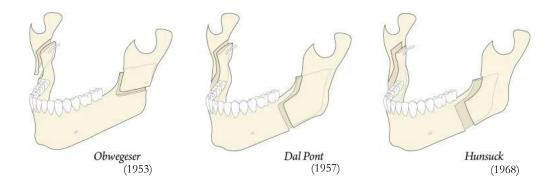

Figure 2. Modifications of BSSRO technique

Hunsuck (1968) modified the Obwegeser's sagittal split procedure by ending the medial horizontal osteotomy to just behind the lingula. In this technique, the potential for bleeding from the accidental cutting of the vessels posterior to the ramus was reduced (24, 26, 28, 32). In 1977, Epker advocated further refinements to the Hunsuck approach by suggesting a minimal soft tissue dissection on both sides of the ramus. As the proximal segment was not necessary to be repositioned, periosteum and masseter muscles should not be reflected from the mandibular ramus laterally and also pterygomasseteric sling should be remained attached to the posteroinferior border of the mandible.

By doing so, the vascular supply to the proximal segment was preserved and thus eliminated the occurrence of postoperative swelling, hemorrhage, nerve injury, bone resorption and loss of the gonial angle (24, 26, 32). After all of these modifications, the SSRO procedure has become a versatile technique for the correction of many dentofacial deformities. Using bilateral sagittal split ramus osteotomy (BSSRO), the mandible advancement, setback, rotation and closing of the open bite cases are possible to achieve better aesthetic outcomes with less chance of postoperative complications like nerve injury.

2.3 Internal Fixation

Restoring normal jaw function and improving facial appearance with long-term stability were the major goals of orthognathic surgery (22). After positioning the various elements of the dentofacial skeleton, it was important to maintain them in the planned surgical position during the healing process. Along with developing surgical techniques of osteotomy, types of fixation methods and materials used to stabilize the distal and proximal bone segments have also been improved. The main objectives of internal fixation usage after BSSRO were to facilitate rapid bone healing, initiate mandibular function as soon as possible and minimize relapse (33, 34). Plate and screws application in orthognathic surgery also promoted patient safety because the airway can be easily secured in the critical postoperative phase after extubation (25).

Two major internal fixation methods have been used in orthognathic surgery in recent years; monocortical and bicortical plate and screws (33-35). Plate fixation with monocortical screws provided some benefits over bicortical screws such as reducing the occurrence of inferior alveolar nerve injury, avoidance of visible scars on the face or neck or through trans-cutaneous drilling, and prevention of mandibular condyles rotation (35). No statistically significant differences in postsurgical skeletal stability between monocortical osteosynthesis and bicortical osteosynthesis after BSSRO had also been reported (33-35).

2.4 Titanium Plate and Screws

Osteofixation with metal plate and screws have been used widely in the reconstructive treatment in traumatology, orthognathic surgery and maxillofacial oncology. Stainless steel materials had been used before titanium alloys has been replaced in the 1990s due to the superior corrosion resistance, lower stiffness,

enhanced diagnostic imaging compatibility (40% less magnetic resonance imaging interference than stainless steel) (36) and its biocompatibility (5, 37).

Several authors have reported about the drawbacks of titanium osteosynthesis, including infection (37-40), palpability (38-40), thermal sensitivity, screw loosening (38), artifact in imaging, interference with radiotherapy (41), and growth disturbances (42, 43). Titanium plate and screws have to be removed when it becomes symptomatic. Generally, the two main reasons for removal were removal due to plate related complications (infection or hardware failure) and removal due to subjective discomfort (palpability, sensitivity to cold, patient's discomfort about having foreign objects in the body) (4, 5, 38). Kuhlefelt et al. (38) and Bhatt et al. (40) reported about the elective removal of asymptomatic titanium plates and screws due to the patient's request. The requirement of second-time surgery for plate removal is time- and cost-consuming for the patient (3).

2.5 Resorbable Plate and Screws

The first bioabsorbable materials used for internal fixation of maxillofacial skeletal fractures was in 1971 (4, 44). In the field of orthognathic surgery, its use was first reported in 1998 (45). Since then, oral and maxillofacial surgeons are increasingly using bioabsorbable materials due to their biologically absorbable properties, eliminating the potential need for a subsequent operation to remove metal devices.

Bioabsorbable signified not only biodegradation but also the presence of osteoconduction stimulation. The ideal bioabsorbable material should have enough support for bone healing, restore adequate intrinsic bone strength, copolymers should not cause local or systemic side effects, the size must be small and must be applicable at the various maxillofacial bone sites and resorb completely once the healing process was finished (46, 47). The benefits of bioabsorbable fixation materials included an absence of metal particles accumulation and metal corrosion in tissues, no disturbance in radiographs due to their radiolucent properties and prevention of osteoporosis by its low stress-shielding effect due to initial bearing of a smaller load and gradual transferring of the functional load to the healing bone during degradation process (6, 44, 48). Usage of the bioabsorbable plate and screws fixation in pediatric patients had been reported that there were no growth disturbances (47). The most significant benefit of the bioabsorbable plate and screws was the obviation of the need for a patient to undergo a second-stage removal surgery.

Generally, there are two sequential phases in the degradation process of bioabsorbable materials: the hydrolysis phase and the metabolic phase. As soon as the material was implanted, the hydrolytic degradation of poly-L-lactic acid (PLA) and polyglycolic acid (PGA) occurs by the diffusion of water molecules into the polymer chains resulting in-separated smaller polymer fragments which are glycolic acid and lactic acid monomers. They are phagocytized by macrophages and transported into the liver for the metabolic phase. They enter the Krebs citric acid cycle and produce carbon dioxide (CO₂) and water (H₂O) as the end products. The main route of breakdown products elimination is through respiration and, to a lesser extent, in urine and feces (Figure 3) (49, 50).

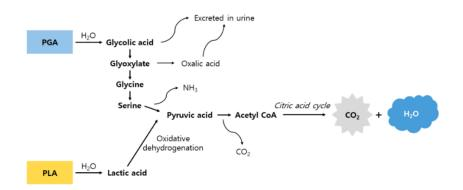

Figure 3. Diagram describing the degradation process of PGA and PLA polymers and copolymers

The rate of the degradation process is influenced by the bioabsorbable copolymer's crystallinity, porosity, and molecular weight. If the degradation process is rapid and the host cannot remove acidic metabolites, the local tissue pH will be decreased. The acidic environment is unfavorable for the healing process and thus leads to local tissue inflammatory reactions (51). The combination of copolymers has been designed to adjust the resorption time and maintain the desired strength of the bioabsorbable materials (Table 1).

Product	Manufacturer	Composition (%)	Resorption time
LactoSorb	Walter Lorenz	PLLA (82); PGA (18)	6-12 months
	Surgical Inc.		
Rapidsorb	DePuy Synthes	PLLA (85); PGA (15)	12 months
PolyMax RAPID	Synthes	PLLA (85); PGA (15)	12 months
ResorbX	KLS martin	PLLA (50); PDLLA (50)	12-30 months
Macropore	Medtronic	PLLA (70); PDLLA (30)	1-3 years
Bionx	Bionx Implants Inc.	PLLA (70); PDLLA (30)	1-2 years
BiosorbFX	Bionix Implants	PLLA (70); PDLLA (30)	2-3 years
PolyMax	Synthes	PLLA (70); PDLLA (30)	2 years
Resomer	Evonik	PLLA (70); PDLLA (30)	2-3 years
Resorbable	Synthes	PLLA (70); PDLLA (30)	1-6 years
fixation system			
Delta System	Stryker-Leibinger	PLLA (85); PDLLA (5); PGA	1.5-3 years
		(10)	
OsteotransMx	Takiron	u-HA (30-40); PLLA (60-70)	4.5-5.5 years
Inion CPS	Inion Inc.	PLLA; PDLLA; TMC	1-2 years

Table 1. Commercially available bioabsorbable internal fixation system

PLLA, poly-L-lactic acid; PGA, polyglycolic acid; PDLLA, poly-DL-lactic acid; u-HA, unsintered hydroxyapatite; TMC, trimethylene carbonate.

2.6 Stability and Relapse

According to Proffit's hierarchy of post-surgical stability (Figure 4), mandibular setback procedures remained the third most problematic procedure among other orthognathic surgeries (9). After isolated mandibular setback procedure, 40-50% of patients experienced 2-4 mm of post-surgical change, and more than 4 mm of change in 20% (52).

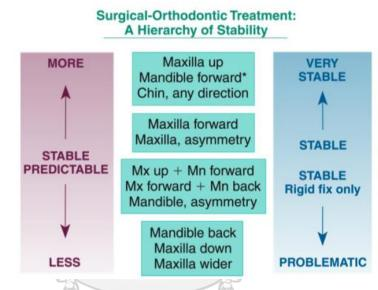

Figure 4. Proffit's Hierarchy of predictability and stability for orthognathic surgical

Stability can be described as the maintenance of the skeletal and associated dental components in the surgically placed new position over time. Failure to maintain stability will lead to relapse. If the mean of skeletal components' position after surgery has changed more than 2mm, it was considered a clinically significant relapse. Most of the relapse occurred during the first 6 months after surgery (53-55). Both horizontal and vertical measurements should be evaluated to analyze the relapse of mandibular surgery (56).

Factors influencing the stability of BSSRO could be generally categorized into surgical factor, patient factor and orthodontic factor. Surgical factors included magnitude and direction of skeletal movement, proper seating of condyles and method of bone fixation. For the patient factors, gender and age of the patient (remaining growth and remodeling), pre-surgical skeletal pattern (high mandibular plane angle with mandibular hypoplasia), soft tissue and muscle tension (tongue, suprahyoid muscles) and temporomandibular joint impairment were involved. In addition, pre-and post-surgical orthodontic alignment and change of occlusal plane also played a role in postoperative stability (8, 57).

Skeletal stability and skeletal changes after orthognathic surgery can be assessed in 2-dimensional measurements using posteroanterior cephalograms, panoramic radiographs, and lateral cephalograms. Lateral cephalometric radiographs remained a useful imaging method to evaluate the hard and soft tissues of craniomaxillofacial regions, as well as the pharyngeal airway (58). Cephalometric analysis for skeletal stability should be made on bony structures because of inconsistency in locating the soft tissue points (59, 60). Most studies investigated the skeletal relapse after mandibular setback surgery using B-point, menton and pogonion as the reference landmarks on the mandible (12-14, 16, 35).

ุหาลงกรณ์มหาวิทยาลัย

2.7 Changes in Pharyngeal airway after Mandibular setback procedure

In mandibular setback surgery, along with the posterior positioning of the osteotomized mandible (distal segment), posterior displacement of the tongue, suprahyoid muscles attaching to the mandible and hyoid bone resulted in the narrowing of the pharyngeal airway space immediately after the surgery (61). Postoperative positional changes of the hyoid bone might affect the skeletal stability and the pharyngeal airway morphology by disturbing the balance within the head and neck musculature (62).

Several studies reported the changes in the pharyngeal airway after mandibular setback surgery (61-64). Eggensperger et al. (62) concluded that then

narrowing of the upper and middle pharyngeal airways seemed to continue for a long time (12 years observation period) after surgery while the narrowed lower pharyngeal airway remained unchanged from the postoperative first year. In contrast, Choi et al. (64) reported that the narrowed pharyngeal airway immediately after mandibular setback surgery gradually increased in anteroposterior dimension within postoperative 6 months but not to the full recovery condition. It could be inferred that the amount of mandibular setback significantly affected the airway changes.

2.8 Osteofixation and Stability

Many studies had been done to analyze the postoperative skeletal stability after mandibular setback surgery using different types of osteofixation. Park et al. (12) investigated the long-term stability of bioabsorbable mesh and titanium miniplate by observing point B on lateral cephalograms. It was concluded that applying bioabsorbable mesh and screws fixation after mandibular setback with BSSRO provided better stability in the horizontal plane than titanium miniplate and screws.

Meanwhile, Paeng et al. (14) and Harada et al. (16) studied about skeletal stability provided by bicortical resorbable and titanium screws. The former researcher observed the horizontal relapse with B point and vertical relapse with menton while the latter with B point and pogonion in both horizontal and vertical aspects. Both studies concluded that the presence of greater relapse tendency during first 6 months after surgery in resorbable bicortical screws due to the lower physical strength than titanium materials.

The directions of rotation of proximal and distal segments were also made in linear measurement analysis. Increased relapse tendency for clockwise rotation of distal segments had been reported in resorbable bicortical screws primarily if more counterclockwise rotation during surgery was conducted (13). It has still been questioned about the stability supported by the resorbable plate and screws in mandibular setback procedure, which was the main concern by maxillofacial surgeons after orthognathic surgery. As far as our knowledge, there has been no study comparing the skeletal stability after correction of the prognathic mandible with BSSRO using monocortical titanium and bioabsorbable miniplate and screws in terms of both cephalometric analysis and related pharyngeal airway changes evaluation.



Chulalongkorn University

3. MATERIAL AND METHODS

3.1 Research Methodology Framework

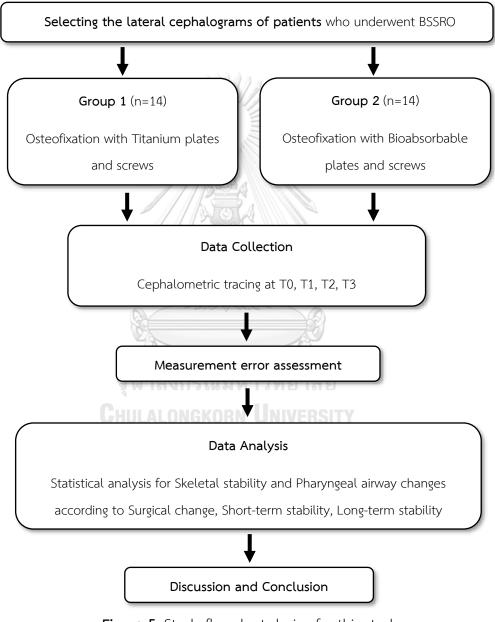

Figure 5. Study flowchart design for this study

3.2 Study Design

This is a retrospective study using the lateral cephalometric radiographs of mandibular prognathic patients.

3.3 Ethical Consideration

Our research was approved by The Human Research Ethical Committee of the Faculty of Dentistry, Chulalongkorn University, Bangkok, Thailand (HREC-DCU 2021-026) on July 9, 2021. (Letter No. 031/2021)

3.4 Materials

3.4(a) Subjects

Patients included in this study underwent the mandibular setback surgery by BSSRO surgical technique, fixed with 2 titanium or resorbable plate and screws on each side of the mandible at the Department of Oral and Maxillofacial Surgery, Faculty of Dentistry, Chulalongkorn University, Thailand between December 2015 and November 2018. Lateral cephalometric radiographs of those patients were randomly collected.

3.4(b) Inclusion Criteria

(determined from lateral cephalometric analysis of the radiographic images)

- 1. Mandibular prognathism with or without facial asymmetry
- 2. Adult patients (aged > 18 years)
- 3. Patients who received orthodontic treatment accompanied with orthognathic surgery

- 4. Patients who received only mandibular setback surgery using modified Epker technique (31) and pterygomasseteric sling was completely stripped
- 5. Patients who received rigid intermaxillary fixation for 2 weeks

postoperatively

3.4(c) Exclusion Criteria

- 1. Patients with craniofacial syndromes such as cleft lip and palate, hemifacial microsomia (Goldenhar syndrome), Crouzon's syndrome, and Treacher Collin syndrome
- 2. Evidence of previous maxillofacial trauma
- 3. Patients who received bimaxillary surgery or Le Fort I osteotomy
- 4. Patients who received genioplasty

3.4(d) Sample size calculation

The output of the sample size calculation was referred to Oba et al. (13) using G Power 3.1 for testing two groups (t-tests, Means: Wilcoxon-Mann-Whitney test (two groups), two tails) (Figure 4). The sample size was 26, and then plus 15 % of compensation for dropout. Thus, the total number size was 30.

Mean in group 1 (μ_1) = 2.61, SD. In group 1 (σ_1) = 0.49

Mean in group 2 (μ_2) = 1.79, SD. In group 2 (σ_2) = 0.69

Effect size = 1.37, Ratio (r) = 1.00, Alpha (σ) = 0.05, Power (1- β) = 0.9

Sample size: Group 1 (n_1) = 13. Group 2 (n_2) = 13

Plus 15 % of compensation for dropout \sim 4

Total sample size = 26+4 = 30

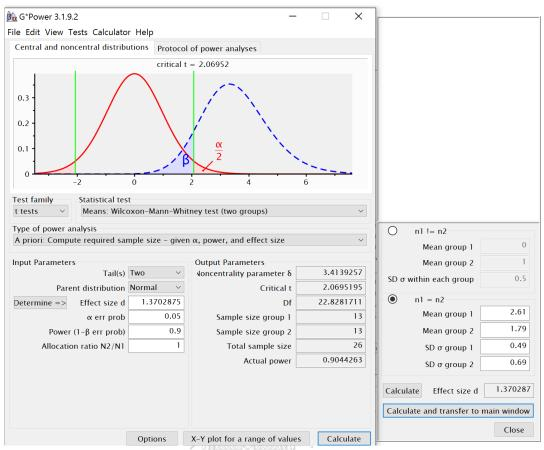

Figure 6. Sample size calculation using G Power 3.1 for testing two groups (t-tests, Means: Wilcoxon-Mann-Whitney test (two groups), two tails)

3.5 Methods

จุหาลงกรณมหาวทยาลย

According to the inclusive and exclusive criteria, the lateral cephalometric radiographs were randomly retrospective picked-up and evaluated by 1 investigator with conventional cephalometric tracing method on acetate paper concerning the planned timeline for analysis and recorded onto each patient's record form.

Timeline for Cephalometric analysis:

- TO Before surgery
- T1 Within 1 week post-surgery
- T2 Within 3-6 months post-surgery
- T3 After 1 year post-surgery

The hospital number, age, gender and amount of mandibular setback (difference of BX_{T1} and BX_{T0}) were recorded from all patients. Cephalometric landmarks for skeletal stability evaluation were chosen similar to those in the study by Hsu et al. (35) (Figure 7-8, Table 2-3) and for pharyngeal airway evaluation, parameters were chosen according to the study previously reported by Cheng JH et al. (65) (Figure 9, Table 4-5).

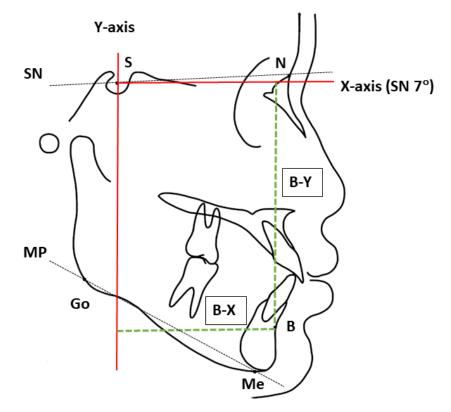

Figure 7. Cephalometric points and linear measurement for skeletal stability evaluation

Reference	Description
Point	
Sella (S)	Center of sella turcica
Nasion (N)	Most anterior point on the frontal nasal suture in the midsagittal
	plane
Point B	The innermost point on the contour of the mandible between the
	incisor and the bony chin
Menton (Me)	The most inferior point on the mandibular symphysis in the
	midline
Gonion (Go)	The point on the curvature of the angle of the mandible located
	by bisecting the angle formed by the lines tangent to the posterior
	ramus and the inferior border of the mandible
Line	
SN	Connecting of point S and point N
X-axis	Indicated 7° below SN
Y-axis	Perpendicular with X-axis through S
MP	Connecting of point Go and point Me

 Table 2. Description of cephalometric reference points and line for skeletal stability

 evaluation

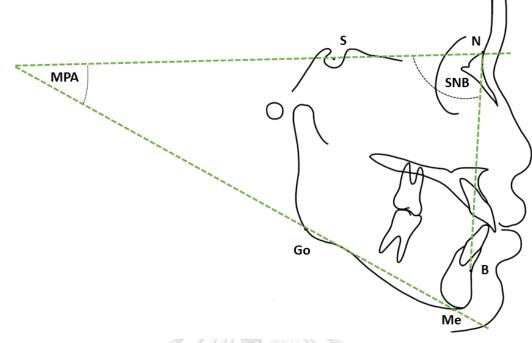

Figure 8. Angular measurement for skeletal stability

Parameters	A second	Description
Horizontal	B-X	Perpendicular line from point B to Y-axis
measurement		
Vertical	^{B-Y} มุหาลงกรถ	Perpendicular line from point B to X-axis
measurement		CORN UNIVERSITY
Angular	SNB	Angle between SN line and a line drawn
measurement		through N and point B
	Mandibular	Angle between SN line and MP line
	plane angle	
	(MPA)	

Table 3. Description of cephalometric parameters for skeletal stability evaluation

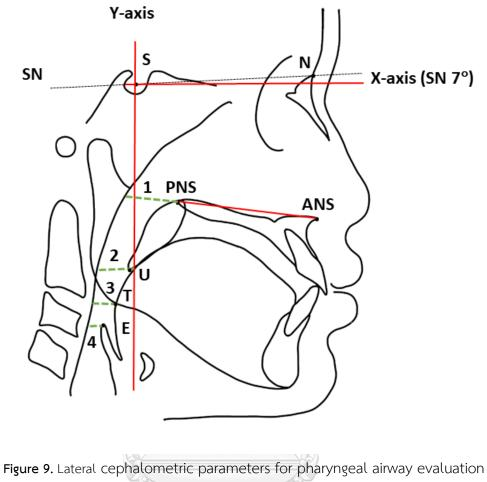

 Table 4. Description of cephalometric reference points and line for pharyngeal

 evaluation

Reference	Description	
Point		
Sella (S)	Center of sella turcica	
Nasion (N)	Most anterior point on the frontal nasal suture in the	
	midsagittal plane	
Anterior nasal	A point projection at the anterior extremity of the	
spine (ANS)	intermaxillary suture	
Posterior nasal	A point formed by medial ends of the horizontal processes	
spine (PNS)	of the palatine bones at the posterior of hard palate	
Uvula (U)	Tip of uvula	
Tongue (T)	Posterior tongue	
Epiglottis (E)	Tip of epiglottis	
Line		
SN	Connecting of point S and point N	
X-axis	Indicated 7 [°] below SN	
Y-axis	Perpendicular with X-axis through S	
ANS-PNS	Connecting of point ANS and point PNS (ANS-PNS plane)	

 Table 5. Description of cephalometric parameters for pharyngeal airway evaluation

Parameters	Description	
Nasopharyngeal	Distance between PNS along ANS-PNS plane intersecting	
airway (NOP; 1)	the pharyngeal wall	
Uvula-pharyngeal	Distance between the tip of uvula (perpendicular to Y-	
wall (UOP; 2)	axis) to the pharyngeal wall	
Tongue-pharyngeal	Shortest distance between posterior tongue to the	
wall (TOP; 3)	pharyngeal wall	
Epiglottis-	Distance between epiglottis (parallel to X-axis) to the	
pharyngeal wall	pharyngeal wall	
(EOP; 4)		

AGA

The conventional manual cephalometric tracing method was used in this study and prepared as followed. On INFINITT Radiologists PACS software, lateral cephalometric radiographs were saved into JPEG format possessing 300 dpi resolution images. Image files were imported into Microsoft Office Publisher software and the images' sizes were calibrated according to the dimensions of the original printed lateral cephalometric radiographic films. After setting up, the images were printed onto 85 grams of A4 paper and then 0.003 inches thick acetate tracing papers (G&H Orthodontics) were adapted on each of the printed A4 papers. 0.5 mm 2B lead mechanical pencil and eraser were used in tracing landmarks and outlines (Figure 10). Linear and angular measurements were collected by using a millimeter ruler and protractor with the help of the nearest 0.5 mm and 0.5 degrees, respectively. All measurements were recorded in a Microsoft Excel spreadsheet.

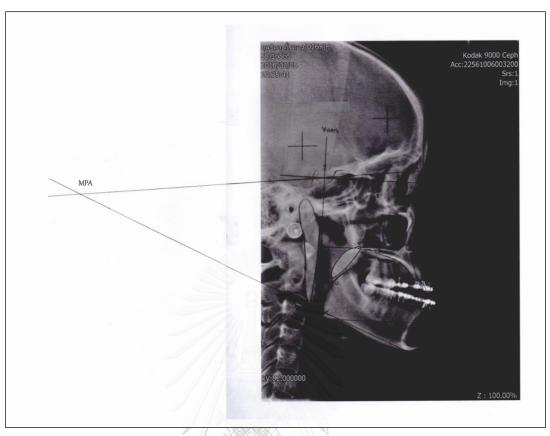

Figure 10. Photo scanned of conventional manual tracing in this study

For the skeletal stability evaluation, examinations of B point in linear measurement (mm) to horizontal and vertical reference lines were performed. Horizontal measurement (B-X) indicated the anteroposterior position of the mandible and vertical measurement (B-Y) indicated the vertical position of the mandible. Angular measurements were performed using SNB and MPA (Mandibular plane angle). For the pharyngeal airway evaluation, examinations of 4 airway lengths; nasopharyngeal airway (NOP), uvula-pharyngeal wall (UOP), tongue-pharyngeal wall (TOP), and epiglottis-pharyngeal wall (EOP) were made.

Comparisons between different timelines were studied according to;

- Between T1 and T0 (T1-T0) indicated a surgical change
- Between T2 and T1 (T2-T1) indicated a short-term stability
- Between T3 and T1 (T3-T1) indicated a long-term stability

A comparison of surgical change, a short-term stability and a long-term stability by all the measurement (B-X, B-Y, SNB, MPA, NOP, UOP, TOP, and EOP) were made between titanium and bioabsorbable groups.

3.6 Measurement error analysis

The accidental error of measurements was assessed by randomly selected the 5 titanium patients and 5 resorbable patients (total 40 lateral cephalograms) which were approximately 36% of total sample size. All the parameters were retraced and re-measured for a second time by the same examiner on the 10th day after the first measurement to ensure the intra-examiner accuracy (15). The intraclass correlation coefficient test based on 95% confident interval was applied.

3.7 Statistical Analysis

All data were analyzed by using the statistical software IBM SPSS version 26.0 (IBM Co., NY, USA). The normality of the data distribution was assessed by the Shapiro-Wilk test (n<50). Nonparametric tests were chosen to analyze the parameters because the normality was not obtained in the data showing movement between periods assessed. The differences in age and amount of setback between titanium and resorbable groups were analyzed by Mann Whitney U test. Fisher's Exact test was used for determining the association between gender and type of osteofixation usage. The initial measurement (T0) of all parameters were compared between titanium and resorbable group by using the Mann-Whitney U test. To analyze each parameter during surgical changes (T1-T0), short-term stability (T2-T1) and long-term stability (T3-T1) of the same patients in both groups (titanium, resorbable), Wilcoxon Signed Ranked test was used. The results were analyzed at a maximum level of significance of 5% which means that the values with a *p-value* less than 0.05 rejected the null hypothesis that there were no significant changes between the

preoperative and postoperative periods (T1-T0) and between the two postoperative periods (T2-T1, T3-T1) for each measurement in both groups (titanium, resorbable). Intraclass correlation coefficient was used to determine the intra-examiner variance.



Chulalongkorn University

4. RESULTS

The intra-class correlation coefficients for intra-rater repeatability of skeletal and pharyngeal airway parameters ranged from 0.905 to 0.994, indicating excellent reliability (Table 6).

Parameters	Intraclass Correlation	95% Confidence Interval		
		Lower Bound	Upper Bound	
BX	0.994	0.989	0.997	
BY	0.991	0.982	0.995	
SNB	0.980	0.946	0.991	
MPA	0.990	0.982	0.995	
NOP	0.905	0.821	0.950	
UOP	0.974	0.950	0.986	
TOP	0.986	0.973	0.992	
EOP	0.994	0.989	0.997	

Table 6. Intraclass correlation coefficient test for assessing intra-examiner accuracy

จุหาลงกรณ์มหาวิทยาลัย

Regarding our inclusion and exclusion criteria, 14 patients of titanium and 14 patients of resorbable groups were included. The demographic data (age, amount of setback, gender) were described in Table 7. The age, gender, and setback amount between the 2 groups did not show statistically significant differences. At the presurgical stage (T0), there were no statistically significant differences between titanium and resorbable groups in all parameters (skeletal and pharyngeal) (Table 8). **Table 7.** Patient characteristic data (age, gender, amount of setback) of Titanium andResorbable groups

(o p-value by Mann-Whitney U test, b p-value by Fisher's Exact test, significant at p value < 0.05)

	Titanium group	Resorbable group	p-value
	(n=14)	(n=14)	
Age (Mean±SD; year)	26.79±4.17	25.29±4.08	0.369 ^a
Gender (Male/Female)	4/10	3/11	1.000 ^b
Amount of setback	6.61±3.97	5.36±3.26	0.357 ^a
(Mean±SD; mm)			

SD = Standard deviation, mm = Millimeter

 Table 8. Comparison of initial cephalometric analyses (T0) between titanium and resorbable groups

(p-value by Mann-Whitney U Test, significant at p-value < 0.05)

	Titanium group	NResorbable group	
((n=13)	(n=13)	
Parameters (mm)	Mean±SD	Mean±SD	p-value
Skeletal parameters	ພາວມດຽວໂມນາວີນ	A RID O RI	
BX	73±7.25	68.82±8.79	0.260
BY	91.57±5.85	92.61±6.33	0.549
SNB	86.93±3.48	84.50±3.99	0.127
MPA	33.07±5.17	36.64±5.96	0.093
Pharyngeal parameters			
NOP	24.14±3.83	23.79±3.49	0.817
UOP	11.46±2.55	9.82±1.78	0.058
ТОР	12.96±3.68	11.14±3.98	0.127
EOP	7.71±2.68	7.43±2.54	1.000

SD = Standard deviation, mm = Millimeter

After the mandibular setback surgery (T1-T0), BX was significantly moved posteriorly in both groups. BY also showed a significant change of vertical reduction in the titanium group, but the difference was not significant in the resorbable group. In angular changes, SNB was significantly decreased in both groups (p-value < 0.01), while statistically significant changes were not seen in MPA. In pharyngeal airway changes, all of the pharyngeal airway parameters revealed no significant differences in both groups (Table 9).

At short-term stability (T2-T1), BX moved to a horizontally anterior position in both groups; however, the statistically significant change was only detected in the resorbable group. Vertical reduction of BY was also found in both groups, but the changes were not statistically significant. Regarding the angular changes, titanium group showed statistically significant differences in SNB. Meanwhile, MPA showed statistically significant differences in both groups. All pharyngeal parameters moved in the horizontal dimension, but no statistical significance except a significant reduction of EOP was only seen in the resorbable group (Table 9).

Significant changes were only apparent at long-term stability (T3-T1) in B-X of the titanium group and in angular measurements. While SNB was increased in the titanium group, the resorbable group had MPA widening. Statistically significant changes were not found in other parameters, such as linear changes in B-Y and pharyngeal airway changes (Table 9). There were no significant pharyngeal airway changes after the mandibular setback procedure in both titanium and resorbable groups.

Table 9. Comparison of surgical changes (T1-T0), 3-6 months post-surgery (T2-T1),and 1-year post-surgery (T3-T1) between titanium and resorbable groups(p-value by Wilcoxon Signed Ranks Test, *significant at p-value < 0.05, **significant atp-value < 0.01)

		Surgical changes		3-6 months	post-surgery	1-year po	ost-surgery
		(T1-	-T0)	(Т2	(T2-T1)		-T1)
		Titanium	Resorbable	Titanium	Resorbable	Titanium	Resorbable
Skelet	tal paramet	ers					
BX	Diff	-6.607±3.97	-5.357±3.26	0.786±1.46	1.179±1.50	1.264±1.77	1.071±2.23
	p-value	0.001**	0.001**	0.073	0.012*	0.035*	0.102
BY	Diff	-1.464±2.01	-0.121±2.41	-0.793±2.41	-0.293±2.81	-0.979±1.99	-1.357±3.93
	p-value	0.012*	0.893	0.262	0.694	0.083	0.505
SNB	Diff	-4±2.38	-2.871±2.77	0.643±0.97	0.621±1.50	0.823±1.05	0.621±1.72
	p-value	0.001**	0.004**	0.034*	0.123	0.011*	0.192
MPA	Diff	-0.143±1.96	0.471±1.84	0.857±1.43	2.093±2.14	0.25±1.11	2.286±2.28
	p-value	0.832	0.246	0.039*	0.006**	0.407	0.006**
Phary	ngeal paran	neters					
NOP	Diff	-0.036±2.03	-0.107±3.13	0.286±1.49	-0.607±1.86	0.464±2.48	0.857±2.16
	p-value	0.719	0.725	0.473	0.243	0.562	0.219
UOP	Diff	-0.964±2.84	0.143±2.57	-0.286±3.4	-1.164±2.2	-0.286±3.77	-1.036±2.16
	p-value	0.132	0.972	0.806	0.073	0.861	0.097
TOP	Diff	-1.357±3.21	-1.107±2.82	0.036±2.94	-0.393±2.07	0.143±3.99	0±2.56
	p-value	0.157	0.171	0.680	0.504	0.255	0.888
EOP	Diff	-0.071±3.59	0.036±1.46	-0.893±3.55	-1.214±1.54	-0.857±4.12	-0.321±2.31
	p-value	0.779	1.000	0.642	0.02*	0.789	0.753

" - " indicated the movement to left (posterior) or upward

5. DISCUSSION AND CONCLUSION

5.1 Discussion

As the titanium plate and screws were considered as a gold standard in oral and maxillofacial osteofixation procedures, the surgeons preferred using them to provide proven postoperative stability and good biocompatibility. Many clinical studies have been conducted on the improved skeletal stability of resorbable plates and screws, but no previous studies mention pharyngeal airway changes. This retrospective study highlighted the stability of the resorbable osteofixation system in orthognathic surgery, which could be used as a reliable alternative to the titanium system, especially for the era of oral and maxillofacial surgeries in which secondary operation for plate removal is not favored.

In this study, a total of 28 patients were included. The age, gender, and amount of setback were not statistically significant between titanium and resorbable groups. The horizontal relapse was analyzed with B point and vertical relapse with Me point. All of the patients' skeletal characteristics and pharyngeal airway measurements before surgery also did not show any significant differences between titanium and resorbable plate and screws.

In this study, the skeletal relapses; the horizontal relapse was analyzed with B point and vertical relapse with Me point, were observed after surgery. Especially, the B-X significantly moved forward from the surgically planned position in resorbable group in first 3-6 months, while the titanium group significantly moved forward from the surgically planned position in 1 year post-surgery. These similar results were also shown in several studies. Paeng et al. (14) observed the horizontal relapse with B point and vertical relapse with Menton. Harada et al. (16) observed the horizontal relapse tendency during the first 6 months after surgery in resorbable

bicortical screws. While Landes et al. (66) observed the horizontal relapse with B point and vertical relapse with Gonial angle and found higher relapse in titanium group (the mean follow-up was 24±22 months). Additionally, Park YW et al. (67) observed the horizontal and vertical relapse with B point and demonstrated inferior long-term skeletal stability (2-year postoperative) in titanium compared with resorbable fixation.

Our study found SNB angle changes (immediate to 1-year postoperative) 0.82±0.3 in titanium group and 0.62±0.02 in resorbable group. Rao et al. (68) also correspondingly found constant SNB angle changes (0.8-1.2) in titanium plate and screw fixation through 1-year follow-up. Skeletal changes were noticed significantly in cephalometry but was clinically insignificant. Admitting the use of plates and screws to provide rigid skeletal fixation, the minor movements of the fragments can occur during bone remodeling. If it was not clinically significant, the extra intervention was not necessary.

Park et al. (12) explained the mandibular plane angle change at 6 months post-surgery that seem to indicate complex results of segmental remodeling, adaptive change of temporomandibular joints (proximal segment), and postoperative orthodontics. A recent article found significant mandibular plane angle (MPA) changes in both titanium and resorbable groups in short-term stability, but MPA expressed significantly different in the only resorbable group 1-year post-surgery. Likewise, the previous study (14) proposed that the resorbable fixation showed lesser stable results vertically and more open bite tendency than the titanium. These findings indicated that the resorbable plate and screws provide less vertical stability than titanium, leading to an open bite tendency in long-term measurement. It was suggested that when resorbable plates and screws were used, elastic traction (14) or intermaxillary fixation (69) may be necessary to stabilize the bony segments in the early postoperative period. When the bilateral sagittal split osteotomy (BSSRO) was performed to correct mandibular prognathism, the anatomical structures at the tongue base that were attached to the mandible and form part of the upper airway were also re-positioned. An upper airway of the immediate mandibular setback procedure was expected to be reduced, but long-term airway changes remained controversial. Enacar et al. (70) revealed that reduction of the hypopharyngeal airway after mandibular setback could be permanent. Meanwhile, On et al. (71) stated that the narrowing of the oropharynx recovered to 2.0 mm. at 6 months after surgery. The recovery airway space might be affected by the re-position of the hyoid bone to return to its preoperative position though it never regained its original (72).

However, previous studies have investigated upper airway changes in the titanium system. This recent article was the first report considering upper airway changes in resorbable fixation compared to titanium. Preoperatively, no significant differences in all pharyngeal airway dimensions were observed between titanium and resorbable fixations. NOP, UOP and TOP did not exhibit significant differences in surgical changes, 3-6 months post-surgery and 1-year post-surgery, both titanium and resorbable groups. Remarkably, the resorbable group was discovered to have significant EOP changes within 3-6 months post-surgery, then gradually returned to no changes in 1-year post-surgery. This finding was consistent with the previous study that the airway dimension changes following mandibular setback surgery recovered during short-term follow-up and maintained during the long-term follow-up (73).

Eppley (4) described the author's 10-year experience in using resorbable plates and screws in selected orthognathic cases, as well as a comprehensive review of related material. He stated that the surgical technique for resorbable plates and screws was insignificant between maxilla and mandible in dentofacial deformities as a deviation from normal facial proportions and dental relationships. Nevertheless, the exclusion criteria for using this resorbable material included a cleft or craniofacial deformity condition, when the maxilla needed to be segmentized, the maxilla advancement required more than 5mm, and the mandibular advancement required more than 15 mm. Shand and Heggie (74) also summarized that the surgical technique and case selection have a vital role in the clinical success of resorbable fixation in orthognathic surgery.

The most significant benefit of the bioabsorbable plate and screws was the obviation of the need for a patient to undergo a second-stage removal surgery (75, 76). The other benefits of bioabsorbable fixation materials included an absence of metal particles accumulation and metal corrosion in tissues, and no disturbance in radiographs due to their radiolucent properties. Resorbable materials could provide prevention of osteoporosis by their low stress-shielding effect due to the initial bearing of a smaller load and gradual transferring of the functional load to the healing bone during the degradation process (4, 48). Furthermore, usage of the bioabsorbable plate and screws fixation in patients requiring routine CT or MRI imaging to follow tumor status or pediatric patients had been reported that there were no growth disturbances (47).

Despite the potential advantages, it was essential to note that resorbable plates and screws fixation systems were more expensive than conventional titanium systems, the most significant deterrent to its wider use. The absorbable type was also a more complicated fixation and a more technique sensitive. Heat adaptation was required to be bent and shaped to the bone surface because each polymer's glass transition temperature was specified. Below setting temperature, the polymers were stiff and brittle, whereas, above setting temperature, they behaved like a rubber (77). Placement of resorbable screws required pre-tapping of the drilled hole led to increased operating time (78).

According to Maurus et al. (2004), among 3 basically utilized biodegradable polymers, polyglycolic acid (PGA) was found to produce more acidic breakdown products than polylactic acid (PLA) or polydioxanone (PDS), which have led to inflammatory reactions to the surrounding tissues as it degrades rapidly via the hydrolytic process. Altering the ratio of PGA to PLA has a beneficially effect on the degradation rates and mechanical properties of bioabsorbable materials. PLA-PGA copolymers degrade more rapidly than L-PLA or DL-PLA, which do-not have rapid degradation properties, and it also does not release acidic breakdown products as in pure PGA (51).

Adverse tissue reactions to degradation products without severe side effects had been reported in the study by Landes et al. in 2006. 5% of poly(70L-lactide-co-30DL-lactide) copolymer (P(L/DL)LA) patients produced uninfected intraoral fistulas draining lactide debris at postoperative 3 months (76). The postoperative infection rate was seen at 1.82% in resorbable plates and screws compared to 1.53% in titanium. Interestingly, infection in the resorbable group was diagnosed later at the 6 weeks to 6 months post-surgery. In contrast, the titanium group was diagnosed earlier at 2 weeks to 3 months post-surgery (78). On the contrary, the clinical problems (signs of infection) or wound discomfort were not found in our study up to 33 months follow-up period in patients fixed with resorbable plates and screws.

There were some limitations in this study. Insufficient participants have been encountered because the resorbable fixation price was more expensive than titanium. The resorbable plates used in this study were osteotrans-Mx system, a high strength, bioresorbable, and bioactive composite material composed of poly Llactide acid (PLLA) and unsintered hydroxyapatite (u-HA). However, this study did not include other commercial resorbable plate systems to compare. Additional studies are required to determine the long-term changes in the skeletal and pharyngeal airway space.

5.2 Conclusion

The use of resorbable plates and screws may not have a negative impact on the long-term pharyngeal stability after mandibular setback surgery, which was comparable to the gold-standard titanium. However, the resorbable plates and screws showed more skeletal horizontal change than the titanium during short-term stability and revealed more mandibular plane angle changes. These results suggested that although resorbable plates and screws were the clinically successful outcome, these patients may need long-term follow-up to confirm clinical presentation.

5.3 Further study

Further evaluation of the long-term effects of these orthognathic surgical procedures in a larger study population is necessary to perform and extended period of stability observations should be considered for better evidence-based results. The pharyngeal airway assessment should also be performed based on volume rather than anteroposterior measurements for better prediction as the airway is in the shape of cylinder.

จุฬาลงกรณ์มหาวิทยาลัย Chulalongkorn University

REFERENCES



Chulalongkorn University

1. Hullihen SP. Case of Elongation of the under Jaw and Distortion of the Face and Neck, Caused by a Burn, Successfully Treated. Am J Dent Sci. 1849;9(2):157-65.

2. Schwartz HC, Relle RJ. Bicortical-monocortical fixation of the sagittal mandibular osteotomy. J Oral Maxillofac Surg. 1996;54(2):234-5.

3. Edwards RC, Kiely KD. Resorbable fixation of Le Fort I osteotomies. J Craniofac Surg. 1998;9(3):210-4.

4. Eppley BL. Bioabsorbable plate and screw fixation in orthognathic surgery. J Craniofac Surg. 2007;18(4):818-25.

 Haers PE, Suuronen R, Lindqvist C, Sailer H. Biodegradable polylactide plates and screws in orthognathic surgery: Technical note. J Craniomaxillofac Surg. 1998;26(2):87-91.

6. On SW, Cho SW, Byun SH, Yang BE. Bioabsorbable osteofixation materials for maxillofacial bone surgery: A review on polymers and magnesium-based materials. Biomedicines. 2020;8(9):300.

7. Eppley BL. Use of resorbable plates and screws in pediatric facial fractures. J Oral Maxillofac Surg. 2005;63(3):385-91.

 Joss CU, Vassalli IM. Stability after bilateral sagittal split osteotomy setback surgery with rigid internal fixation: A systematic review. J Oral Maxillofac Surg. 2008;66(8):1634-43.

9. Proffit WR, Turvey TA, Phillips C. The hierarchy of stability and predictability in orthognathic surgery with rigid fixation: An update and extension. Head Face Med. 2007;3:21.

10. Wenzel A, Williams S, Ritzau M. Changes in head posture and nasopharyngeal airway following surgical correction of mandibular prognathism. Eur J Orthod. 1989;11(1):37-42.

11. Park SB, Kim YI, Son WS, Hwang DS, Cho BH. Cone-beam computed tomography evaluation of short- and long-term airway change and stability after orthognathic surgery in patients with Class III skeletal deformities: Bimaxillary surgery and mandibular setback surgery. Int J Oral Maxillofac Surg. 2012;41(1):87-93.

12. Park YW, Kang HS, Lee JH. Comparative study on long-term stability in mandibular sagittal split ramus osteotomy: hydroxyapatite/poly-l-lactide mesh versus titanium miniplate. Maxillofac Plast Reconstr Surg. 2019;41(1):8.

13. Oba Y, Yasue A, Kaneko K, Uchida R, Shioyasono A, Moriyama K. Comparison of stability of mandibular segments following the sagittal split ramus osteotomy with poly-l-lactic acid (PLLA) screws and titanium screws fixation. Orthod Waves. 2008;67(1):1-8.

14. Paeng JY, Hong J, Kim CS, Kim MJ. Comparative study of skeletal stability between bicortical resorbable and titanium screw fixation after sagittal split ramus osteotomy for mandibular prognathism. J Craniomaxillofac Surg. 2012;40(8):660-4.

15. Ferretti C, Reyneke JP. Mandibular, sagittal split osteotomies fixed with biodegradable or titanium screws: A prospective, comparative study of postoperative stability. Oral Surg Oral Med Oral Pathol Oral Radiol Endod. 2002;93(5):534-7.

16. Harada K, Enomoto S. Stability after surgical correction of mandibular prognathism using the sagittal split ramus osteotomy and fixation with poly-L-lactic acid (PLLA) screws. J Oral Maxillofac Surg. 1997;55(5):464-8.

17. Posnick JC. Definition and Prevalence of Dentofacial Deformities. In: *Orthognathic Surgery : Principles & Practice*. Vol 1. St. Louis, Missouri: Elsevier/Saunders; 2014. p. 61-8.

18. Bellucci CC, Kapp-Simon KA. Psychological Considerations in Orthognathic Surgery. Clinics in Plastic Surgery. 2007;34(3):e11-e6.

19. Boeck EM, Lunardi N, Pinto Ados S, Pizzol KE, Boeck Neto RJ. Occurrence of skeletal malocclusions in Brazilian patients with dentofacial deformities. Braz Dent J. 2011;22(4):340-5.

20. Olkun HK, Borzabadi-Farahani A, Uçkan S. Orthognathic Surgery Treatment Need in a Turkish Adult Population: A Retrospective Study. Int J Environ Res Public Health. 2019;16(11):1881.

21. Lee CTY, Cheung LK, Khambay B, Ayoub A, Benington P. Dentofacial deformities and orthognathic surgery in Hong Kong and Glasgow. Ann R Aust Coll Dent Surg. 2014;22:113-5.

22. Ruslin M, Forouzanfar T, Astuti IA, Soemantri ES, Tuinzing DB. The

epidemiology, treatment, and complication of dentofacial deformities in an Indonesian population: A 21-year analysis. J Oral Maxillofac Surg Med Pathol. 2015;27(5):601-7.

23. Reid RR. Facial skeletal growth and timing of surgical intervention. Clin Plast Surg. 2007;34(3):357-67.

24. Naini FB. Historical Evolution of Orthognathic Surgery. In: Naini FB, Gill DS, editors. *Orthognathic Surgery: Principles, Planning and Practice*. Chichester, West Sussex, UK: Wiley-Blackwell; 2017. p. 23-82.

25. Steinhäuser EW. Historical development of orthognathic surgery. J Craniomaxillofac Surg. 1996;24(4):195-204.

26. Bell RB. A History of Orthognathic Surgery in North America. J Oral Maxillofac Surg. 2018;76(12):2466-81.

27. Blair VP. Report of a case of double resection for the correction of protrusion of the mandible. Dent Cosmos. 1906;48:817.

28. Obwegeser HL. Orthognathic surgery and a tale of how three procedures came to be: A letter to the next generations of surgeons. Clin Plast Surg. 2007;34(3):331-55.

29. Dal Pont G. Retromolar osteotomy for the correction of prognathism. J Oral Surg Anesth Hosp Dent Serv. 1961;19:42-7.

30. Hunsuck EE. A modified intraoral sagittal splitting technic for correction of mandibular prognathism. J Oral Surg. 1968;26(4):250-3.

31. Epker BN. Modifications in the sagittal osteotomy of the mandible. J Oral Surg. 1977;35(2):157-9.

Monson LA. Bilateral sagittal split osteotomy. Semin Plast Surg.
 2013;27(3):145-8.

33. Sato FR, Asprino L, Fernandes Moreira RW, de Moraes M. Comparison of postoperative stability of three rigid internal fixation techniques after sagittal split ramus osteotomy for mandibular advancement. J Craniomaxillofac Surg. 2014;42(5):e224-9.

34. Chung IH, Yoo CK, Lee EK, Ihm JA, Park CJ, Lim JS, et al. Postoperative stability after sagittal split ramus osteotomies for a mandibular setback with monocortical plate fixation or bicortical screw fixation. J Oral Maxillofac Surg. 2008;66(3):446-52.

35. Hsu SSP, Huang CS, Chen PKT, Ko EWC, Chen YR. The stability of mandibular prognathism corrected by bilateral sagittal split osteotomies: A comparison of bicortical osteosynthesis and mono-cortical osteosynthesis. Int J Oral Maxillofac Surg. 2012;41(2):142-9.

36. Robert GR, John AD. Metals, surfaces, and tissue interactions. In: Ehrenfeld M, Manson PN, Prein J, editors. *Principles of Internal Fixation of the Craniomaxillofacial Skeleton : Trauma and Orthognathic Surgery*. Vol 1. Davos, Switzerland; Stuttgart: AO Foundation; 2012. p. 39-43.

37. O'Connell J, Murphy C, Ikeagwuani O, Adley C, Kearns G. The fate of titanium miniplates and screws used in maxillofacial surgery: A 10 year retrospective study. Int J Oral Maxillofac Surg. 2009;38(7):731-5.

38. Kuhlefelt M, Laine P, Suominen-Taipale L, Ingman T, Lindqvist C, Thorén H. Risk factors contributing to symptomatic miniplate removal: A retrospective study of 153 bilateral sagittal split osteotomy patients. Int J Oral Maxillofac Surg. 2010;39(5):430-5.

39. Gareb B, van Bakelen NB, Buijs GJ, Jansma J, de Visscher J, Hoppenreijs TJM, et al. Comparison of the long-term clinical performance of a biodegradable and a titanium fixation system in maxillofacial surgery: A multicenter randomized controlled trial. PLoS One. 2017;12(5):e0177152.

40. Bhatt V, Chhabra P, Dover MS. Removal of miniplates in maxillofacial surgery: A follow-up study. J Oral Maxillofac Surg. 2005;63(6):756-60.

41. Postlethwaite KR, Philips JG, Booth S, Shaw J, Slater A. The effects of small plate osteosynthesis on postoperative radiotherapy. Br J Oral Maxillofac Surg. 1989;27(5):375-8.

42. Yaremchuk MJ, Posnick JC. Resolving controversies related to plate and screw fixation in the growing craniofacial skeleton. J Craniofac Surg. 1995;6(6):525-38.

43. Yaremchuk MJ, Fiala TG, Barker F, Ragland R. The effects of rigid fixation on craniofacial growth of rhesus monkeys. Plast Reconstr Surg. 1994;93(1):1-10.

44. Kanno T, Sukegawa S, Furuki Y, Nariai Y, Sekine J. Overview of innovative advances in bioresorbable plate systems for oral and maxillofacial surgery. Jpn Dent Sci Rev. 2018;54(3):127-38.

45. Haers PE, Sailer HF. Biodegradable self-reinforced poly-L/DL-lactide plates and screws in bimaxillary orthognathic surgery: Short term skeletal stability and material related failures. J Craniomaxillofac Surg. 1998;26(6):363-72.

46. Park YW. Bioabsorbable osteofixation for orthognathic surgery. Maxillofac Plast Reconstr Surg. 2015;37(1):6.

47. Singh G, Mohammad S, Chak RK, Lepcha N, Singh N, Malkunje LR. Bioresorbable plates as effective implant in paediatric mandibular fracture. J Maxillofac Oral Surg. 2012;11(4):400-6.

48. Buijs GJ, Stegenga B, Bos RR. Efficacy and safety of biodegradable osteofixation devices in oral and maxillofacial surgery: A systematic review. J Dent Res. 2006;85(11):980-9.

49. Choi S, Lee J. Absorbable Plate-Related Infection after Facial Bone Fracture Reduction. Archives of Craniofacial Surgery. 2016;17:1.

50. On S-W, Cho S-W, Byun S-H, Yang B-E. Bioabsorbable osteofixation materials for maxillofacial bone surgery: A review on polymers and magnesium-based materials. Biomedicines. 2020;8(9):300.

51. Maurus PB, Kaeding CC. Bioabsorbable implant material review. Operative Techniques in Sports Medicine. 2004;12(3):158-60.

52. Bailey L, Cevidanes LH, Proffit WR. Stability and predictability of orthognathic surgery. Am J Orthod Dentofacial Orthop. 2004;126(3):273-7.

53. Espeland L, Stenvik A. Long-Term Outcome of Orthognathic Surgery. In: Naretto S, editor. *Principles in Contemporary Orthodontics*: InTech; 2011. p. 381-96.

54. Tornes K, Wisth PJ. Stability after vertical subconydylar ramus osteotomy for correction of mandibular prognathism. Int J Oral Maxillofac Surg. 1988;17(4):242-8.

55. Kobayashi T, Watanabe I, Ueda K, Nakajima T. Stability of the mandible after sagittal ramus osteotomy for correction of prognathism. J Oral Maxillofac Surg. 1986;44(9):698-702. 56. de Villa GH, Huang CS, Chen PKT, Chen YR. Bilateral sagittal split osteotomy for correction of mandibular prognathism: Long-term results. J Oral Maxillofac Surg. 2005;63(11):1584-92.

57. Hoffmannová J, Foltán R, Vlk M, Klíma K, Pavlíková G, Bulik O. Factors affecting the stability of bilateral sagittal split osteotomy of a mandible. Prague Med Rep. 2008;109(4):286-97.

58. Sears CR, Miller AJ, Chang MK, Huang JC, Lee JS. Comparison of pharyngeal airway changes on plain radiography and cone-beam computed tomography after orthognathic surgery. J Oral Maxillofac Surg. 2011;69(11):385-94.

59. Halvorsen ET, Beddari IY, Schilbred Eriksen E, Boe OE, Wisth PJ, Loes S, et al. Relapse and stability after mandibular setback surgery one year postoperatively: A retrospective study. J Oral Maxillofac Surg. 2014;72(6):1181.e1-11.

60. Cooke MS, Wei SH. Cephalometric errors: A comparison between repeat measurements and retaken radiographs. Aust Dent J. 1991;36(1):38-43.

61. AlZayer MA, Leung YY. Skeletal and airway stability after mandibular setback in patients with mandibular prognathism: A systematic review. Saudi Dent J. 2021;33(4):169-76.

62. Eggensperger N, Smolka W, Iizuka T. Long-term changes of hyoid bone position and pharyngeal airway size following mandibular setback by sagittal split ramus osteotomy. J Craniomaxillofac Surg. 2005;33(2):111-7.

63. Becker OE, Avelar RL, Göelzer JG, Dolzan Ado N, Haas OL, Jr., De Oliveira RB. Pharyngeal airway changes in Class III patients treated with double jaw orthognathic surgery-maxillary advancement and mandibular setback. J Oral Maxillofac Surg. 2012;70(11):e639-47.

64. Choi SK, Yoon JE, Cho JW, Kim JW, Kim SJ, Kim MR. Changes of the airway space and the position of hyoid bone after mandibular set back surgery using bilateral sagittal split ramus osteotomy technique. Maxillofac Plast Reconstr Surg. 2014;36(5):185-91.

65. Cheng JH, Chen CM, Chen PH, Chou ST, Pan CY, Tseng YC. Comparison of pharyngeal airway between mandibular setback surgery patients (skeletal class III) and nonsurgery patients (skeletal classes I and II). BioMed Res Int. 2019(6):1-6.

66. Landes CA, Ballon A, Tran A, Ghanaati S, Sader R. Segmental stability in orthognathic surgery: hydroxyapatite/Poly-l-lactide osteoconductive composite versus titanium miniplate osteosyntheses. J Craniomaxillofac Surg. 2014;42(6):930-42.

67. Park Y-W, Kang H-S, Lee J-H. Comparative study on long-term stability in mandibular sagittal split ramus osteotomy: hydroxyapatite/poly-l-lactide mesh versus titanium miniplate. Maxillofacial Plastic and Reconstructive Surgery. 2019;41:8.

68. Rao SH, Selvaraj L, Lankupalli AS. Skeletal stability after bilateral sagittal split advancement and setback osteotomy of the mandible with miniplate fixation. Craniomaxillofac Trauma Reconstr. 2014;7(1);9-16.

69. Dolanmaz D, Uckan S, Isik K, Saglam H. Comparison of stability of absorbable and titanium plate and screw fixation for sagittal split ramus osteotomy. Br J Oral Maxillofac Surg. 2004;42(2):127-32.

70. Enacar A, Aksoy AU, Sençift Y, Haydar B, Aras K. Changes in hypopharyngeal airway space and in tongue and hyoid bone positions following the surgical correction of mandibular prognathism. Int J Adult Orthodon Orthognath Surg. 1994;9(4):285-90.

71. On SW, Han MW, Hwang DY, Song SI. Retrospective study on change in pharyngeal airway space and hyoid bone position after mandibular setback surgery. J Korean Assoc Oral Maxillofac Surg. 2015;41(5):224-31.

72. Kawakami M, Yamamoto K, Fujimoto M, Ohgi K, Inoue M, Kirita T. Changes in tongue and hyoid positions, and posterior airway space following mandibular setback surgery. J Craniomaxillofac Surg. 2005;33(2):107-10.

73. Kim H, Lee KC. Sequential changes in pharyngeal airway dimensions after mandibular setback surgery and its correlation with postsurgical stability in patients with mandibular prognathism. J Oral Maxillofac Surg. 2021;79(12):2540-7.

74. Shand JM, Heggie AA. Use of a resorbable fixation system in orthognathic surgery. Br J Oral Maxillofac Surg. 2000;38(4):335-7.

75. Edwards RC, Kiely KD, Eppley BL. The fate of resorbable poly-Llactic/polyglycolic acid (LactoSorb) bone fixation devices in orthognathic surgery. J Oral Maxillofac Surg. 2001;59(1):19-25. 76. Landes CA, Ballon A, Roth C. Maxillary and mandibular osteosyntheses with PLGA and P(L/DL)LA implants: A 5-year inpatient biocompatibility and degradation experience. Plast Reconstr Surg. 2006;117(7):2347-60.

77. Pietrzak WS. Heat adaptation of bioabsorbable craniofacial plates: A critical review of science and technology. J Craniofac Surg. 2009;20(6):2180-4.

78. Cheung LK, Chow LK, Chiu WK. A randomized controlled trial of resorbable versus titanium fixation for orthognathic surgery. Oral Surg Oral Med Oral Pathol Oral Radiol Endod. 2004;98(4):386-97.



STATISTIC OUTPUT

Table 1. Comparison in age and amount of setback between titanium and

resorbable group

Group Statistics								
	Group	Ν	Mean	Std. Deviation	Std. Error Mean			
Age	Ti	14	26.79	4.173	1.115			
	Resorbable	14	25.29	4.084	1.092			
Setback(mm)	Ti	14	6.61	3.967	1.060			
	Resorbable	14	5.36	3.261	0.871			

Group Statistics

Test Statistics^a

	Age	Setback(mm)
Mann-Whitney U	78.500	78.000
Wilcoxon W	183.500	183.000
Z	899	921
Asymp. Sig. (2-tailed)	.369	.357
Exact Sig. [2*(1-tailed Sig.)]	.376 ^b	.376 ^b

a. Grouping Variable: Group

b. Not corrected for ties.

Table 2. Comparison in gender distribution between titanium and resorbable group

		Ger	Total	
		Male	Female	
T Group F	Ti	4	10	14
	Resorbable	3	11	14
Total		7	21	28

Group * Gender Crosstabulation

all Mar.

Chi-Square Tests

	Value	df	Asymp. Sig.	Exact Sig. (2-	Exact Sig. (1-
			(2-sided)	sided)	sided)
Pearson Chi-Square	.190ª	1	.663		
Continuity Correction ^b	.000	1	1.000		
Likelihood Ratio	.191	1	.662		
Fisher's Exact Test				1.000	.500
Linear-by-Linear	.184	1	.668		
Association					
N of Valid Cases	28				

a. 2 cells (50.0%) have expected count less than 5. The minimum expected count is 3.00.

b. Computed only for a 2x2 table

Count

จุฬาลงกรณ์มหาวิทยาลัย Chulalongkorn University

 Table 3. Comparison in Initial measurement of all parameters between titanium and

 resorbable group

Group Statistics						
Group		Ν	Mean	Std. Deviation		
	BxT0	14	73.0000	7.24569		
Ti	ByT0	14	91.5714	5.85352		
11	SNBT0	14	86.9286	3.47993		
	MPAT0	14	33.0714	5.17337		
	NOPT0	14	24.1429	3.82516		
	UOPT0	14	11.4643	2.55301		
	TOPT0	14	12.9643	3.67666		
	EOPT0	14	7.7143	2.67980		
	BxT0	14	68.8214	8.79599		
	ByT0	14	92.6071	6.33421		
	SNBT0	14	84.5000	3.98555		
Resorbable	MPAT0	14	36.6357	5.96498		
hesenodote	NOPT0	14	23.7857	3.49017		
	UOPT0	14	9.8214	1.78247		
	TOPT0	14	11.1429	3.98279		
	EOPT0	14	7.4286	2.54087		
	0					

จุฬาลงกร Test Statistics ยาลัย

	Bx T0	By T0	SNB TO	MPA T0	NOP T0	UOP TO	TOP TO	EOP TO
Mann-Whitney U	73.500	85.000	65.000	61.500	93.000	57.000	65.000	98.000
Wilcoxon W	178.500	190.000	170.000	166.500	198.000	162.000	170.000	203.000
Z	-1.128	599	-1.525	-1.680	231	-1.895	-1.527	.000
Asymp. Sig. (2-	.260	.549	.127	.093	.817	.058	.127	1.000
tailed)								
Exact Sig. [2*(1-	.265 ^b	.571 ^b	.137 ^b	.094 ^b	.839 ^b	.062 ^b	.137 ^b	1.000 ^b
tailed Sig.)]								

a. Grouping Variable: Ti or Re

b. Not corrected for ties

Table 4. Comparison in BX in each group (Titanium, Resorbable)

Descriptive	Statistics
Descriptive	Statistics

Group		Ν	Mean	Std. Deviation	Minimum	Maximum
	BxT0	14	73.0000	7.24569	61.50	85.00
T:	BxT1	14	66.3929	6.77433	55.50	78.00
Ti	BxT2	14	67.1786	6.32336	57.50	79.00
	BxT3	14	67.6571	7.61069	58.50	82.00
	BxT0	14	68.8214	8.79599	50.50	82.00
Resorbable	BxT1	14	63.4643	8.40207	44.00	74.00
Resordable	BxT2	14	64.6429	8.57418	46.00	75.50
	BxT3	14	64.5357	8.83059	44.00	75.00

		Records IV	CONTRACTOR .	
Group		BxT1 - BxT0	BxT2 - BxT1	BxT3 - BxT1
Ті	Z	-3.299 ^b	-1.792 ^c	-2.111 ^c
11	Asymp. Sig. (2-tailed)	.001	.073	.035
Resorbable	Z	-3.237 ^b	-2.509 ^c	-1.636 ^c
	Asymp. Sig. (2-tailed)	.001	.012	.102

a. Wilcoxon Signed Ranks Test

b. Based on positive ranks.

c. Based on negative ranks.



Table 5. Comparison of BY in each group (Titanium, Resorbable)

Group		Ν	Mean	Std. Deviation	Minimum	Maximum
	ByT0	14	91.5714	5.85352	80.00	102.00
T :	ByT1	14	90.1071	6.66269	78.00	102.00
Tì	ByT2	14	89.3143	7.25777	79.40	103.00
	ByT3	14	89.1286	5.62076	79.00	99.00
	ByT0	14	92.6071	6.33421	81.50	104.00
Resorbable	ByT1	14	92.4857	6.30346	83.00	102.00
	ByT2	14	92.1929	7.06328	79.20	104.00
	ByT3	14	91.1286	8.59879	73.00	104.50

		Recording M	CONTRACTOR OF THE OWNER	
Group		ByT1 - ByT0	ByT2 - ByT1	ByT3 - ByT1
Ti	Z	-2.504 ^b	-1.122 ^b	-1.736 ^b
11	Asymp. Sig. (2-tailed)	.012	.262	.083
Resorbable	Z	134 ^b	.393 ^c	666 ^b
	Asymp. Sig. (2-tailed)	.893	.694	.505

a. Wilcoxon Signed Ranks Test

b. Based on positive ranks.

c. The sum of negative ranks equals the sum of positive ranks.

d. Based on negative ranks.



Table 6. Comparison in SNB in each group (Titanium, Resorbable)

Group		Ν	Mean	Std. Deviation	Minimum	Maximum	
	SNBT0	14	86.9286	3.47993	82.00	93.00	
т:	SNBT1	14	82.9286	2.90793	78.00	88.00	
Ti	SNBT2	14	83.5714	2.98623	79.00	89.00	
	SNBT3	14	83.7514	3.20799	78.00	89.50	
	SNBT0	14	84.5000	3.98555	77.00	93.00	
Resorbable	SNBT1	14	81.6286	3.67432	74.00	86.00	
	SNBT2	14	82.2500	3.51234	75.00	87.50	
	SNBT3	14	82.2500	3.69381	74.50	89.00	
			Sm)		

Descriptive Statistics

				>
Group		SNBT1 - SNBT0	SNBT2 - SNBT1	SNBT3 - SNBT1
т;	Z	-3.298 ^b	-2.126 ^c	-2.549 ^c
11	Asymp. Sig. (2-tailed)	.001	.034	.011
Resorbable	Z	-2.867 ^b	-1.544 ^c	-1.305 ^c
Nesorbable	Asymp. Sig. (2-tailed)	.004	.123	.192

a. Wilcoxon Signed Ranks Test

b. Based on positive ranks.

c. Based on negative ranks.



Chulalongkorn University

 Table 7. Comparison in MPA in each group (Titanium, Resorbable)

Descriptive St	tatistics
----------------	-----------

Group		Ν	Mean	Std. Deviation	Minimum	Maximum
	MPAT0	14	33.0714	5.17337	25.00	41.00
Ті	MPAT1	14	32.9286	5.47672	24.00	42.50
	MPAT2	14	33.7857	5.19509	27.50	43.50
	MPAT3	14	33.1786	5.63399	24.50	43.90
	MPAT0	14	36.6357	5.96498	24.90	46.00
Resorbable	MPAT1	14	37.1071	5.85458	27.00	46.50
	MPAT2	14	39.2000	6.29273	26.80	50.00
	MPAT3	14	39.3929	6.44258	27.50	50.00

Group		MPAT1 - MPAT0	MPAT2 - MPAT1	MPAT3 - MPAT1
T :	Z	212 ^b	-2.068 ^c	828 ^c
11	Asymp. Sig. (2-tailed)	.832	.039	.407
Resorbable	Z	-1.160 ^c	-2.763 ^c	-2.735 ^c
	Asymp. Sig. (2-tailed)	.246	.006	.006

a. Wilcoxon Signed Ranks Test

b. Based on positive ranks.

c. Based on negative ranks.

d. The sum of negative ranks equals the sum of positive ranks.

จุฬาลงกรณ์มหาวิทยาลัย Chulalongkorn University Table 8. Comparison in NOP in each group (Titanium, Resorbable)

Group		Ν	Mean	Std. Deviation	Minimum	Maximum
	NOPT0	14	24.1429	3.82516	19.00	31.00
-	NOPT1	14	24.1786	3.85610	18.00	30.00
Ti	NOPT2	14	24.4643	3.99261	17.00	30.00
	NOPT3	14	24.6429	3.58109	19.00	30.00
	NOPT0	14	23.7857	3.49017	18.00	29.00
Decembral	NOPT1	14	23.8929	3.07708	18.00	28.00
Resorbable	NOPT2	14	23.2857	2.83328	18.00	29.00
	NOPT3	14	24.7500	2.65844	19.50	28.00

Group		NOPT1 - NOPT0	NOPT2 - NOPT1	NOPT3 - NOPT1
ті	Z	360 ^b	718 ^c	579 ^c
11	Asymp. Sig. (2-tailed)	.719	.473	.562
Pasarbabla	Z	352 ^c	-1.167 ^b	-1.230 ^c
Resorbable	Asymp. Sig. (2-tailed)	.725	.243	.219

a. Wilcoxon Signed Ranks Test

b. Based on positive ranks.

c. Based on negative ranks.



Table 9. Comparison in UOP in each group (Titanium, Resorbable)

Group		Ν	Mean	Std. Deviation	Minimum	Maximum
Ti	UOPT0	14	11.4643	2.55301	7.00	15.00
	UOPT1	14	10.5000	3.93700	5.50	18.50
	UOPT2	14	10.2143	2.12779	7.50	16.00
	UOPT3	14	10.2143	2.49395	7.00	15.00
Resorbable	UOPT0	14	9.8214	1.78247	5.50	12.00
	UOPT1	14	9.9643	2.54547	6.00	15.00
	UOPT2	14	8.8000	1.93112	6.00	12.00
	UOPT3	14	8.9286	2.24343	6.00	14.00

		COLUMN 1		
Group		UOPT1 - UOPT0	UOPT2 - UOPT1	UOPT3 - UOPT1
ті	Z	-1.504 ^b	245 ^c	175 ^c
11	Asymp. Sig. (2-tailed)	.132	.806	.861
Resorbable	Z	035 ^c	-1.796 ^b	-1.661 ^b
	Asymp. Sig. (2-tailed)	.972	.073	.097

a. Wilcoxon Signed Ranks Test

b. Based on positive ranks.

c. Based on negative ranks.



Table 10. Comparison in TOP in each group (Titanium, Resorbable)

Descriptive S	tatistics
---------------	-----------

Group		Ν	Mean	Std. Deviation	Minimum	Maximum
	TOPT0	14	12.9643	3.67666	8.50	23.00
т:	TOPT1	14	11.6071	3.95250	7.00	19.00
Ti	TOPT2	14	11.6429	2.42922	9.00	16.00
	TOPT3	14	11.7500	3.58281	6.50	20.00
Resorbable	TOPT0	14	11.1429	3.98279	3.50	21.00
	TOPT1	14	10.0357	3.12843	5.50	17.00
	TOPT2	14	9.6429	3.03460	5.00	17.00
	TOPT3	14	10.0357	2.91854	6.00	17.00

		1000		
Group		TOPT1 - TOPT0	TOPT2 - TOPT1	TOPT3 - TOPT1
т:	Z	-1.416 ^b	412 ^c	-1.139 ^c
11	Asymp. Sig. (2-tailed)	.157	.680	.255
Resorbable	Z	-1.369 ^b	669 ^b	141 ^c
	Asymp. Sig. (2-tailed)	.171	.504	.888

a. Wilcoxon Signed Ranks Test

b. Based on positive ranks.

c. Based on negative ranks.



Table 11. Comparison in EOP in each group (Titanium, Resorbable)

Descriptive Stat	tistics
------------------	---------

Group		Ν	Mean	Std. Deviation	Minimum	Maximum
Ti	EOPT0	14	7.7143	2.67980	4.50	13.00
	EOPT1	14	7.7857	4.25493	3.00	19.00
	EOPT2	14	6.8929	1.88291	3.50	11.00
	EOPT3	14	6.9286	2.05555	4.00	12.00
Resorbable	EOPT0	14	7.4286	2.54087	3.00	13.00
	EOPT1	14	7.4643	2.34081	3.00	11.00
	EOPT2	14	6.2500	2.04516	3.00	11.00
	EOPT3	14	7.1429	2.381235	3.50	11.00

		1011		
Group		EOPT1 - EOPT0	EOPT2 - EOPT1	EOPT3 - EOPT1
T i	Z	280 ^b	465 ^c	268 ^c
	Asymp. Sig. (2-tailed)	.779	.642	.789
Resorbable	Z	000 ^c	-2.329 ^b	315 ^b
Resolution	Asymp. Sig. (2-tailed)	1.000	.020	.753

a. Wilcoxon Signed Ranks Test

b. Based on positive ranks.

c. Based on negative ranks.



Chulalongkorn University

VITA

Miss Phu Hnin Thet

NAME

DATE OF BIRTH	05 November 1992
PLACE OF BIRTH	Yangon, Myanmar
INSTITUTIONS ATTENDED	University of Dental Medicine (Yangon), Myanmar
HOME ADDRESS	Myanmar - 605, Tosta Tower, Zawana, Lay Daunt Kan Road, Thingangyun Township, Yangon, Myanmar, 11071. Thailand - 513, Ratchathewi apartment, Soi 18 petchburi, Thanon petchburi, Ratchathewi, Bangkok, 10400.